

STDs



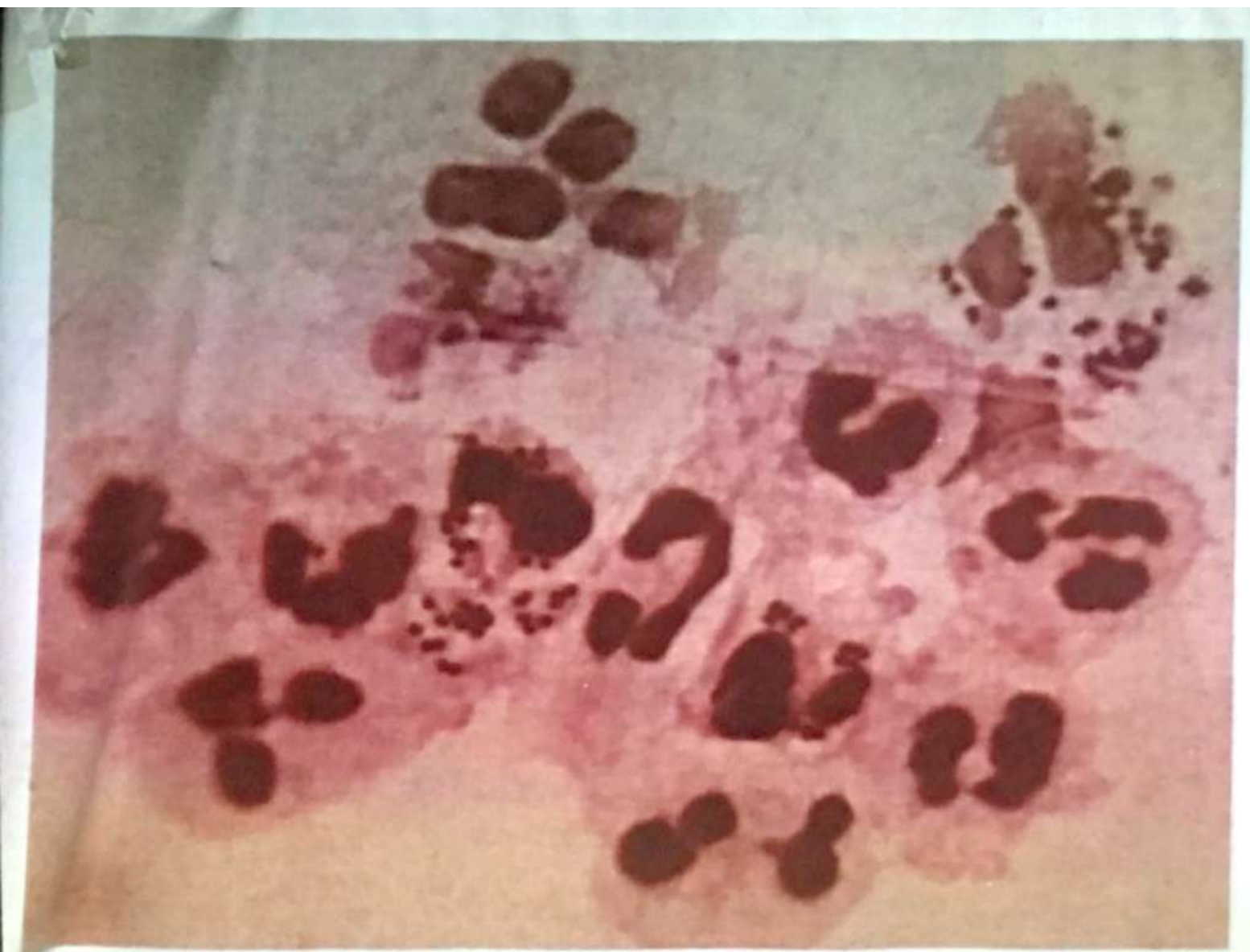

Gonoccal urethritis : Gram stained smear

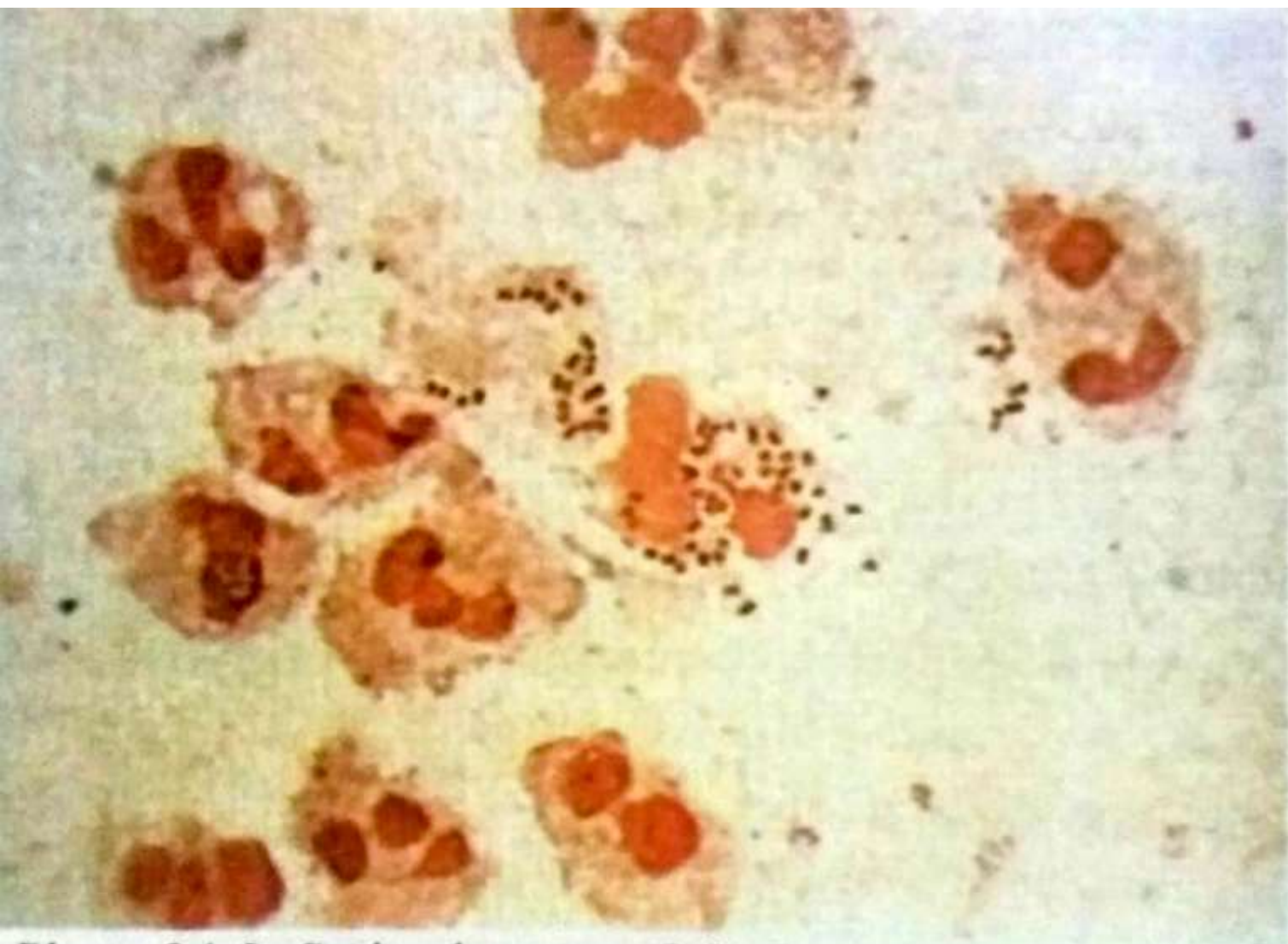

Photo 34-2: Stained smear of discharge showing Gram-negative intracellular (in PMNLs) diplococci. *This test is more accurate for men than women, (only 1 in*



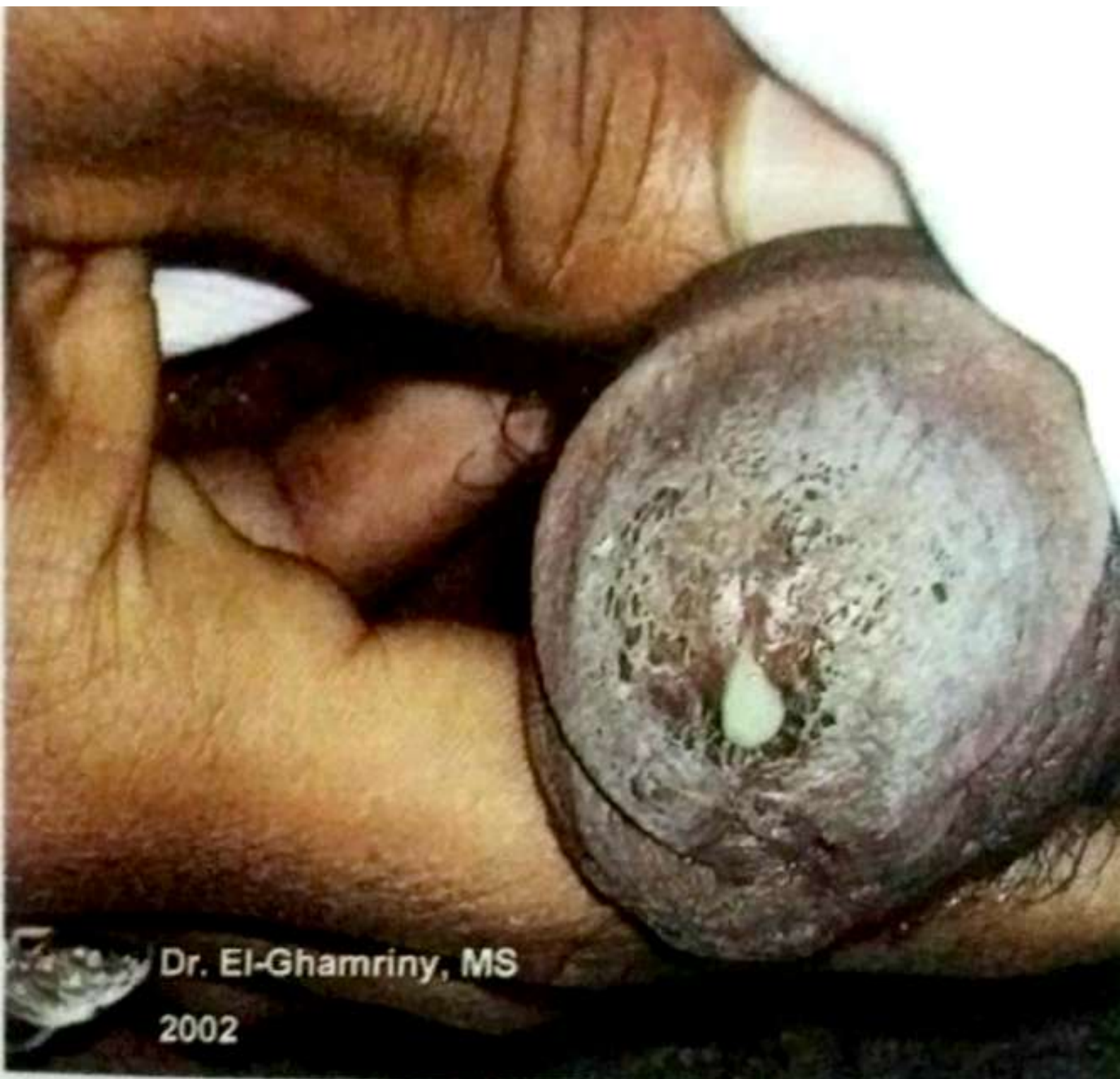

Dr. El-Ghamriny, MS

2002

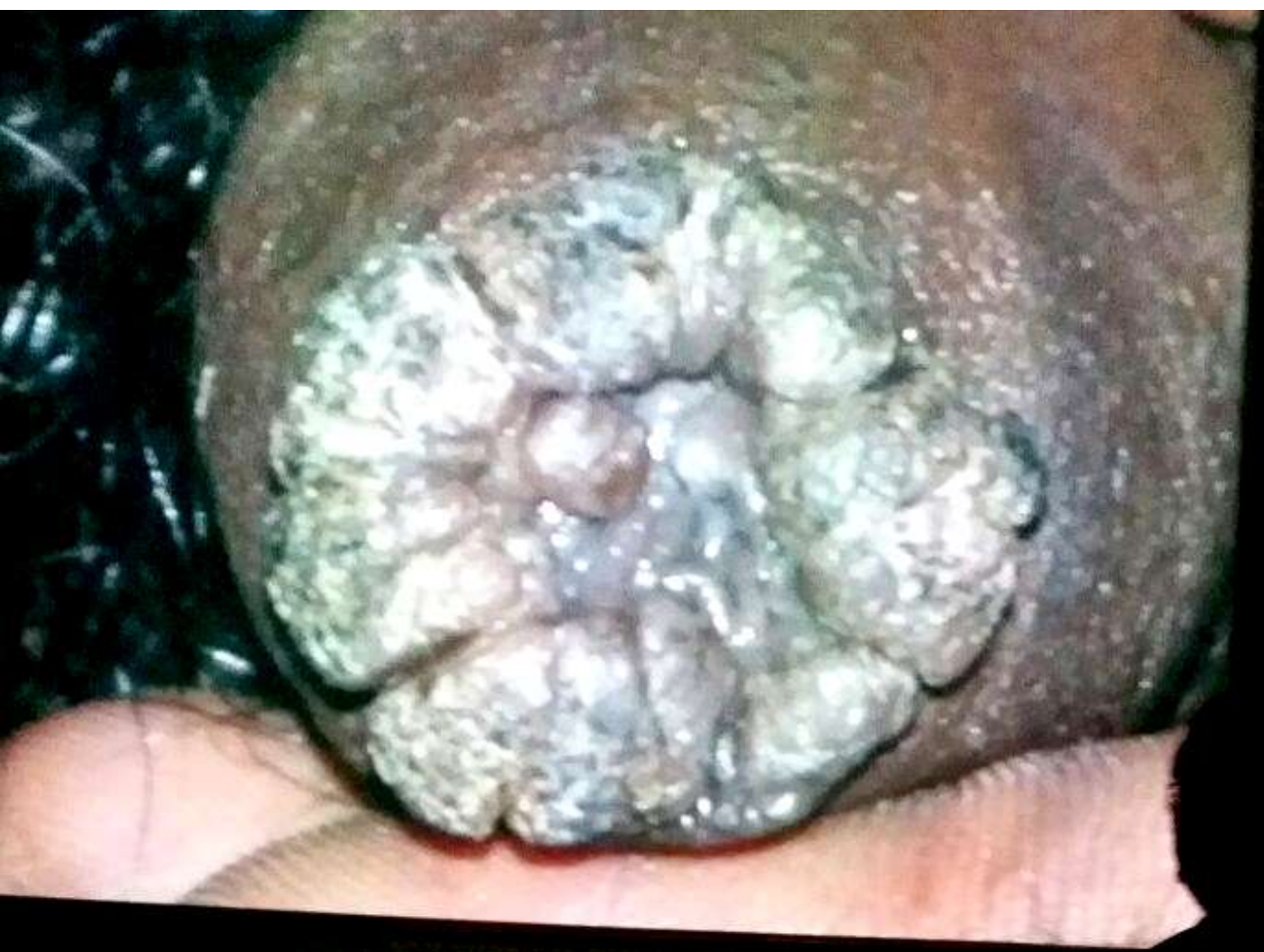

Scanned by CamScanner



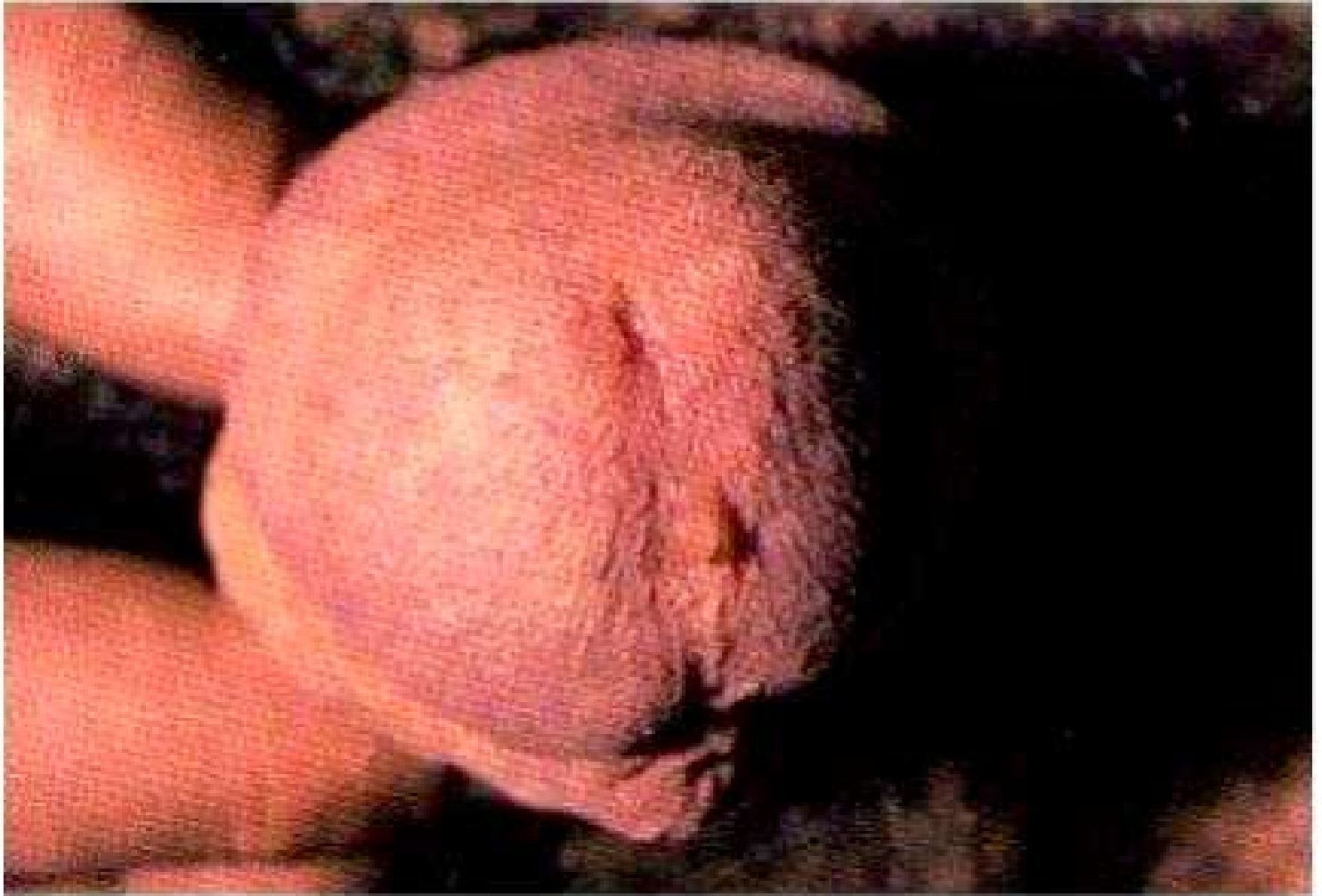

Nongonococcal urethritis due to chlamydia trachomatis

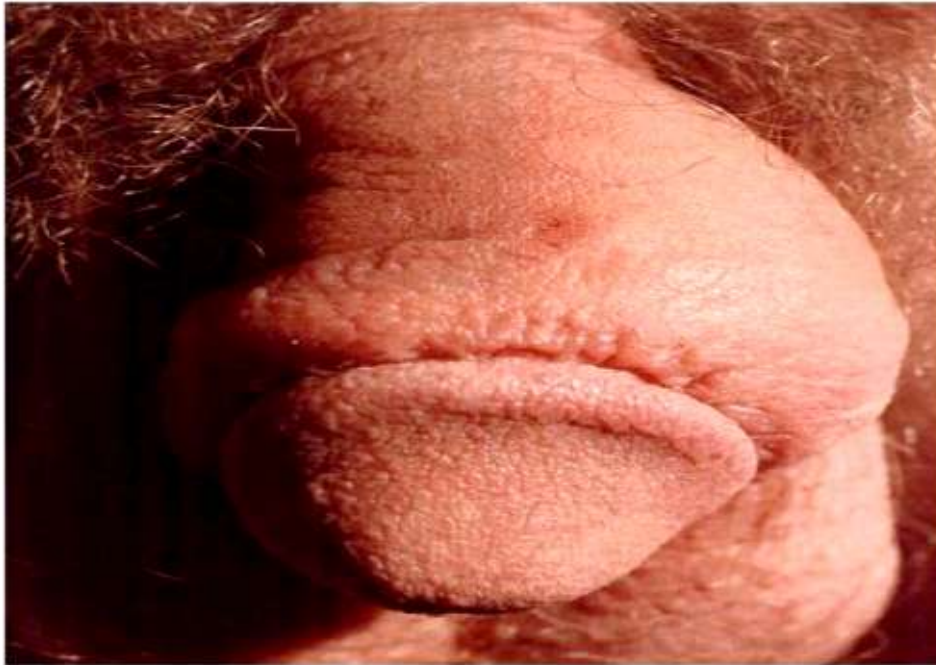

Penile venereal edema in NGU



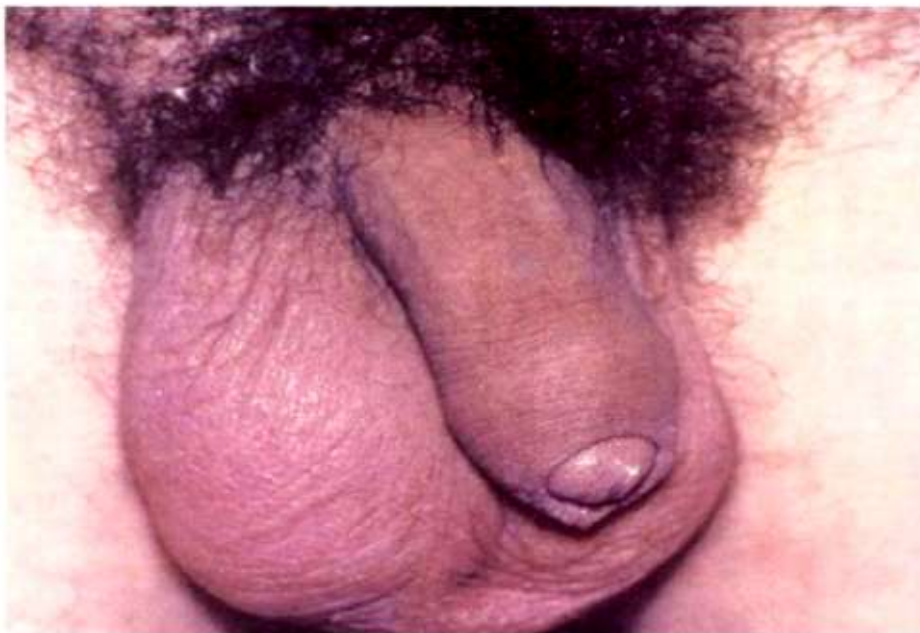

Acute epididymitis of RT testicle



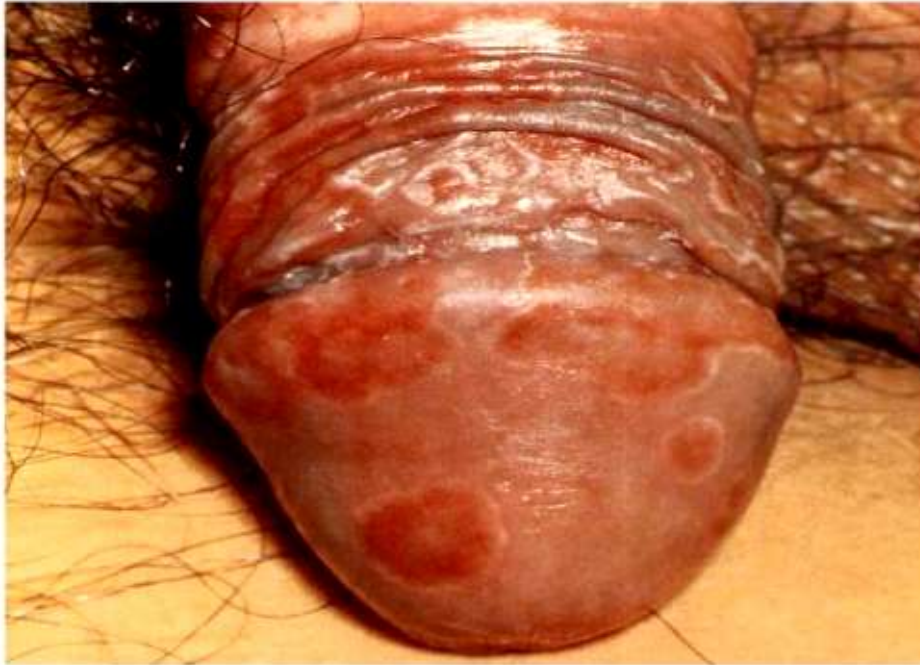

Reiter's syndrome



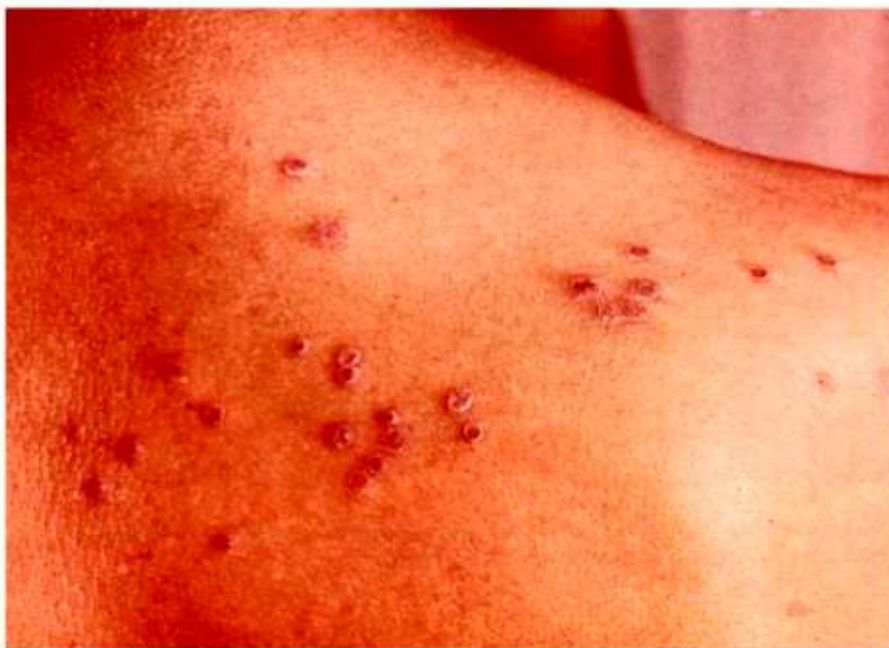

Reiter's syndrome :Keratoderma blenorrhagica

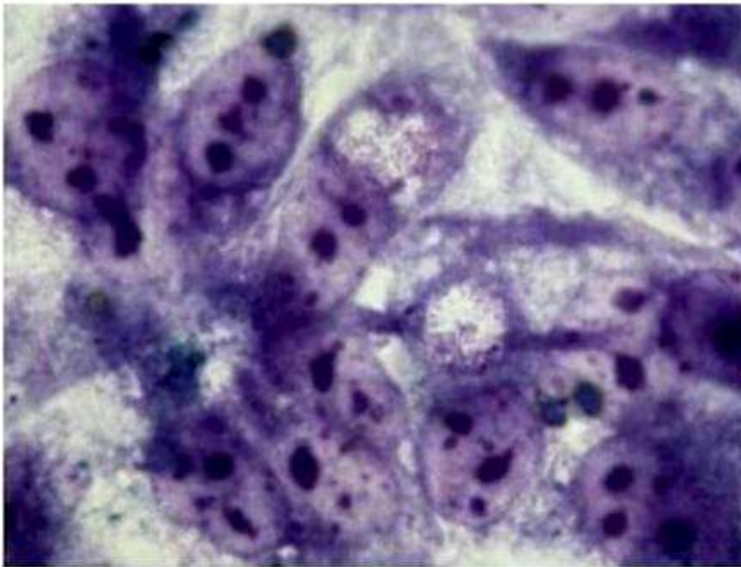

Chlamydia Trachomatis

To be seen each cell are two inclusions with elementary bodies. (Giemsa stain)



Trichomonas vaginalis



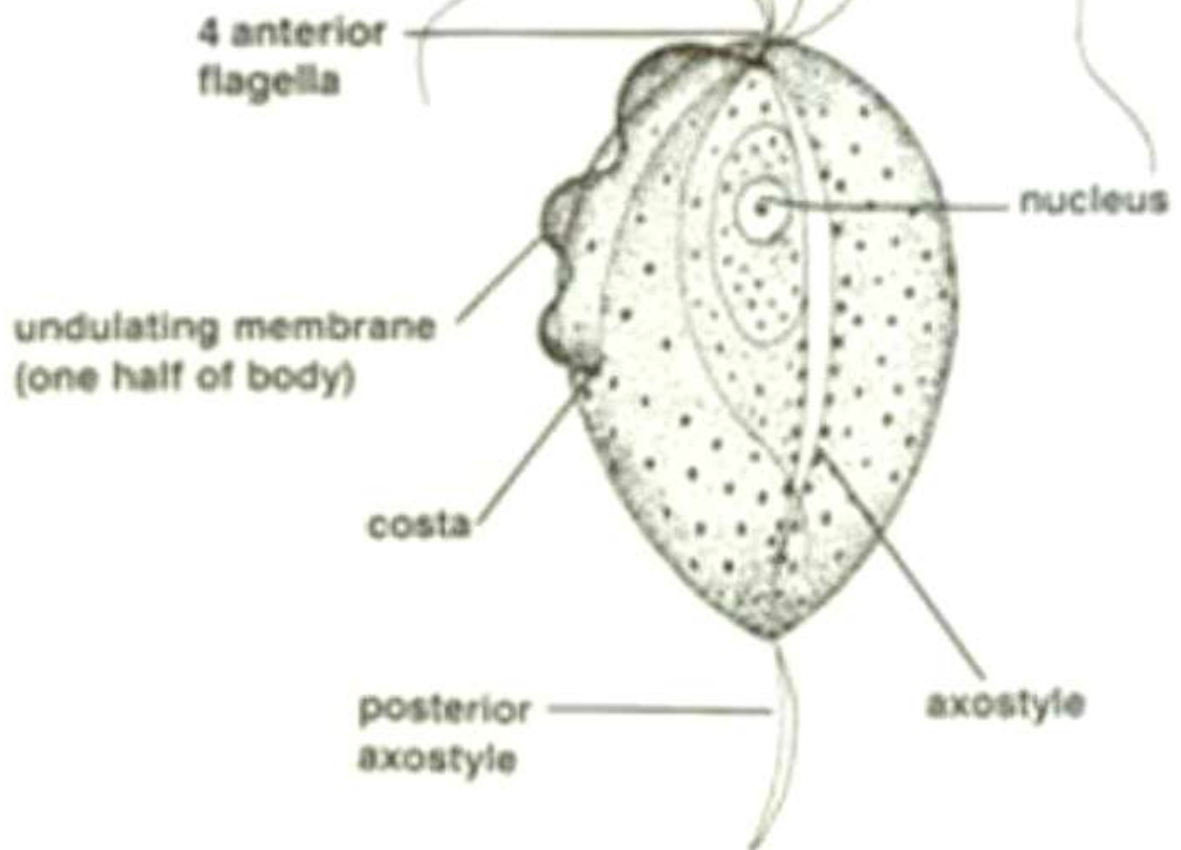

Trophozoite (no cyst stage for
15 μ m)

bioweb.uwlax.edu

Images may be subject to copyright.



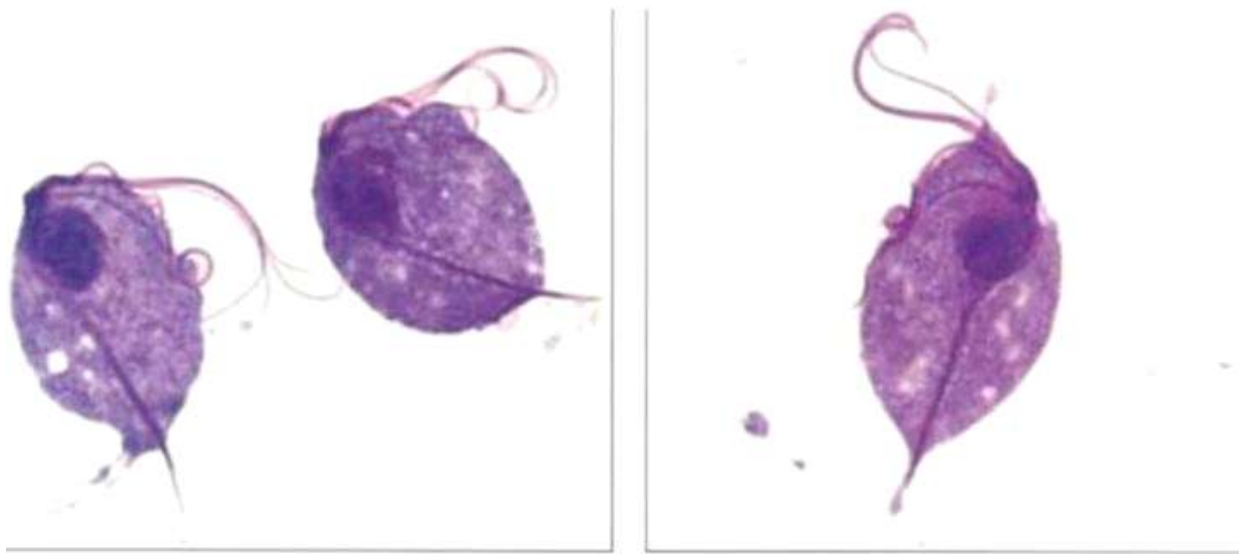

www.studyblue.com

Images may be subject to copyright.

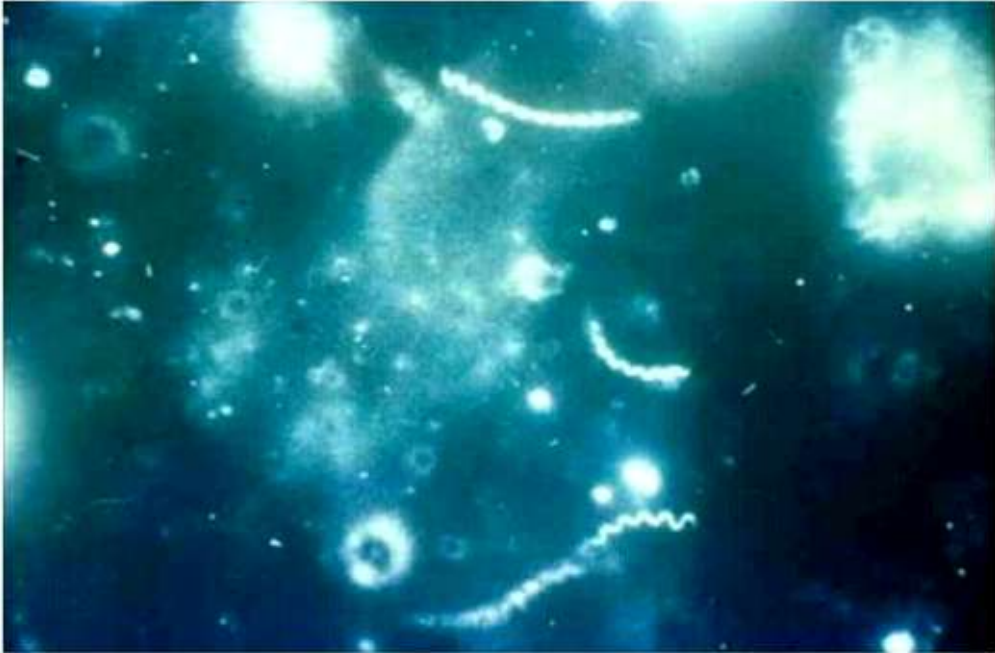

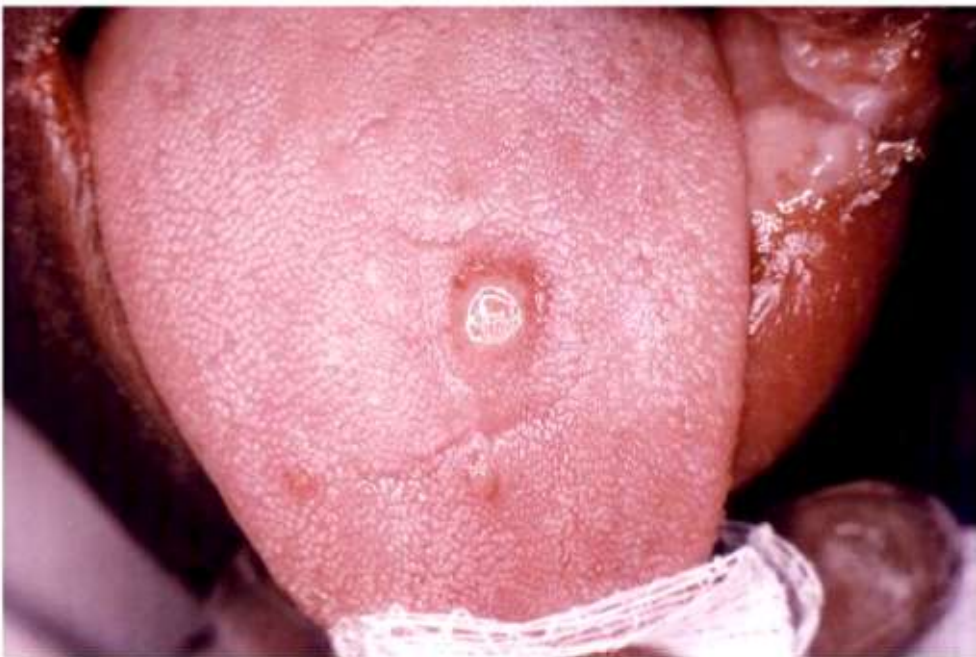

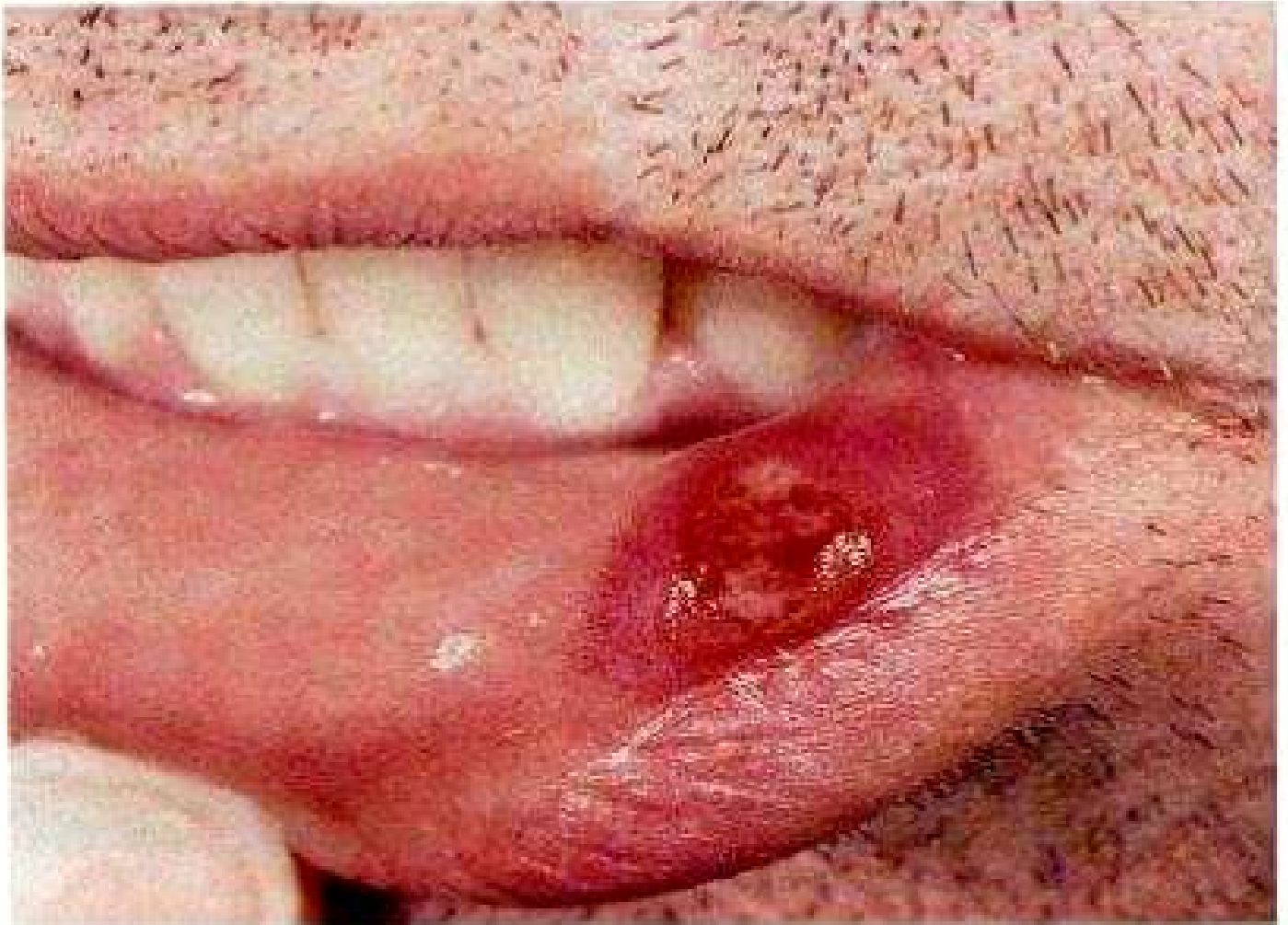

Chancre of lower Lip







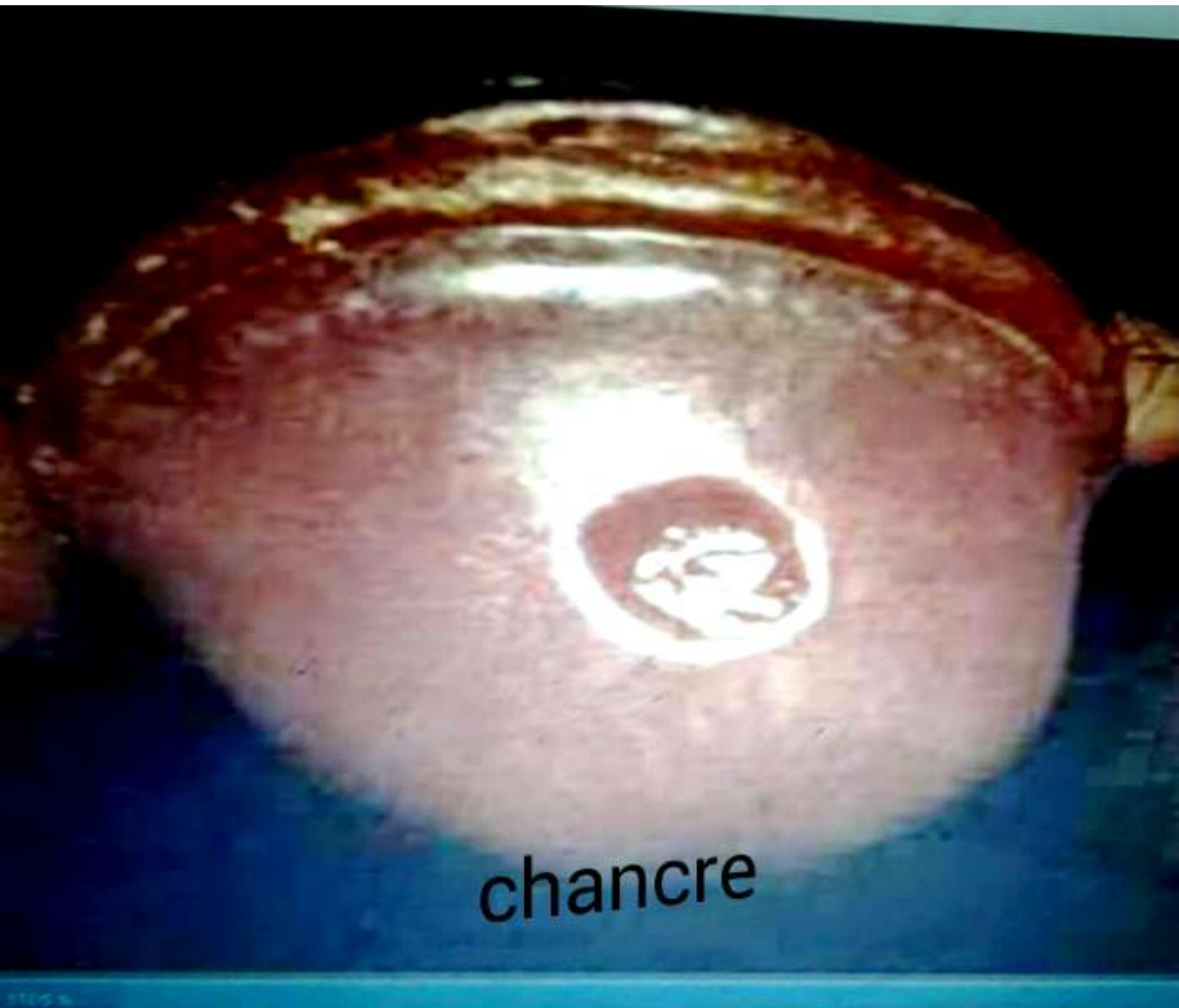

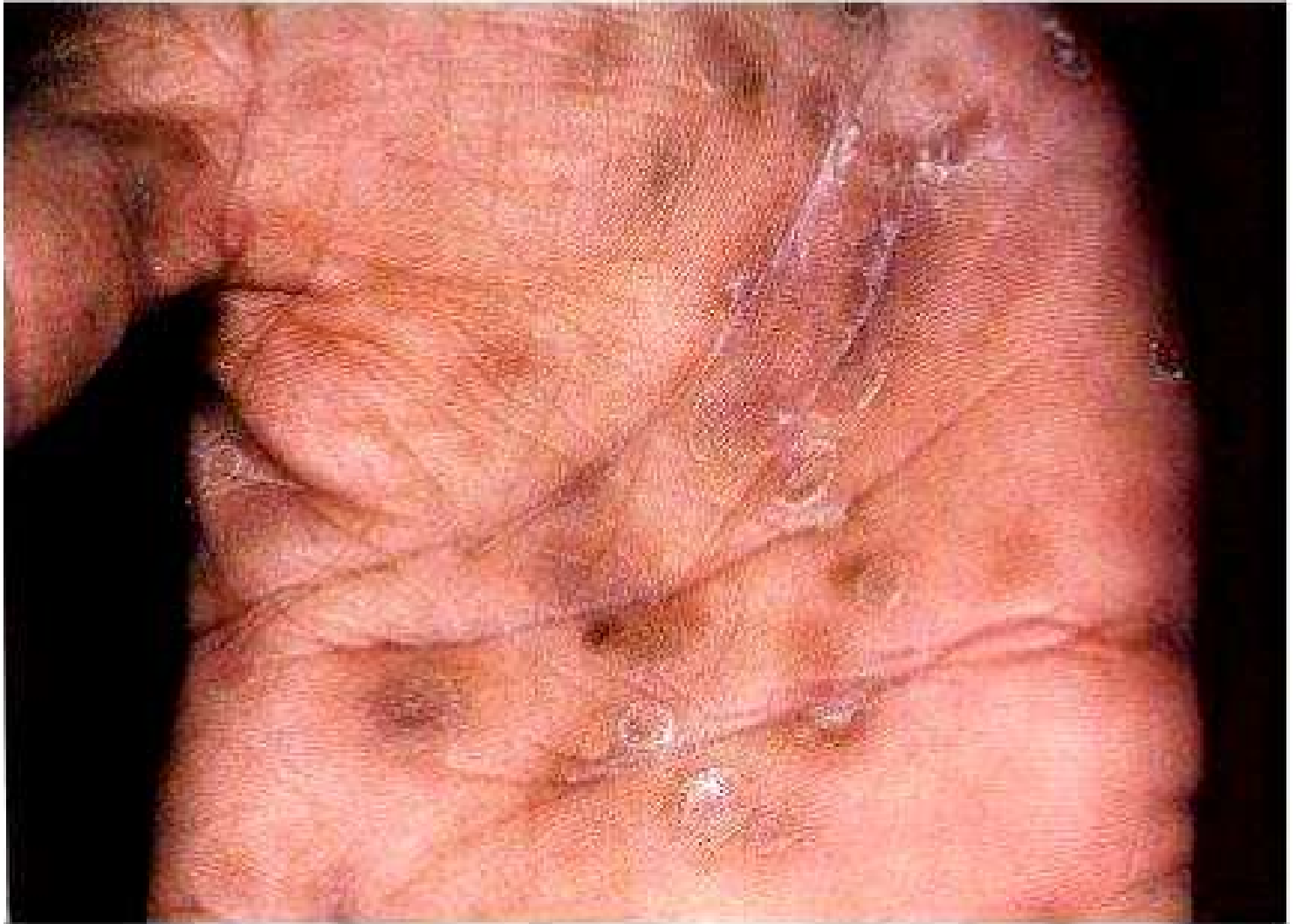

Palmar rash of secondary sphyilis







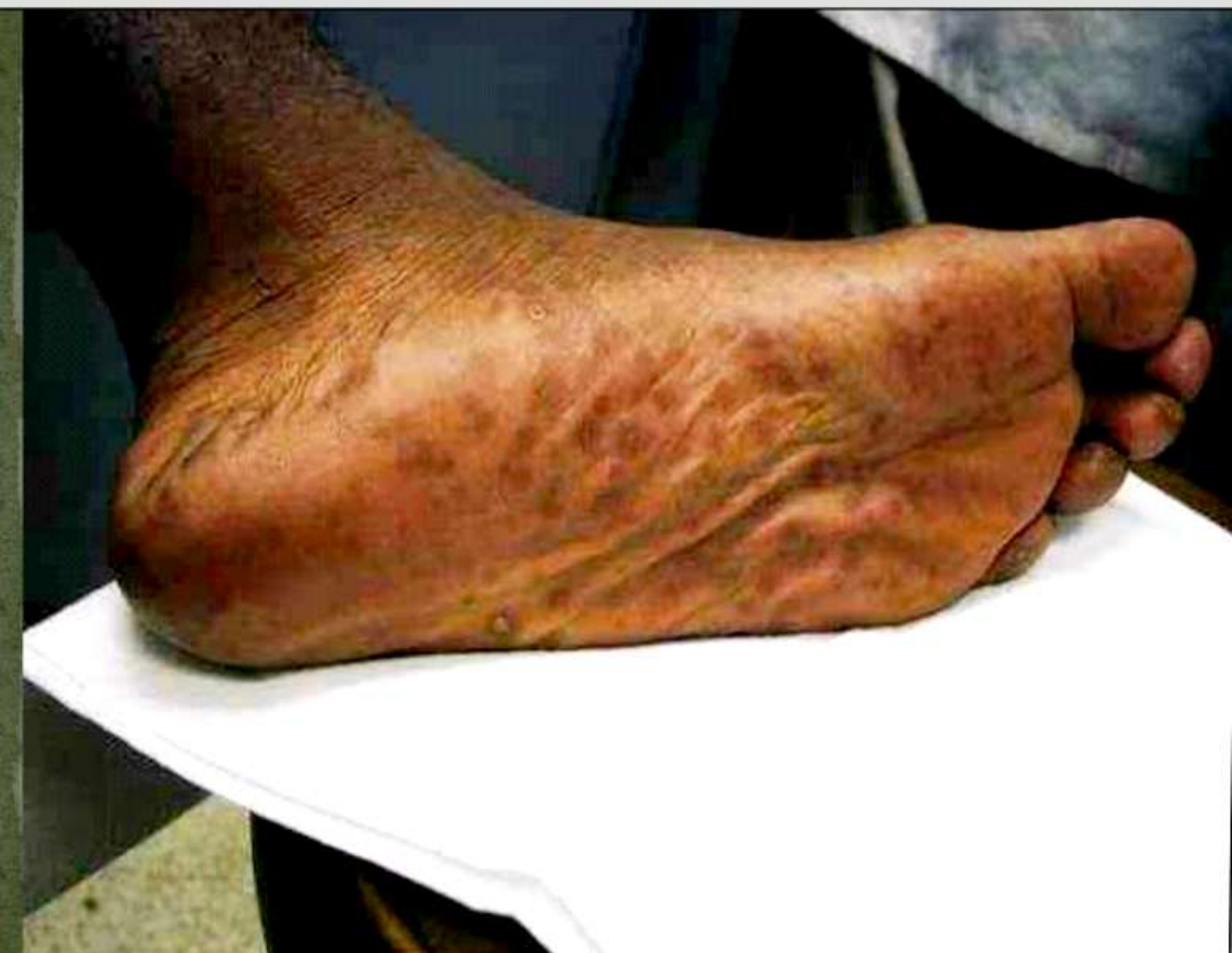

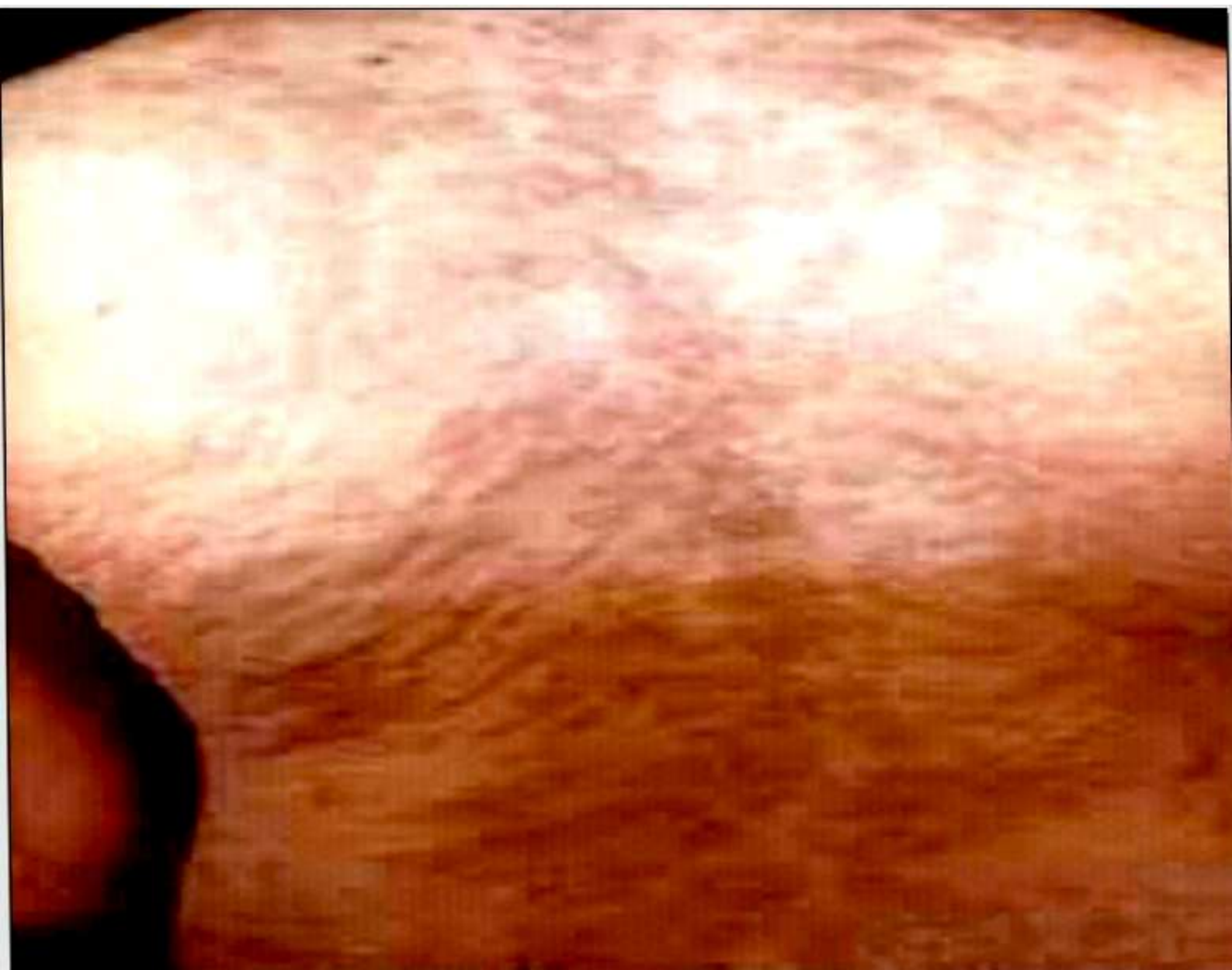

Image 6.
Erythema multiforme

Image 7.
Erythema multiforme

Image 8.
Erythema multiforme



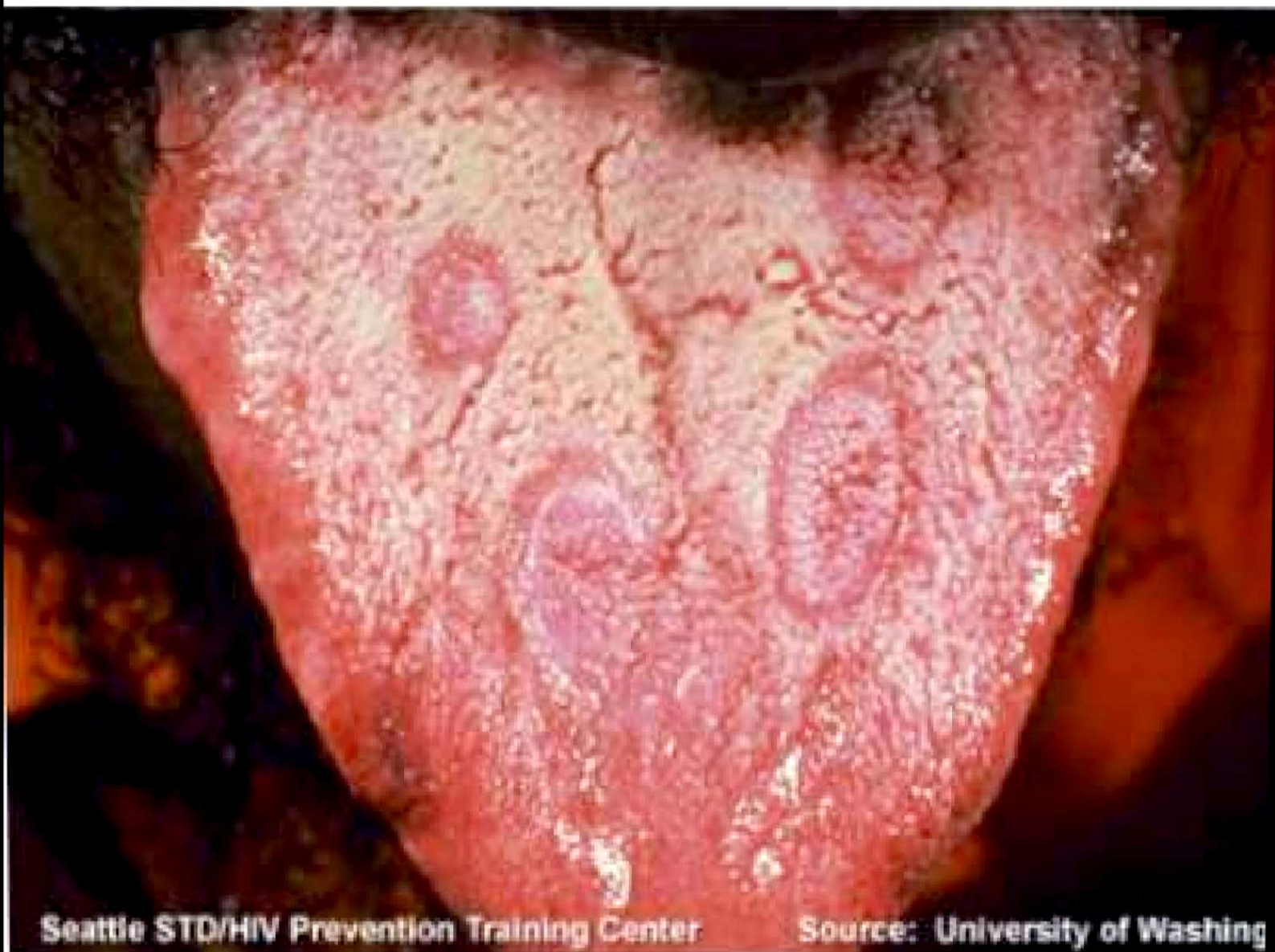

Seattle STD/HIV Prevention Training Center

Source: University of Washing

Image 9-7. Mucous patches

Description: Mucous patches on the tongue in secondary syphilis

CLOS



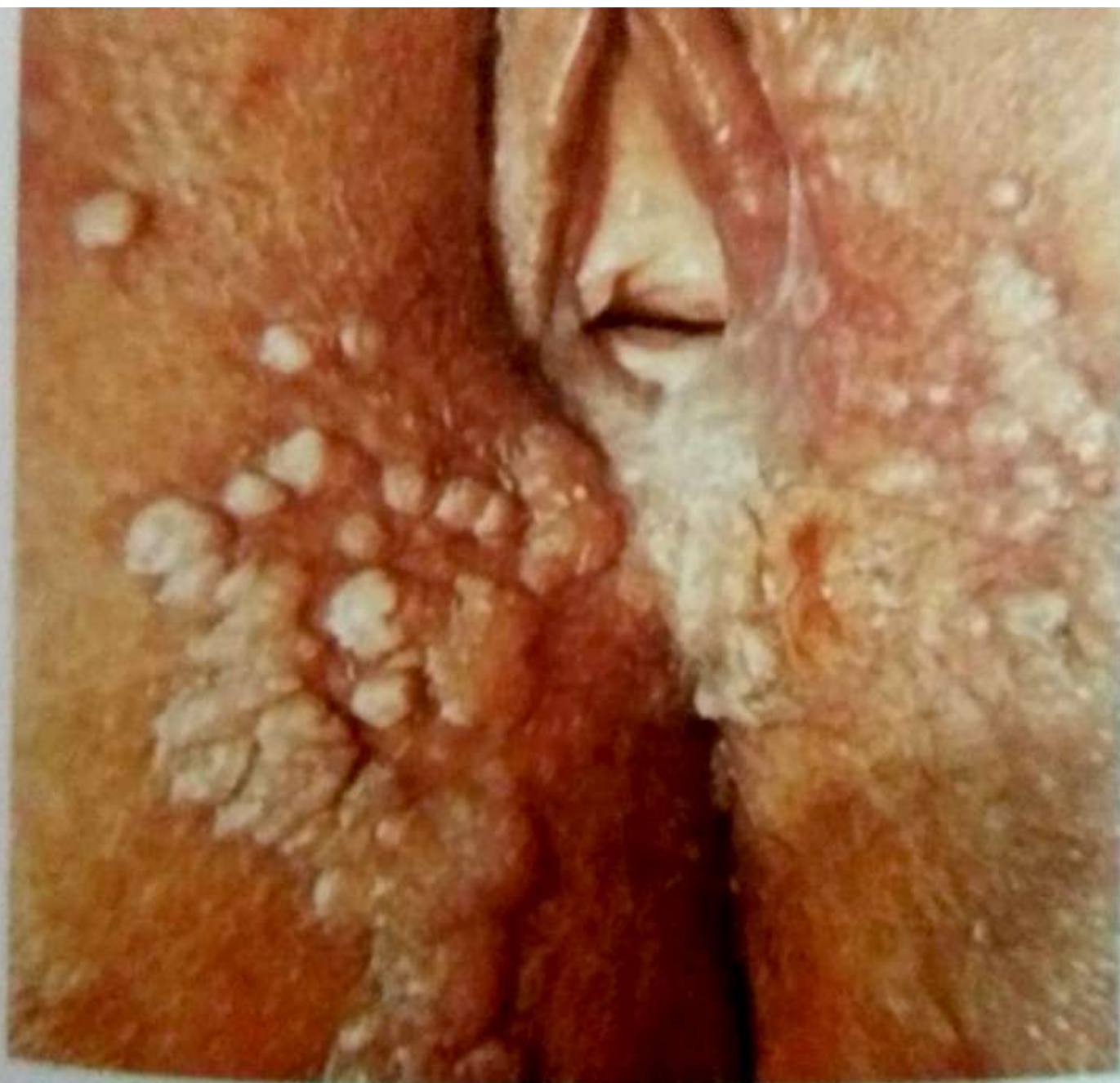

Photo 34-33: Condyloma lata; *vulva*.

Condyloma lata





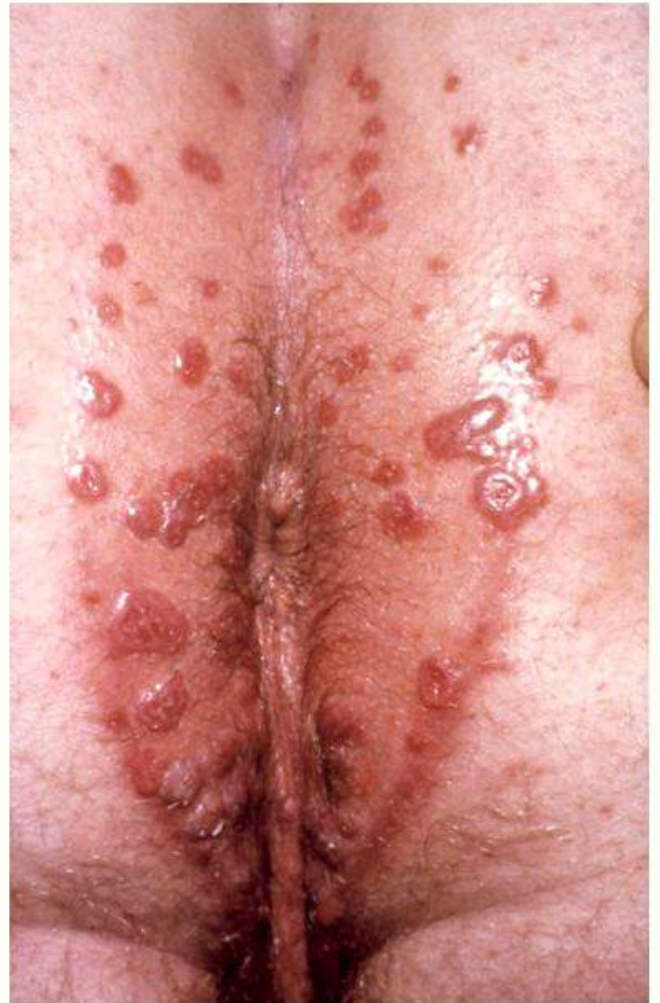

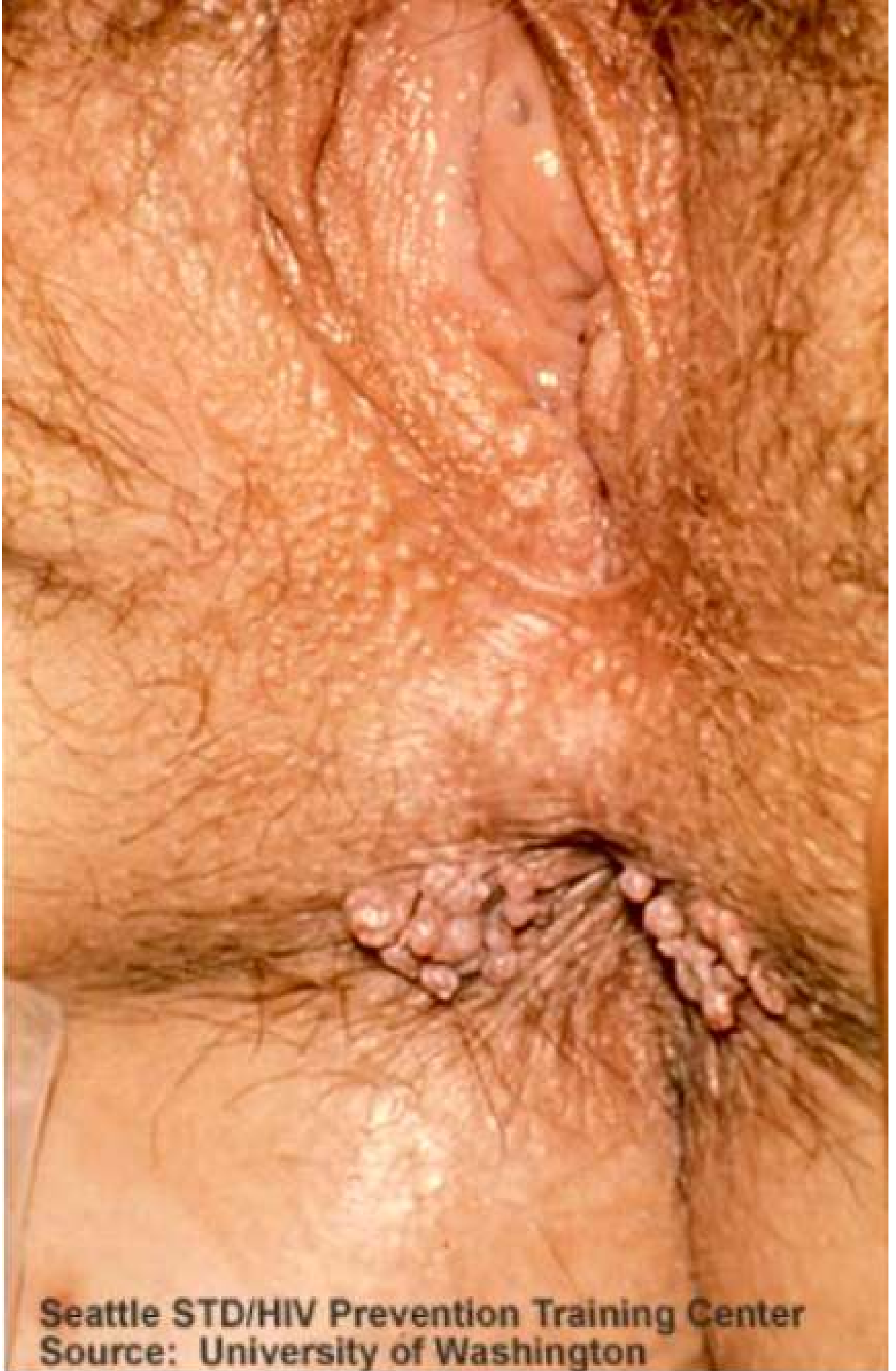

Seattle STD/HIV Prevention Training Center
Source: University of Washington

chancroid





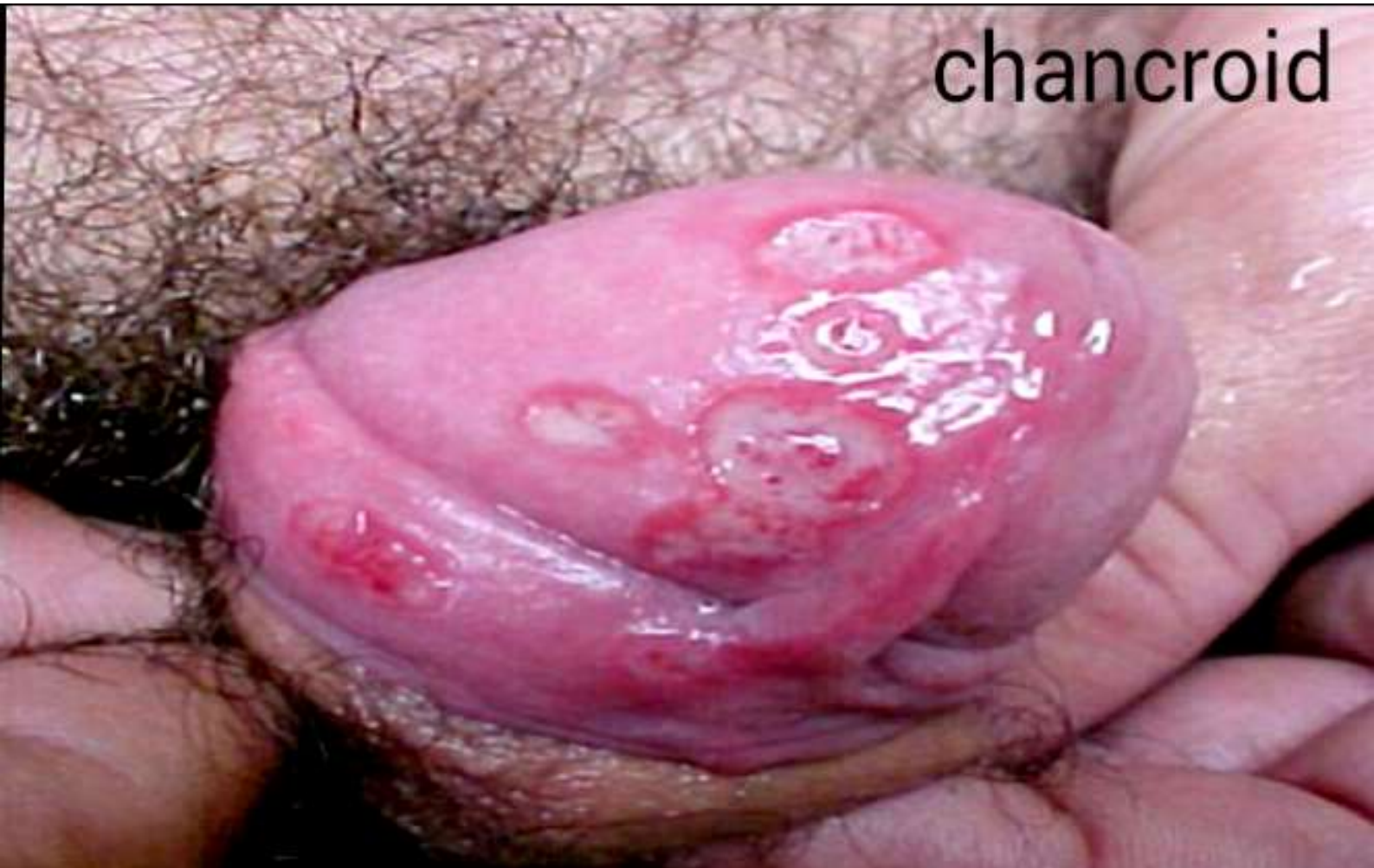

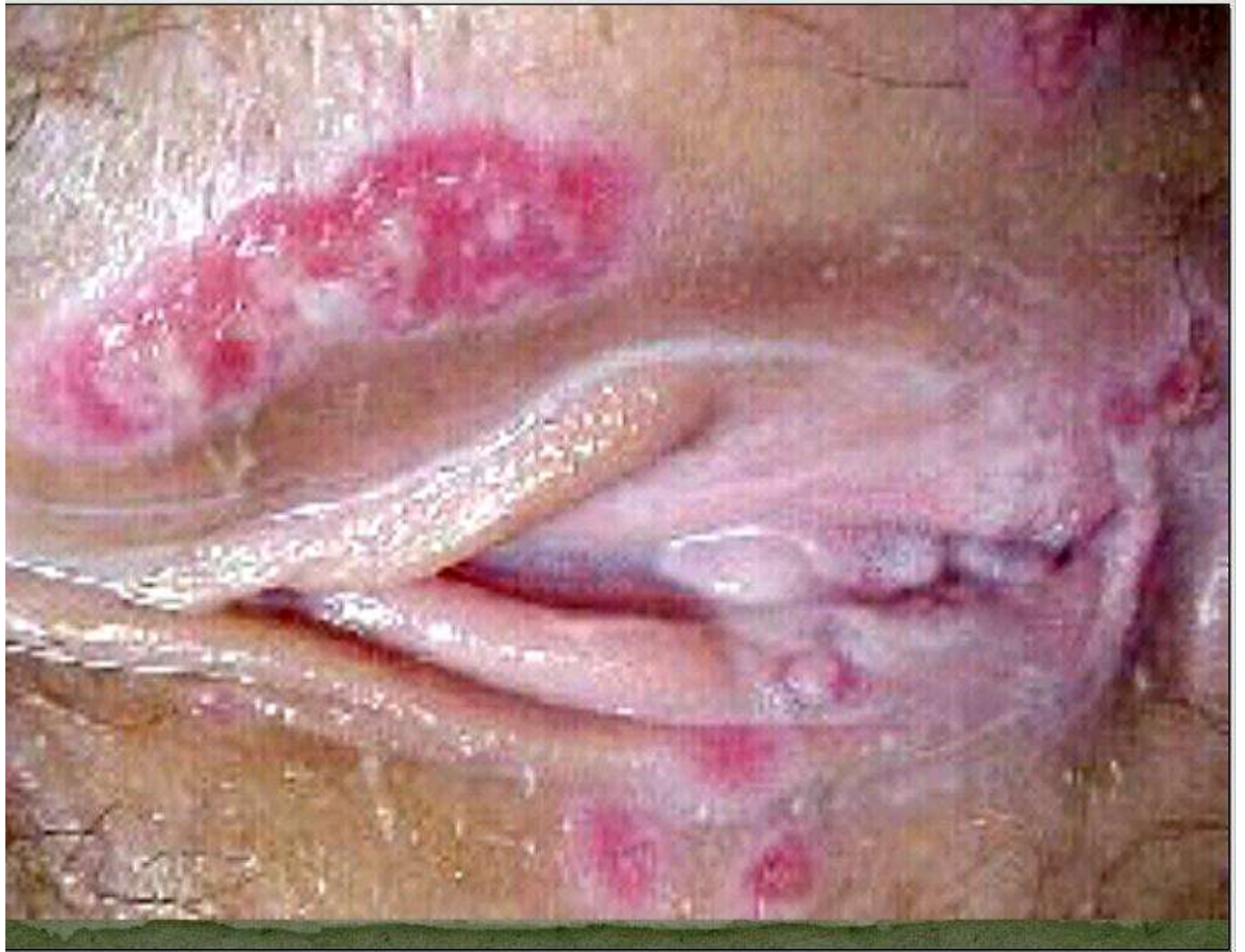

chancroid

تم النسخ إلى الحافظة.

Multiple shallow non indurated ulcers of 10 days duration... What is the diagnosis?



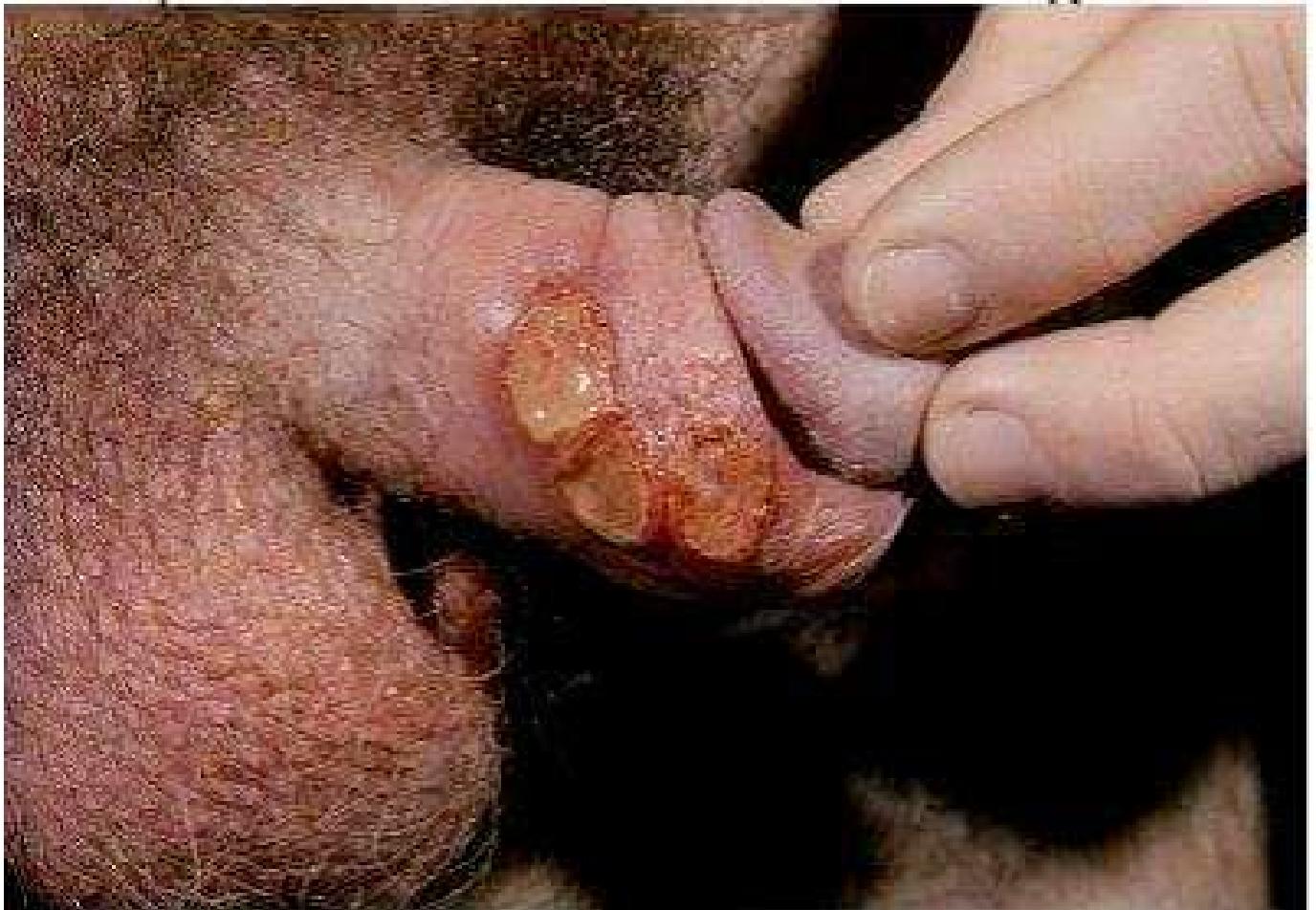

chancroid





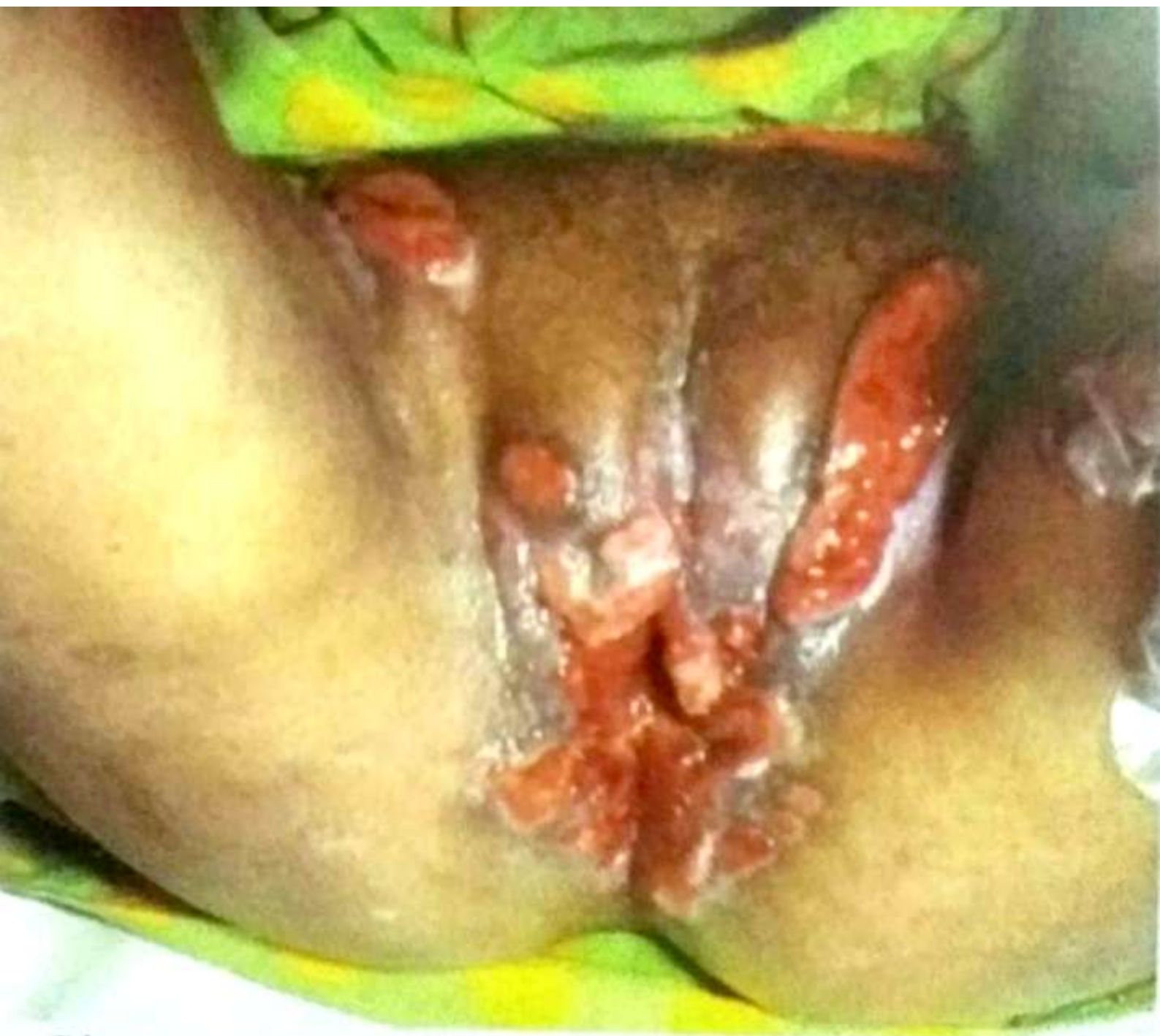

Photo 34-21: Granuloma inguinale; *advanced ulceration of the genital area. If granuloma inguinale is left untreated or treatment is delayed*



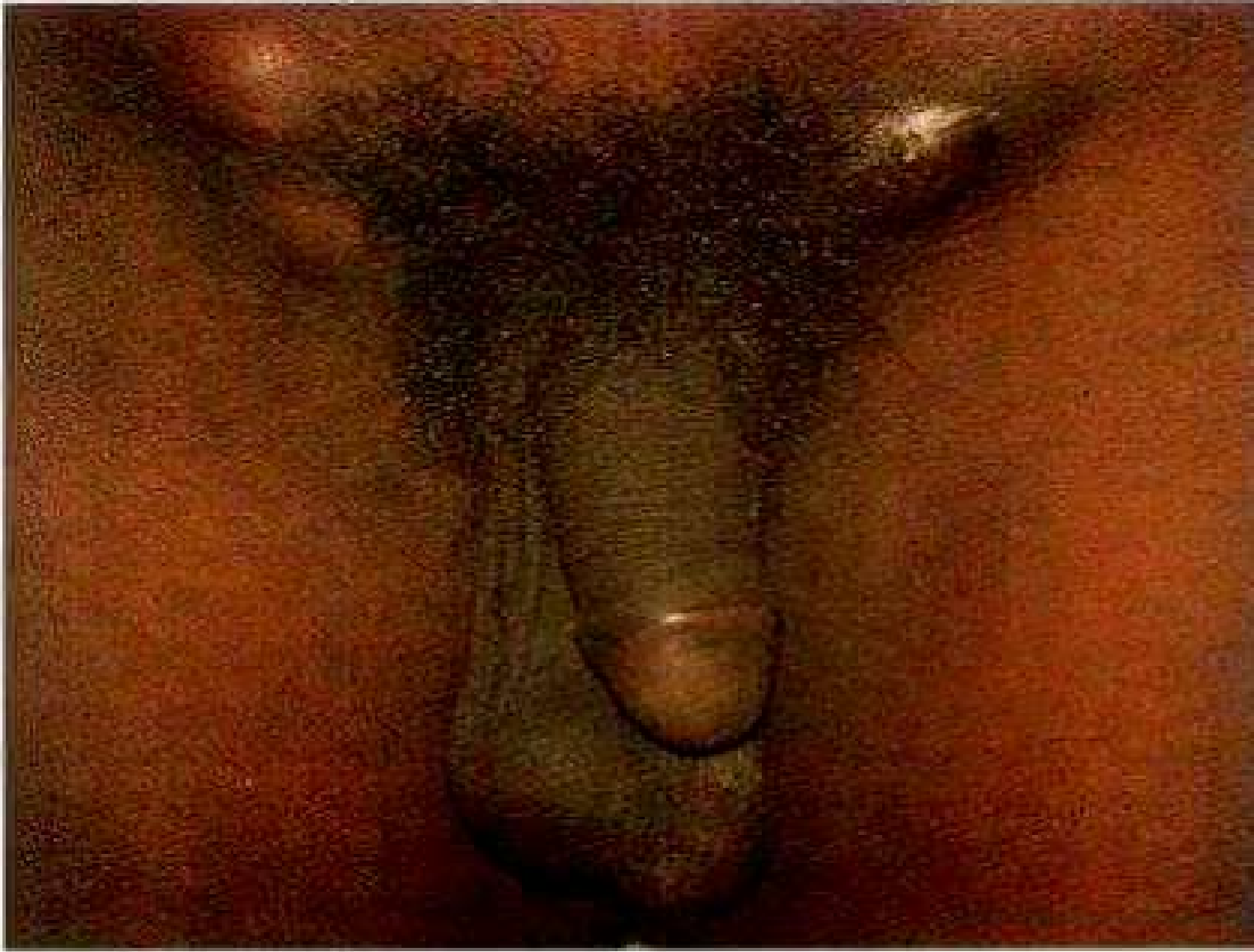

Lymphogranuloma venereum



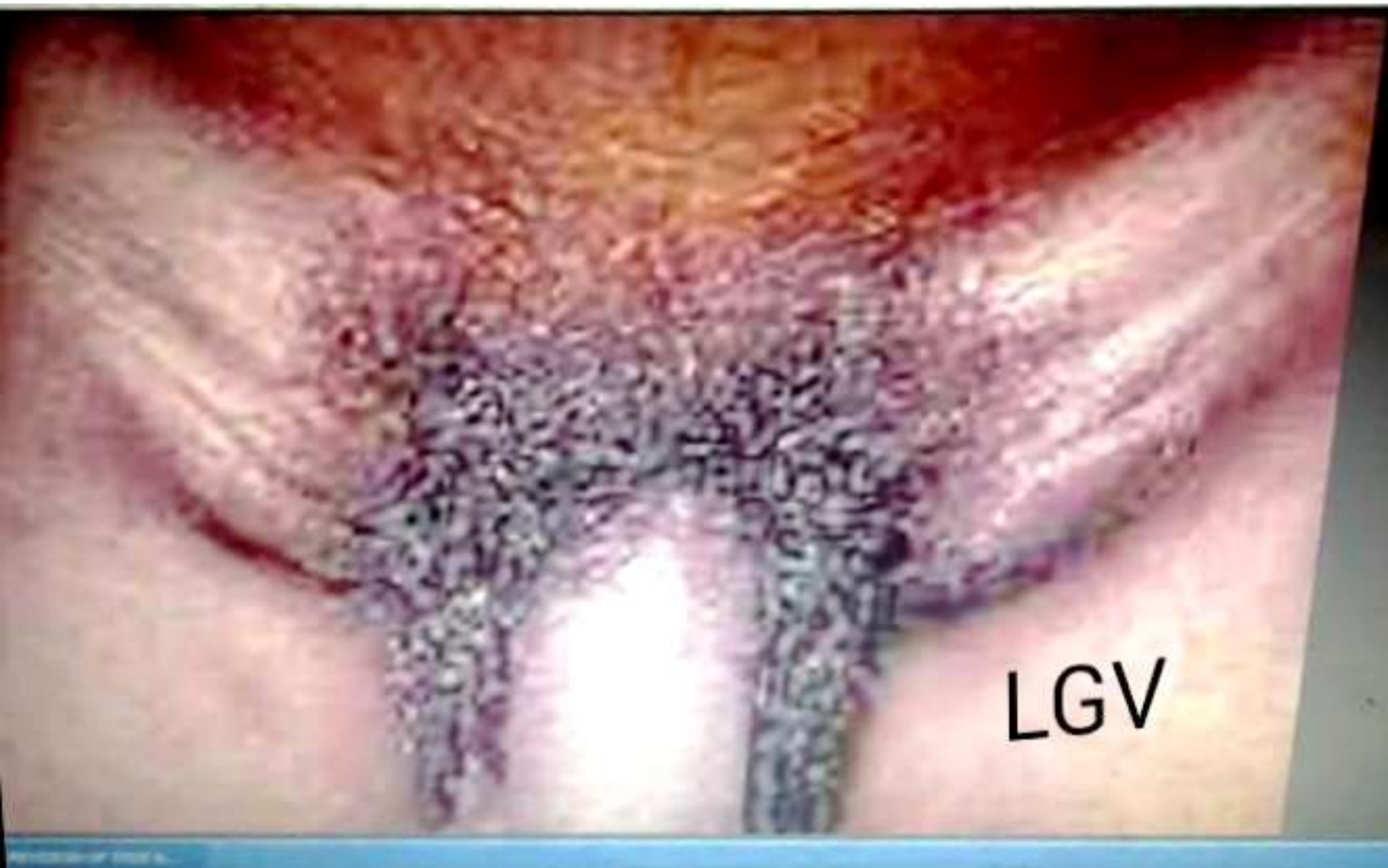

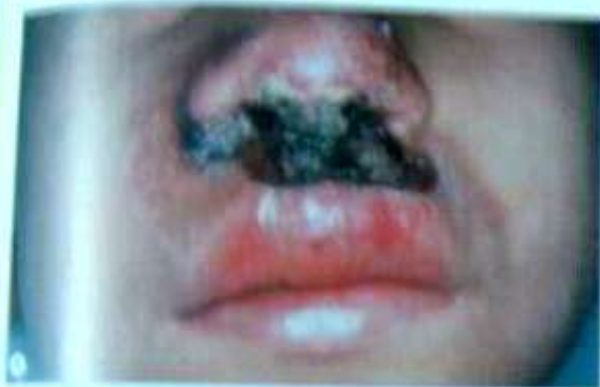

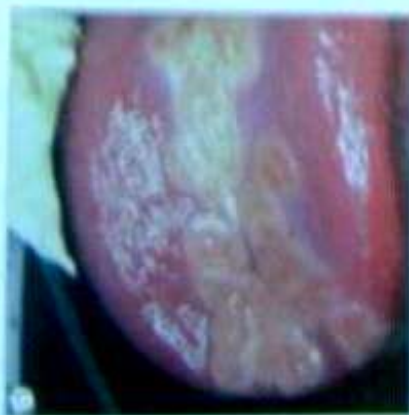

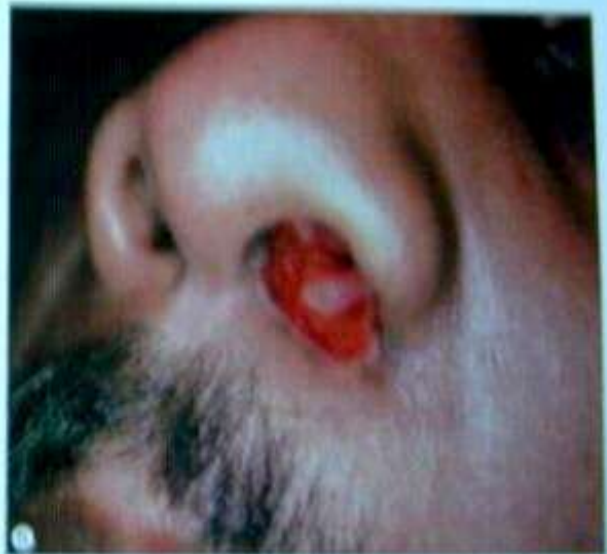

Fig. 90.8 Herpes simplex virus infections in immunocompromised hosts. Emerging ulcerations in a child with acute lymphocytic leukemia who was presumed to have a Herpes infection (A) and a young man with AIDS (B). (continued) (C) Herpes infection on the tongue (C).

HSV 2

19 12:08 AM

ic granuloma, psuedolymphomatous lymphoma

genesis



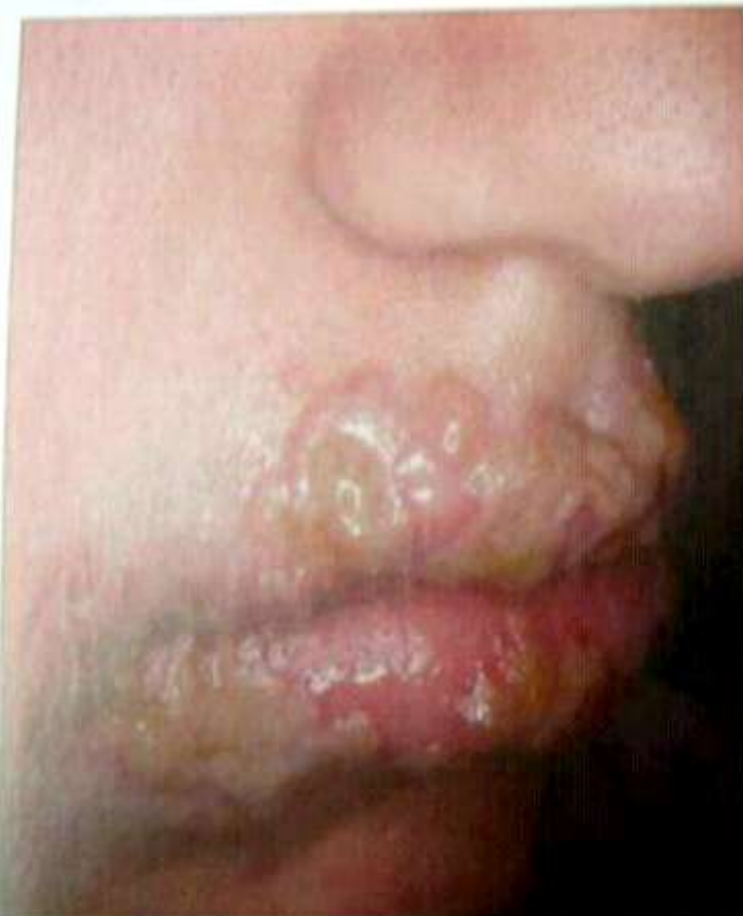

Fig. 80.2 Primary herpes simplex virus type 2 infection in a teenager. Note the scalloped borders. Courtesy of Jean Bolognia, M.D.

18 12:00 AM



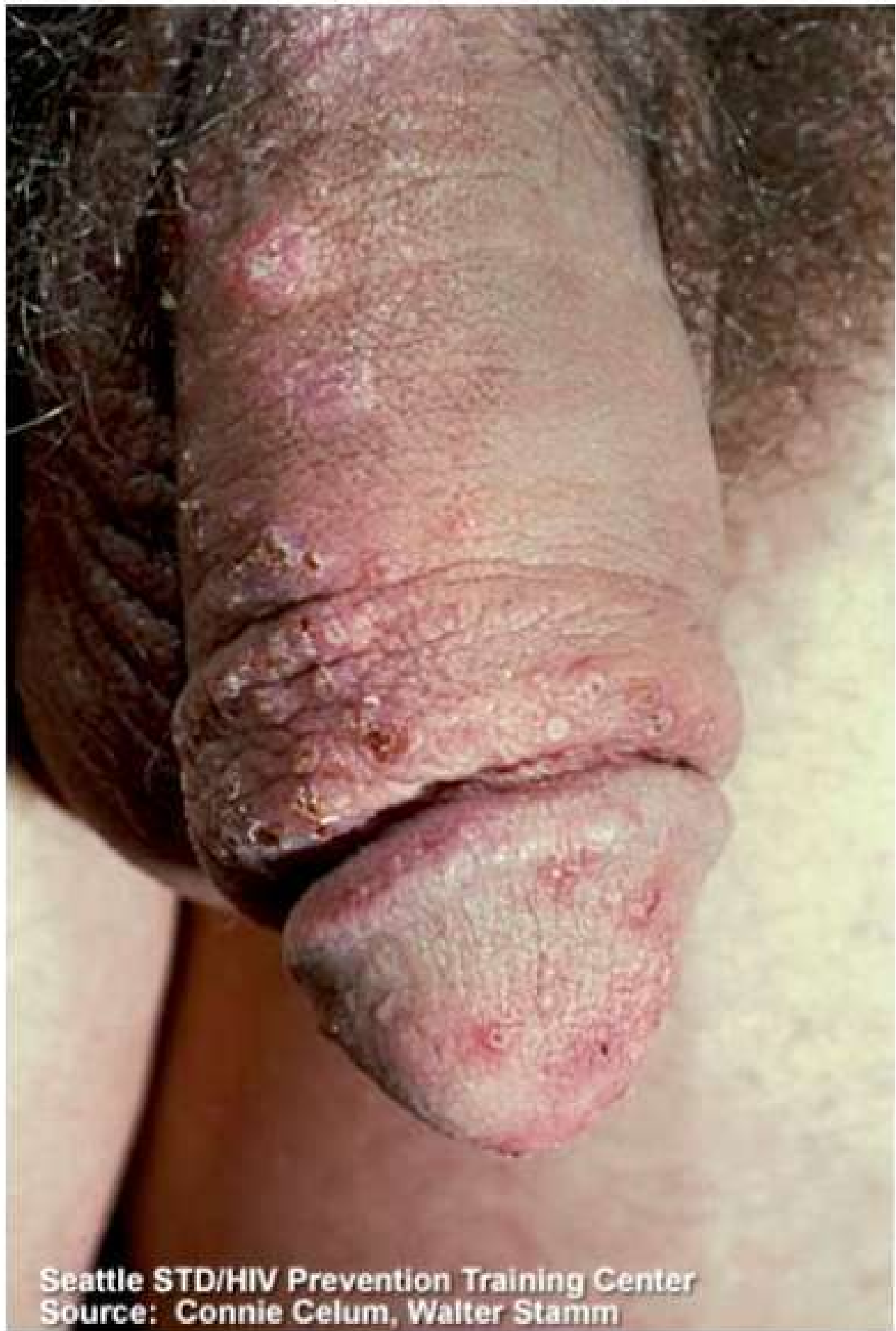

Seattle STD/HIV Prevention Training Center
Source: Connie Celum, Walter Stamm

Image 9-2. HSV infection

Description: Severe primary HSV infection with penile edema

CLOSE X





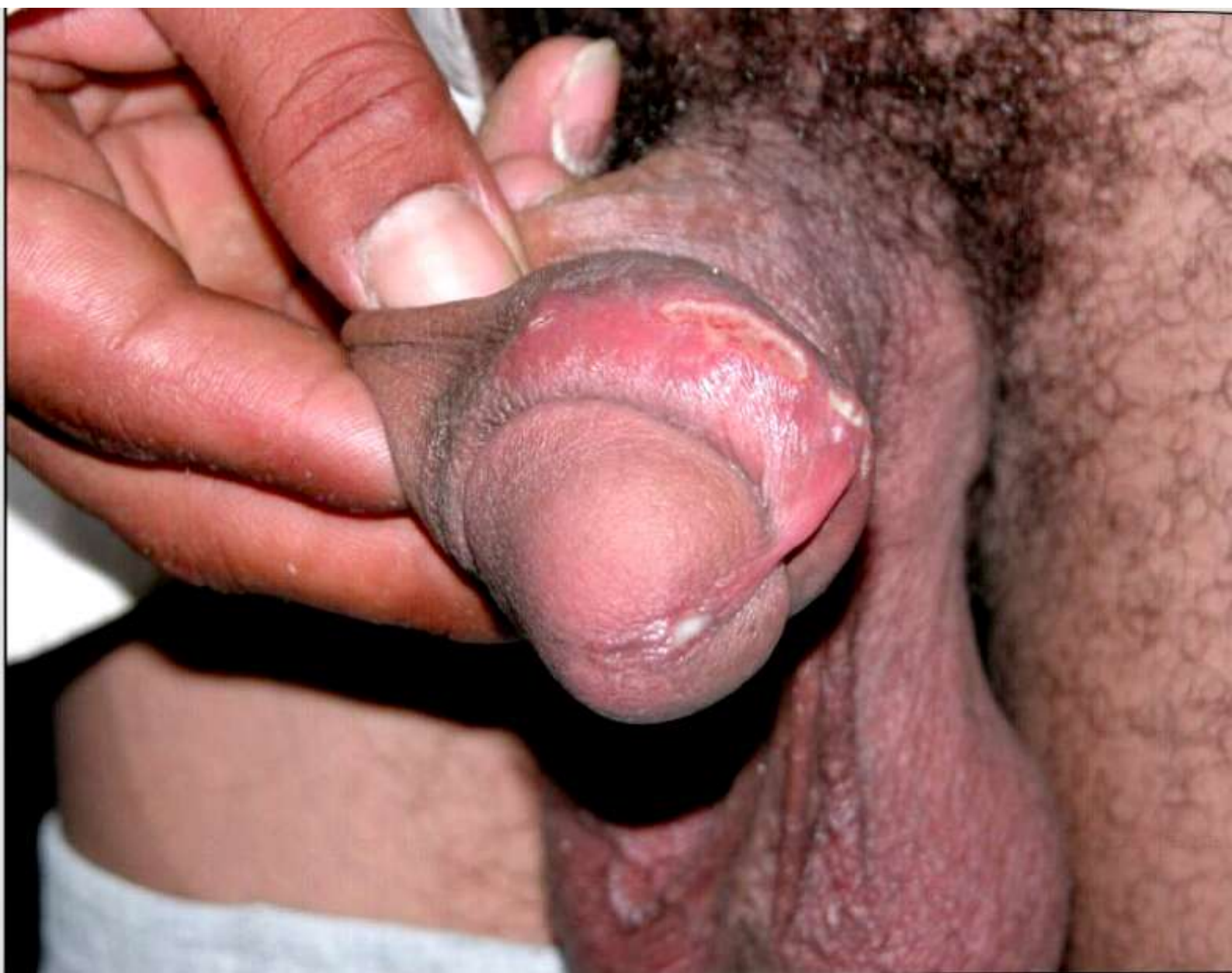

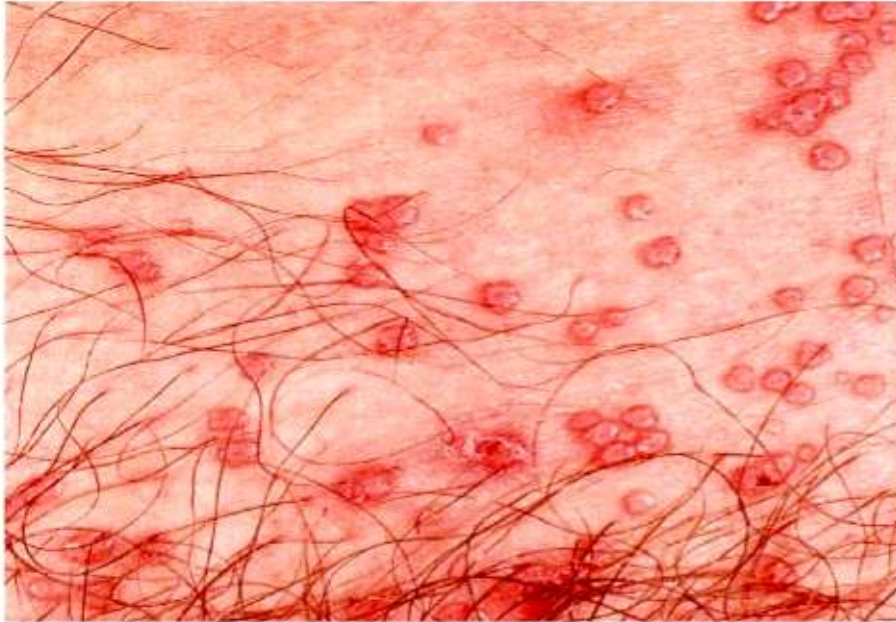

Molluscum contagiosum



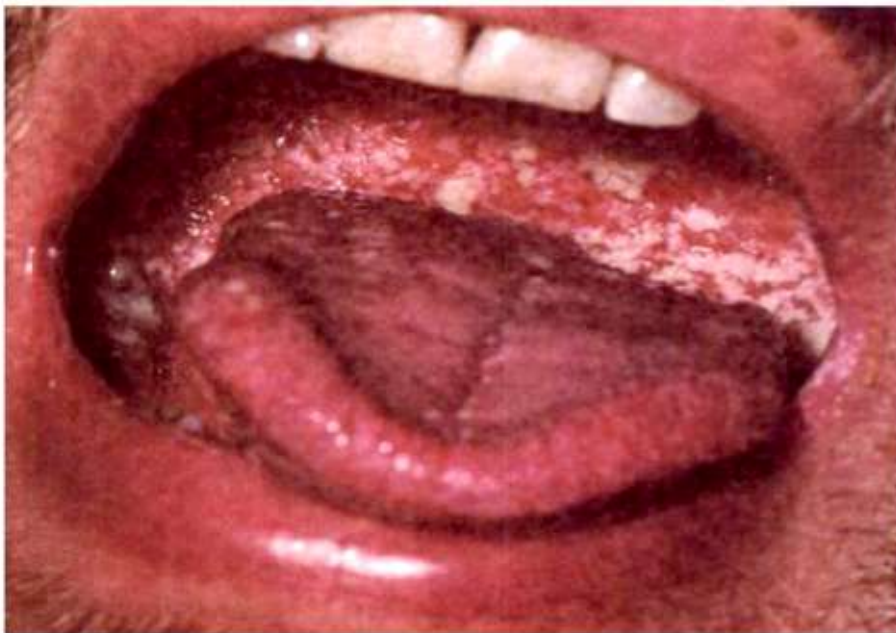

Oral Candidiasis in HIV patient



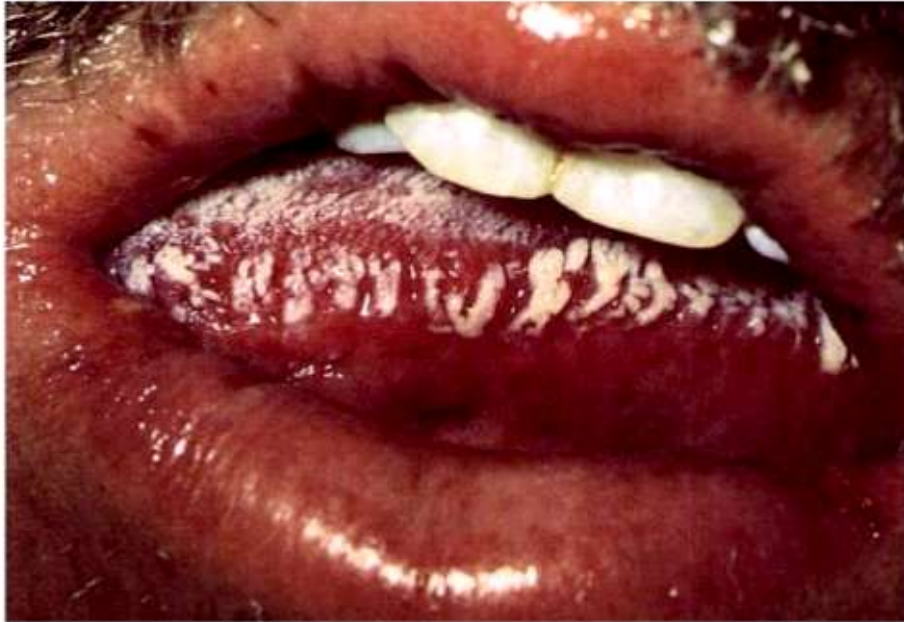

Hairy leucoplakia in HIV patient



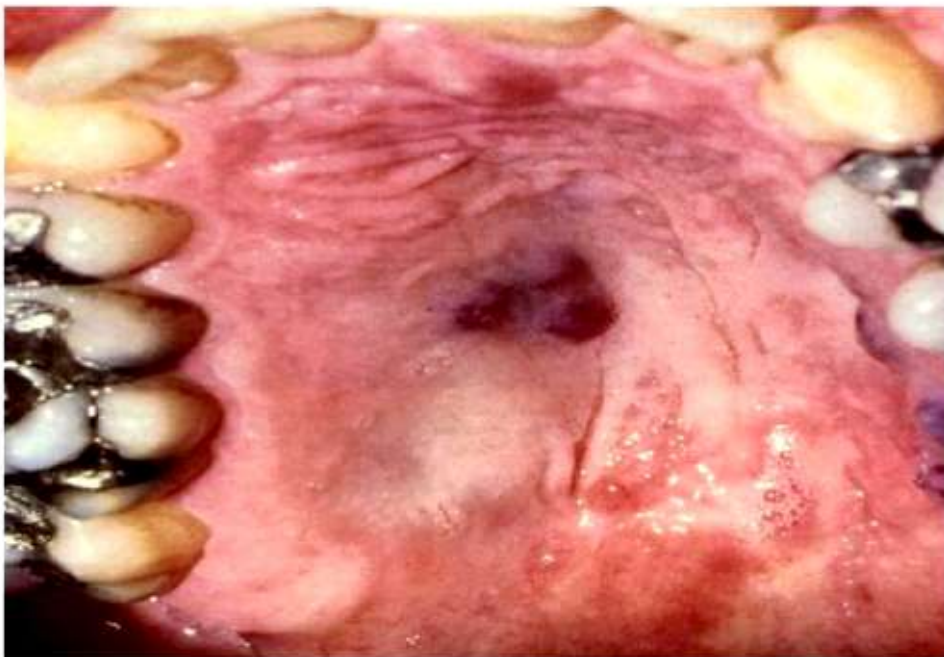

Kaposi's sarcoma of the palate in AIDS



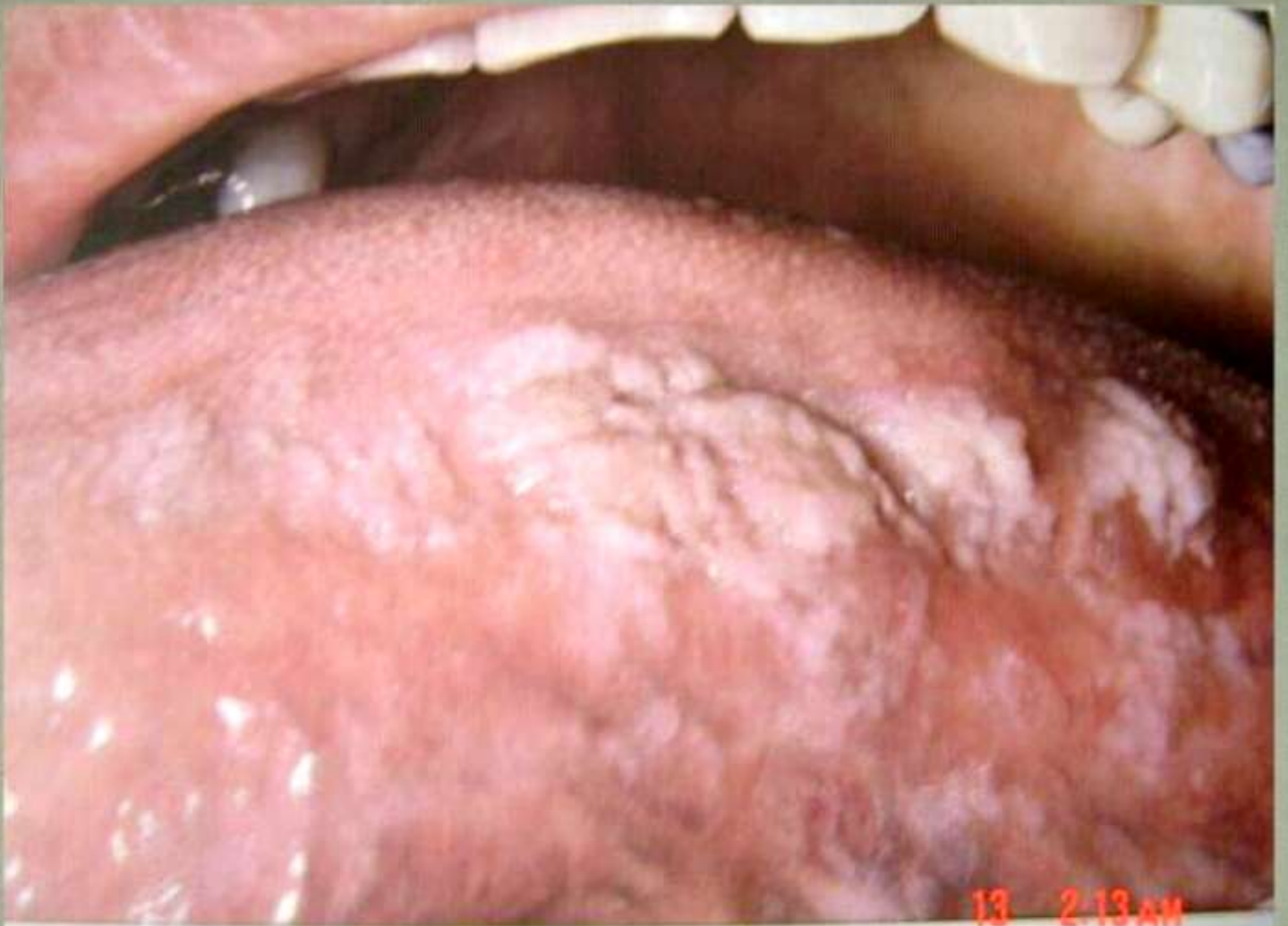

16 Oral hairy leukoplakia. This shaggy white hyperkeratotic les



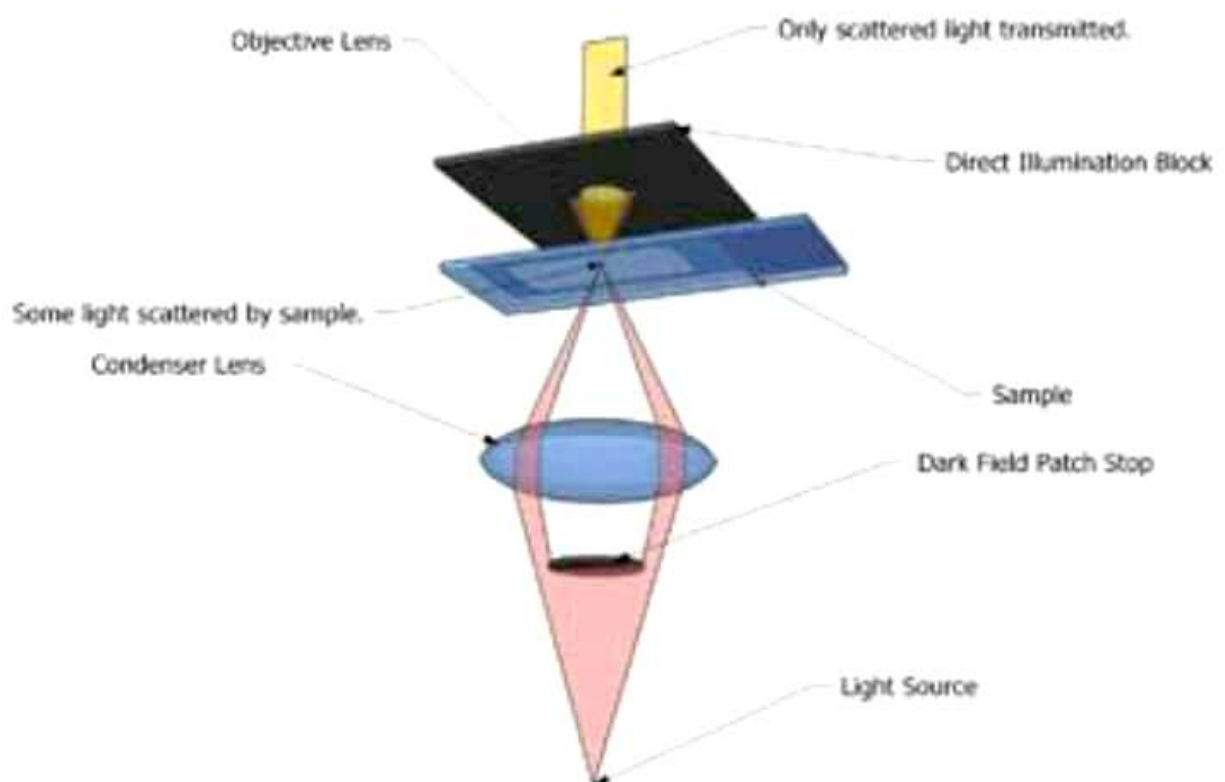

erectile dysfunction





What is the equipment? What is for?



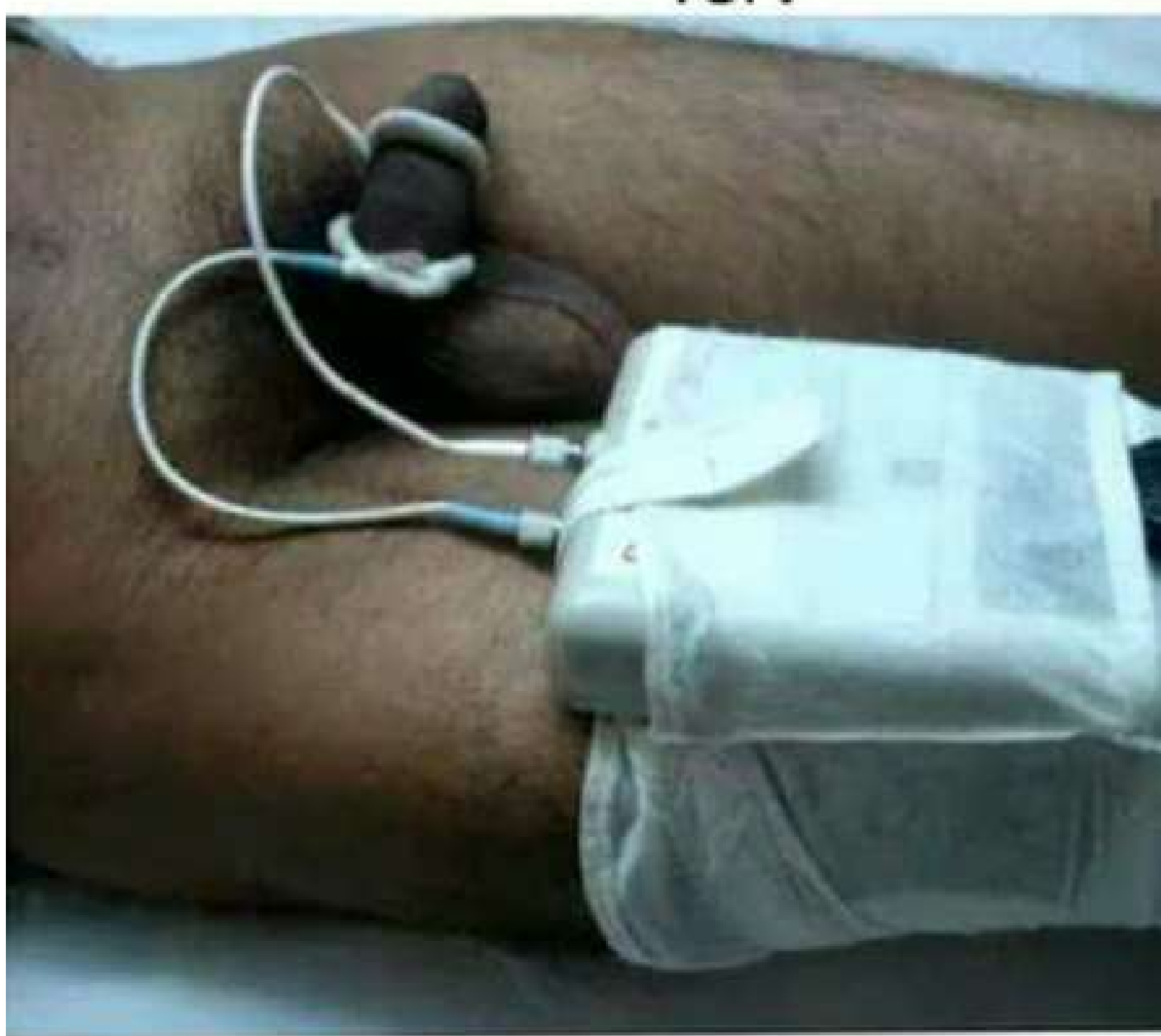

Case 5



What is your conclusion (diagnosis)?



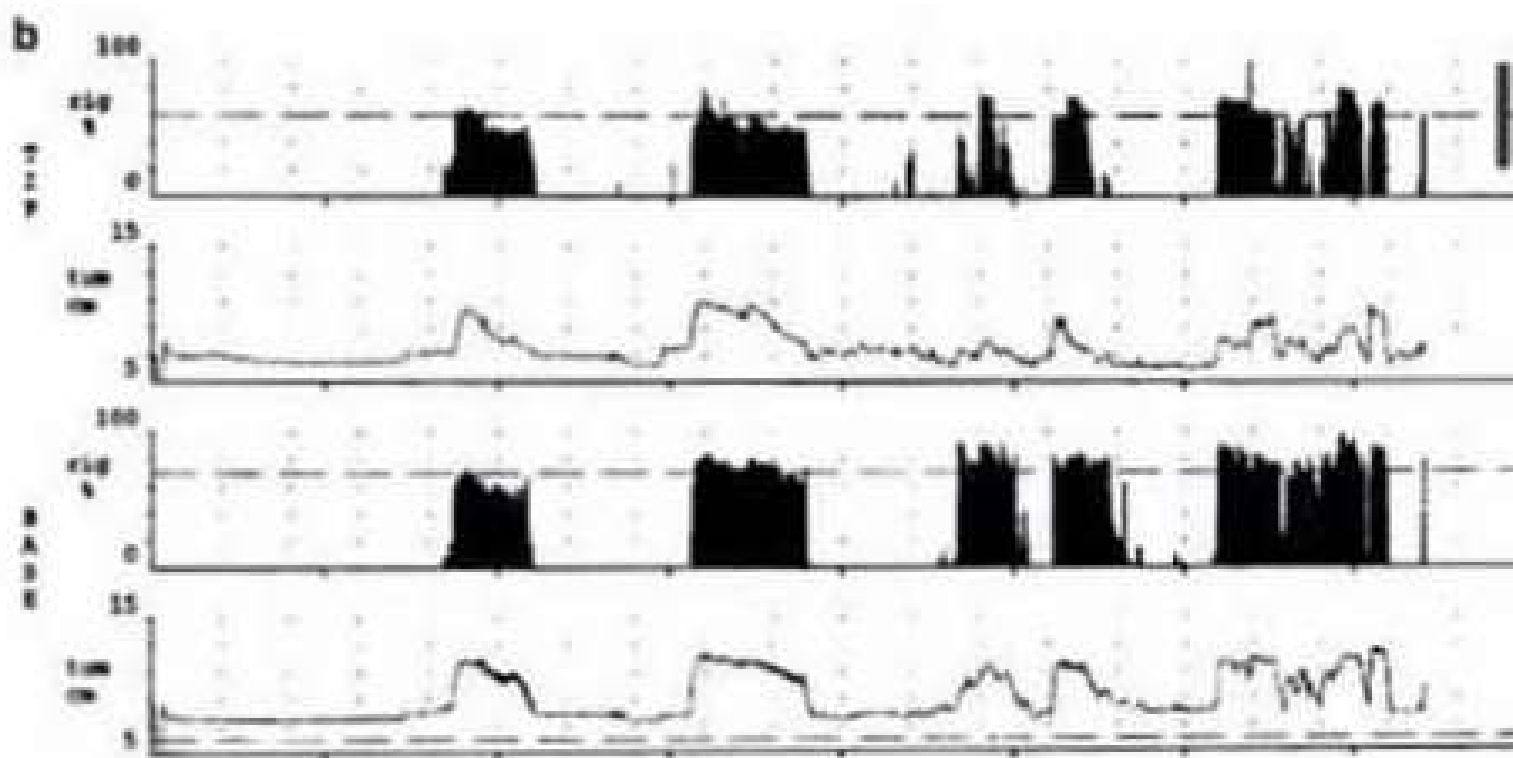

Case 6



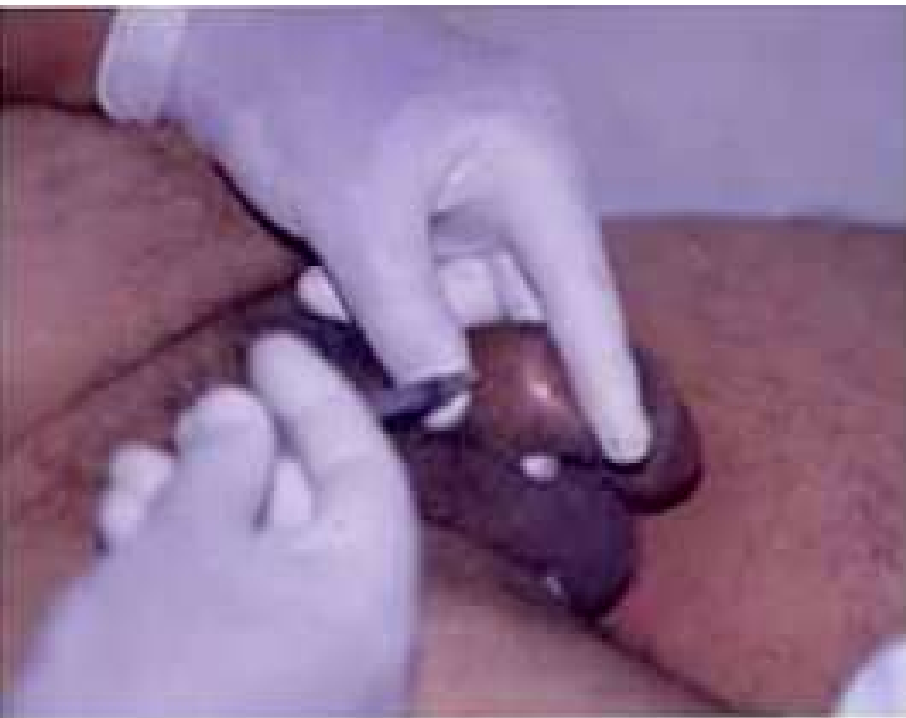

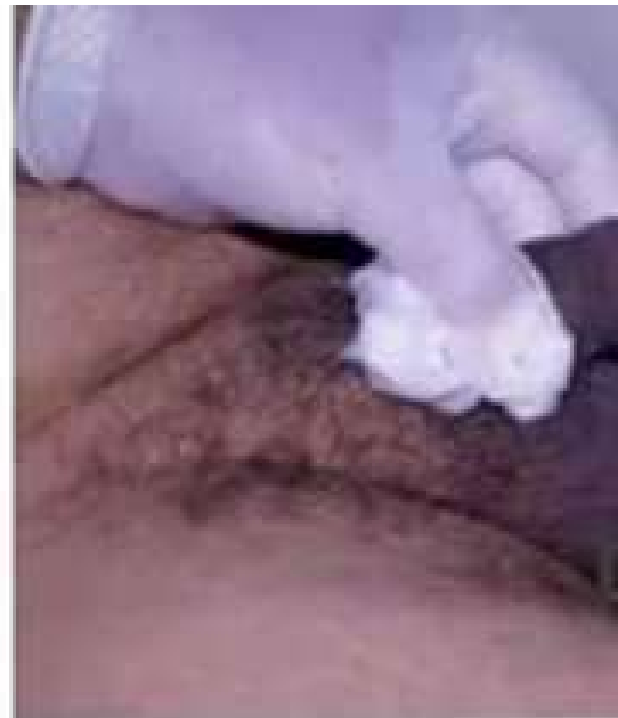

- Name of the test
- Mention 1 substance used with dose

ICI

- 1-what is the device?
- 2- what is the active ingredient?



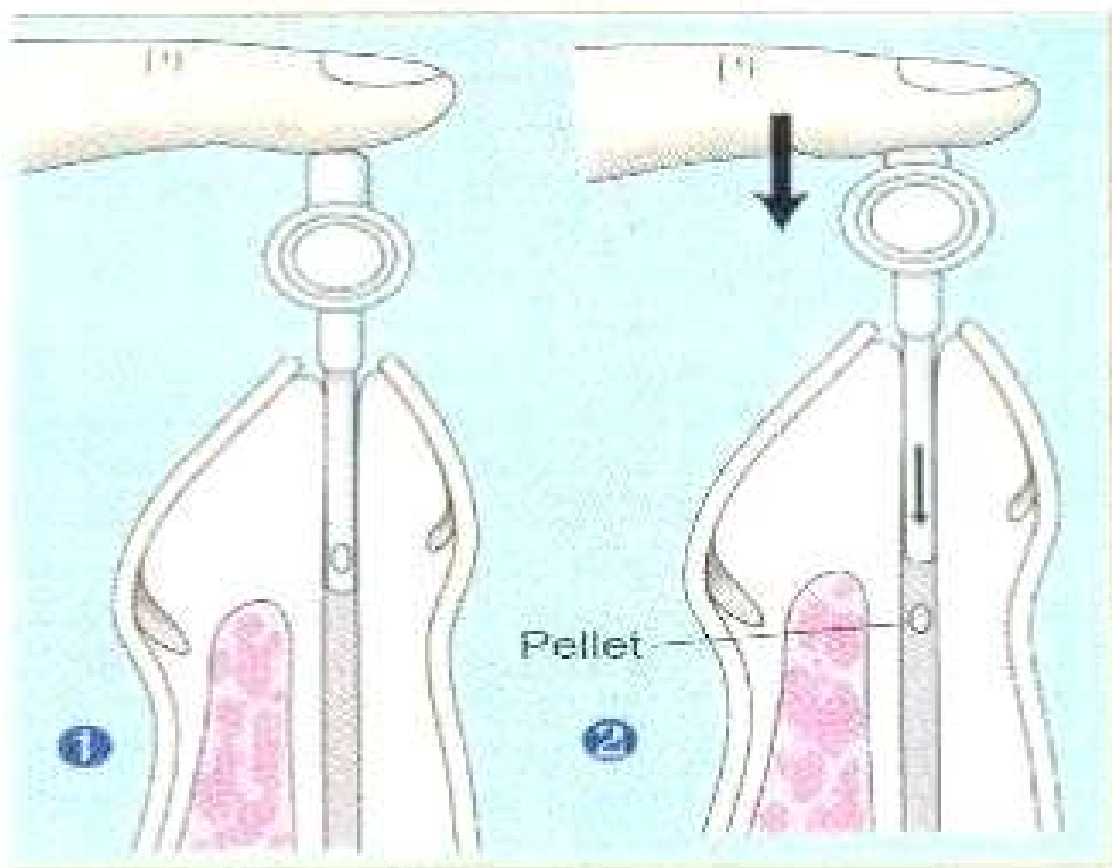

Transurethral “MUSE”





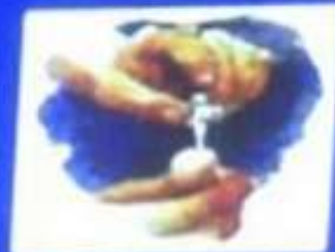

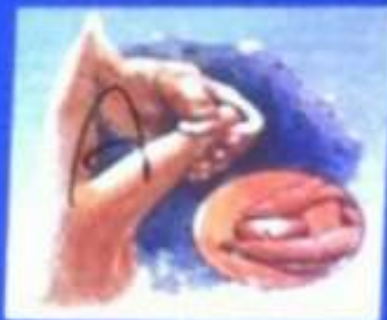

a. Mentor malleable Accuform, semirigid prosthesis.

b. AMS Dynatex with inflatable cylinder



c. Mentor Mark II, inflatable two-piece.

d. AMS Ultrex, inflatable multipart which lengthens by 1-2 cm.

Fig. (15a,b,c,d): Types of Penile prostheses.

31/32

What's name of this operation?
Mention 2 types of the used material?



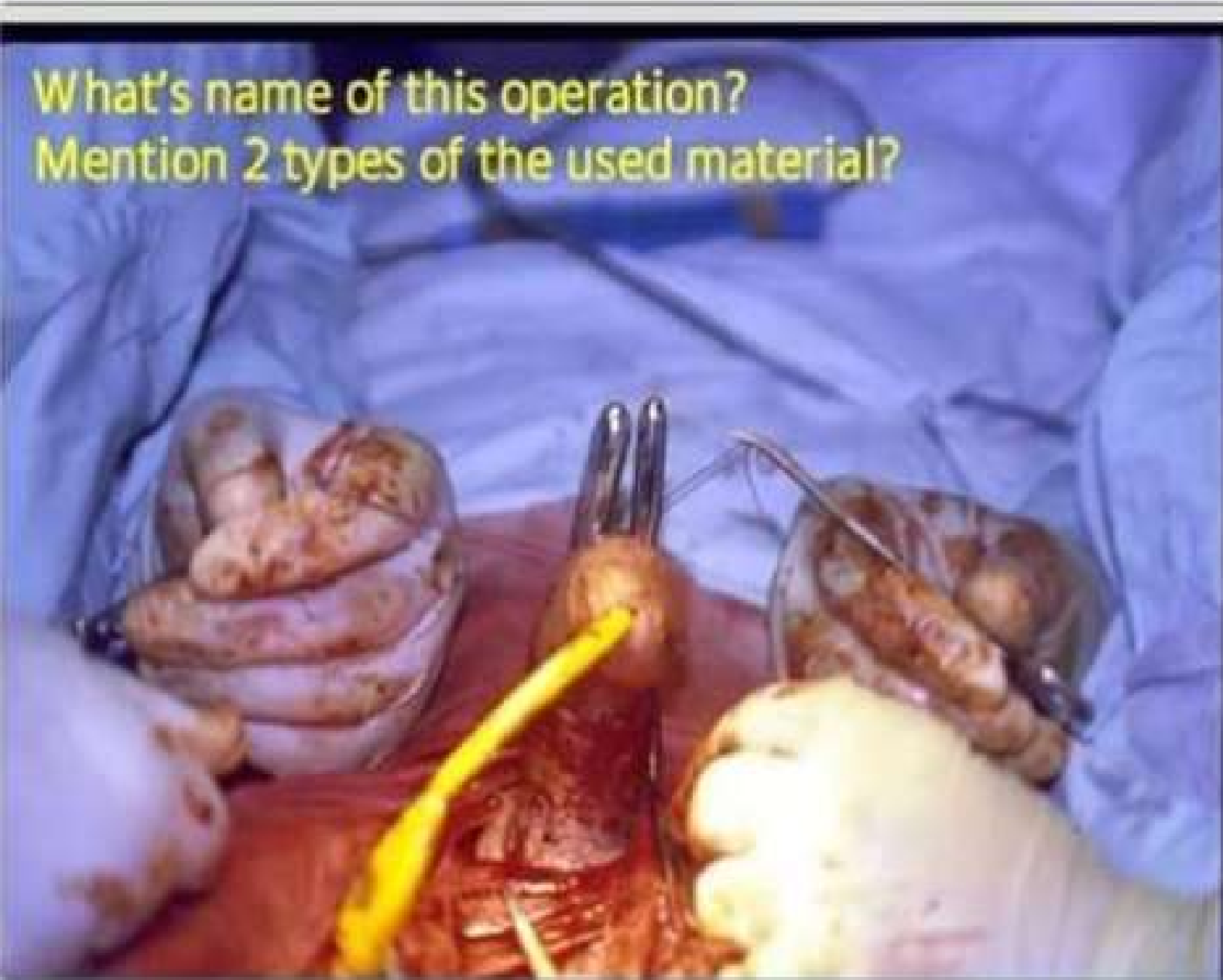

What is this device?



22

Case 1

23

What is this device?





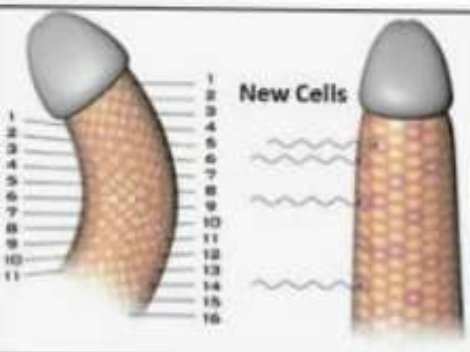

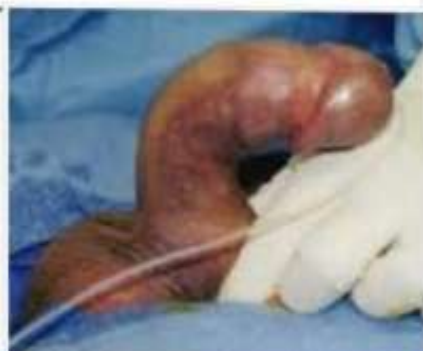

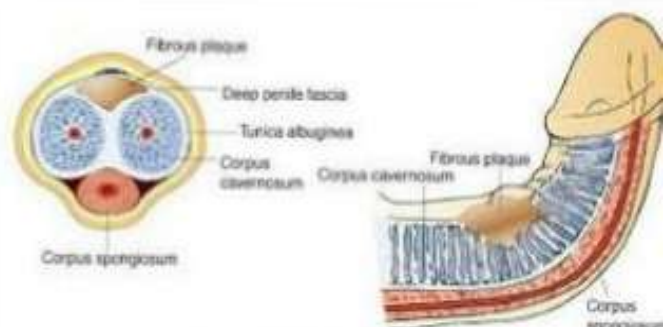

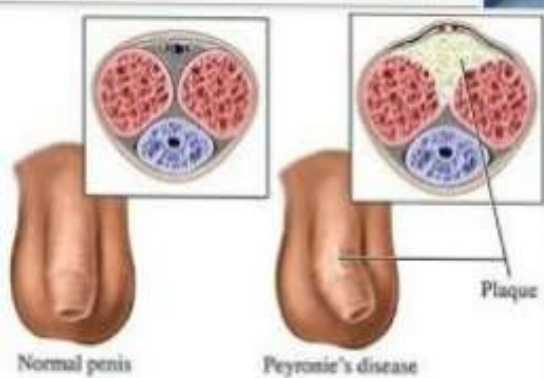

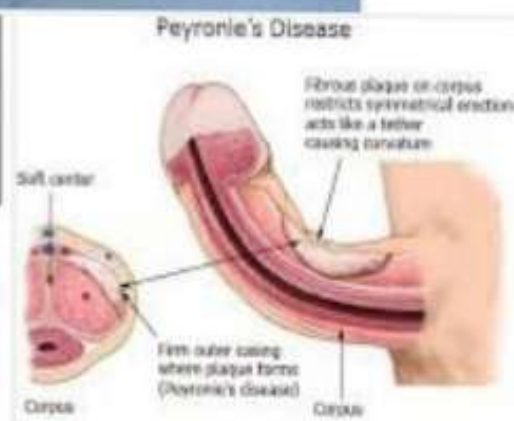

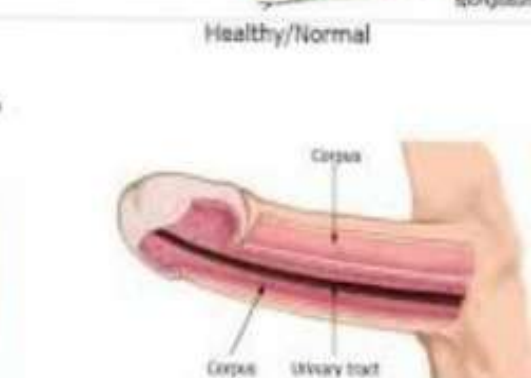

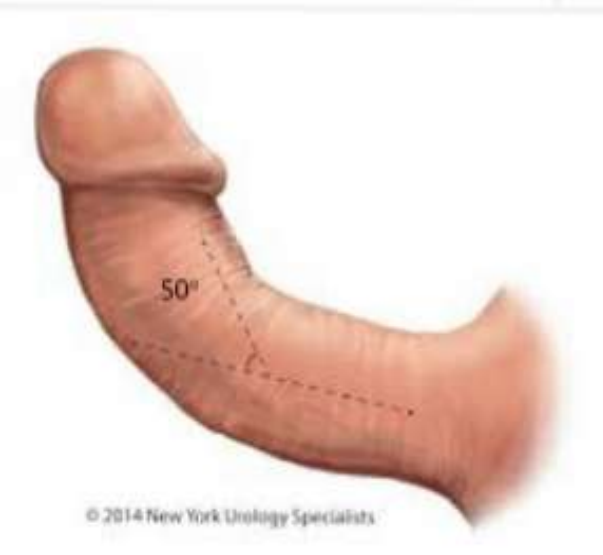

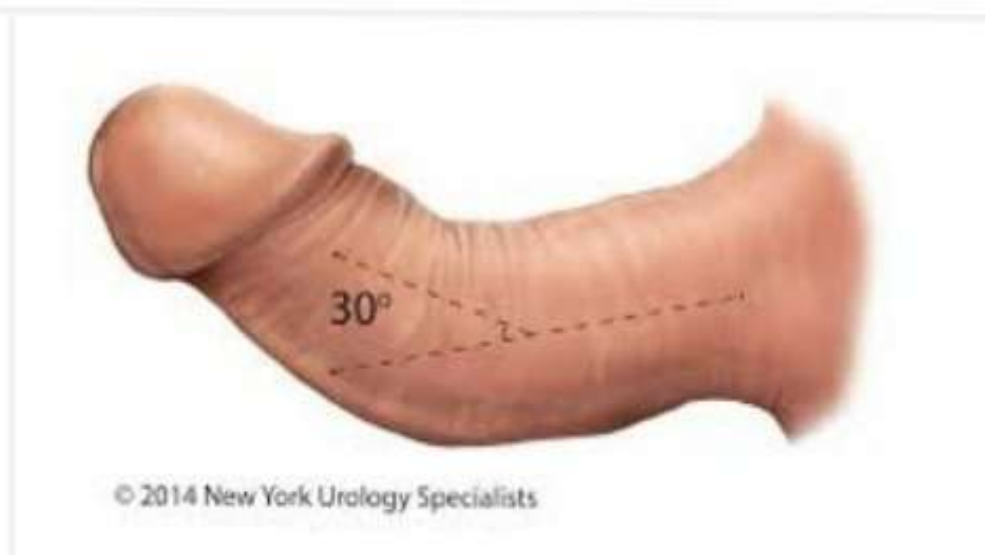

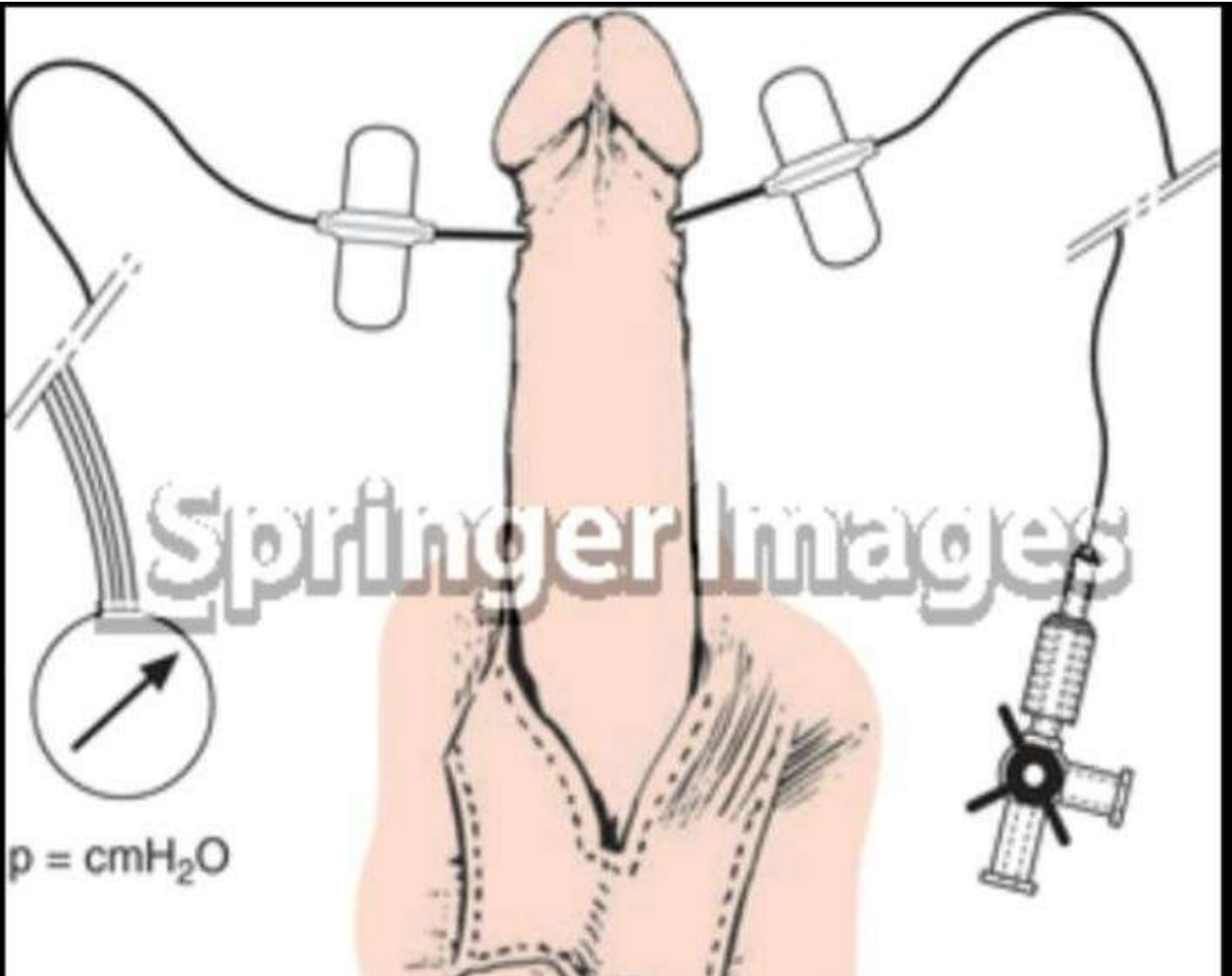

me of the device

es

Malleable



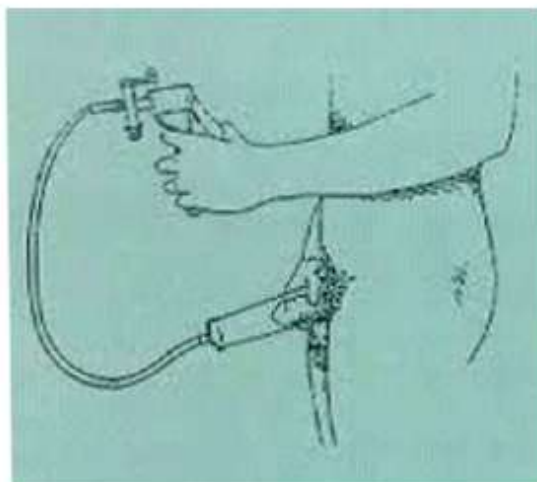

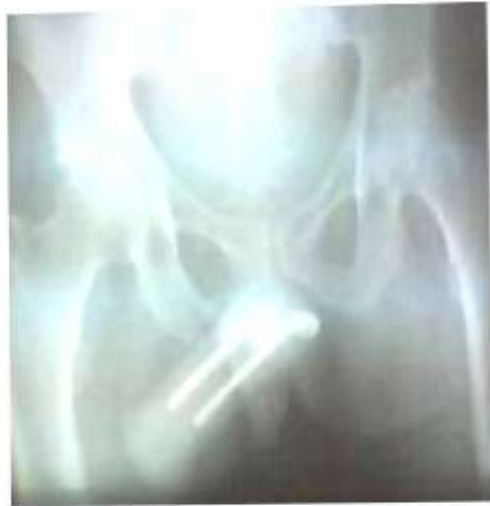

Inflatable





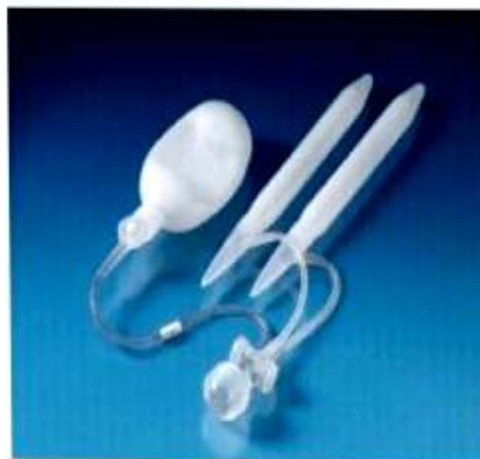

Erect Aid Vaccum Device





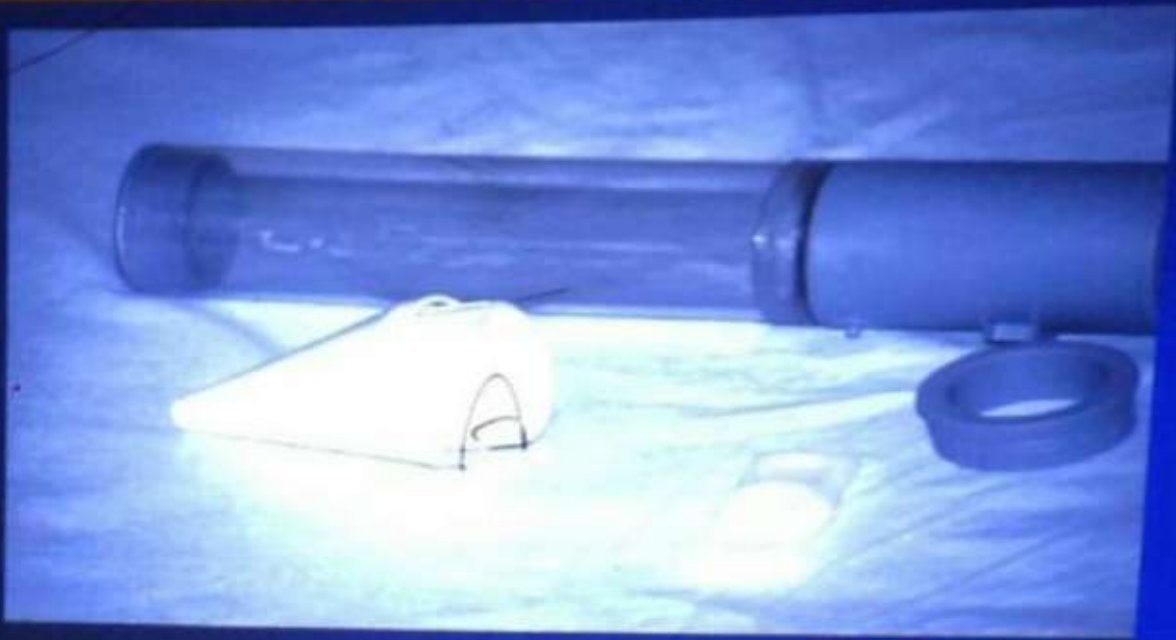

100% Naughty



Yiwa

www.yiwasextoys.com

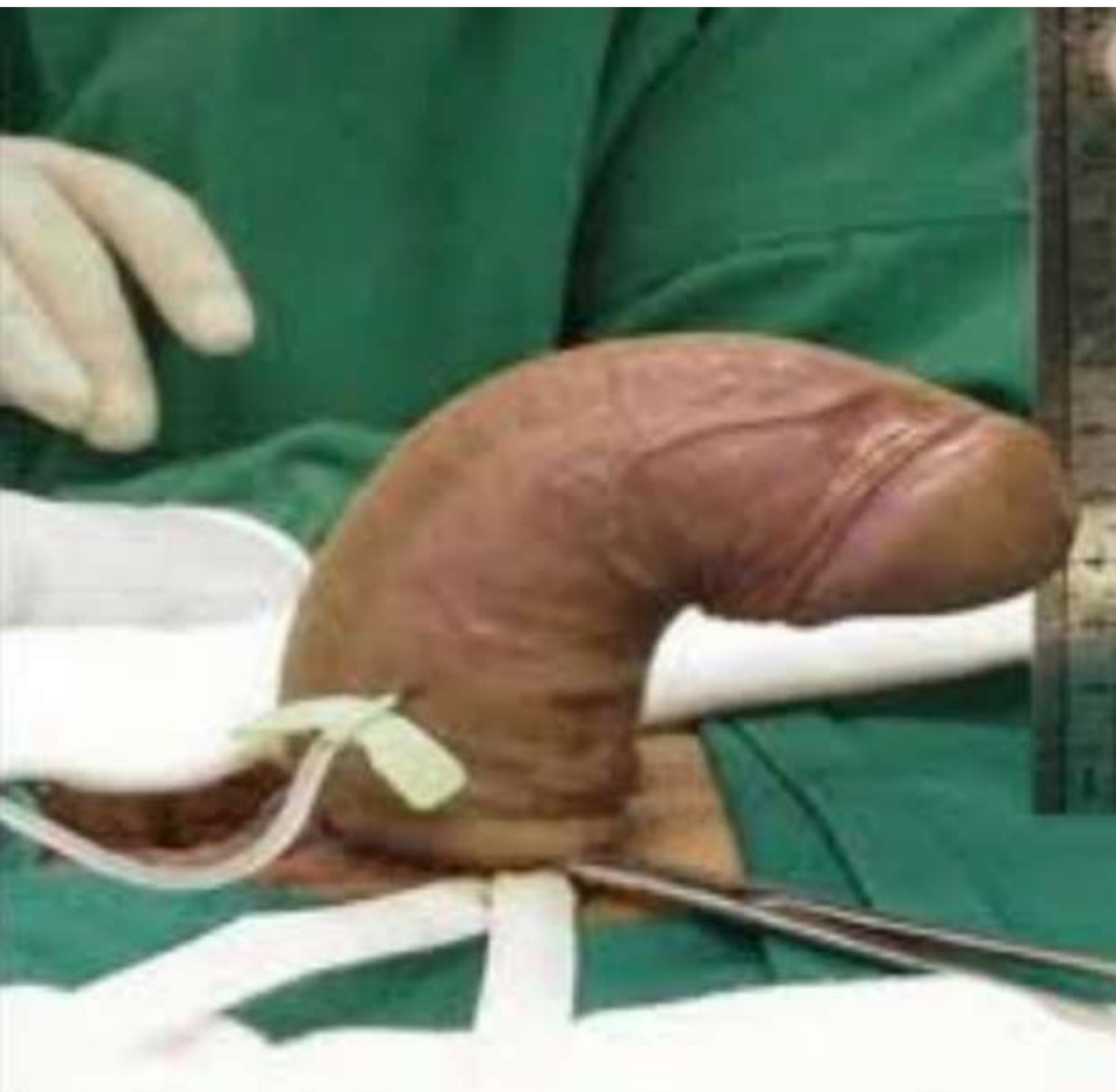

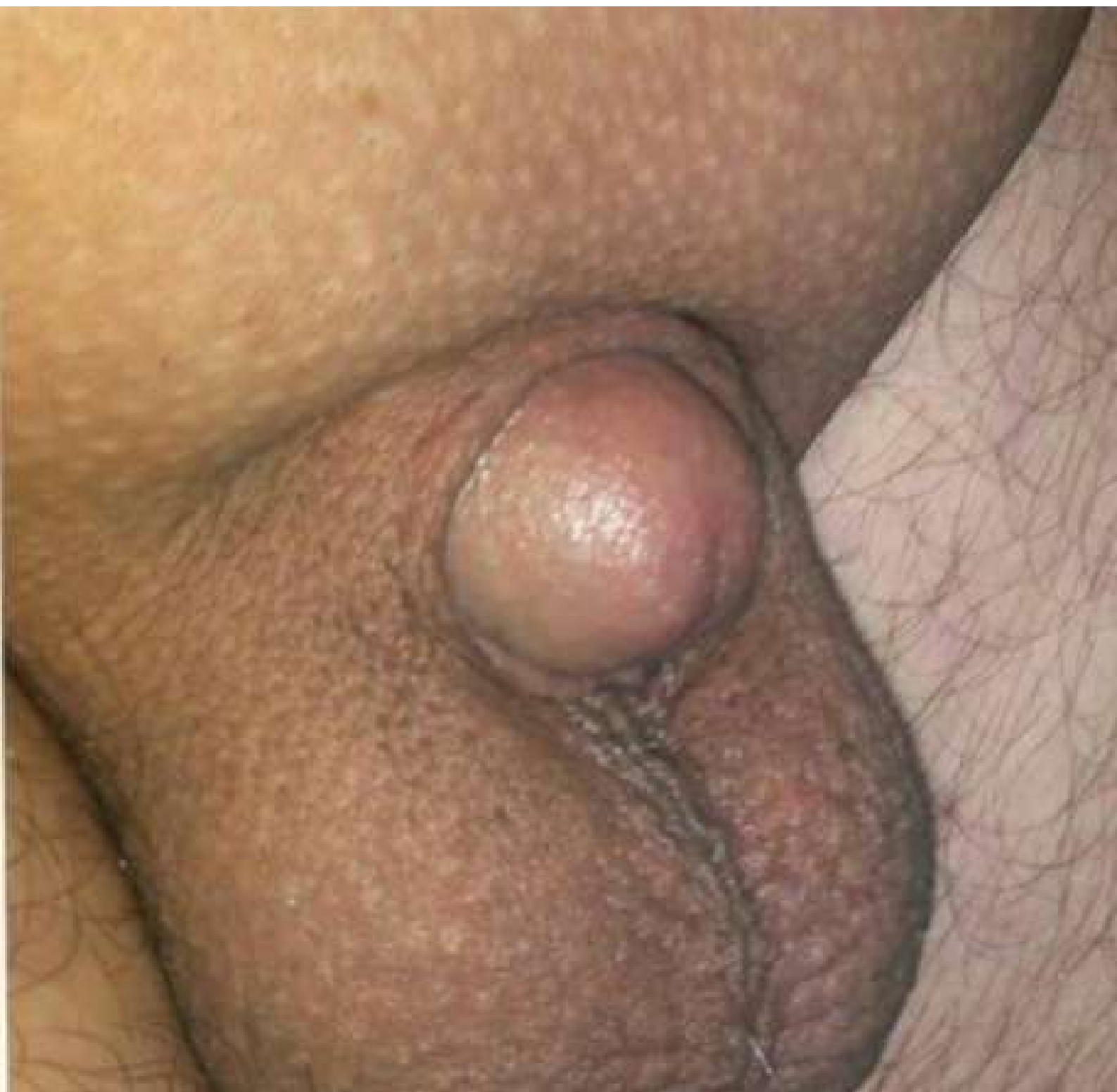

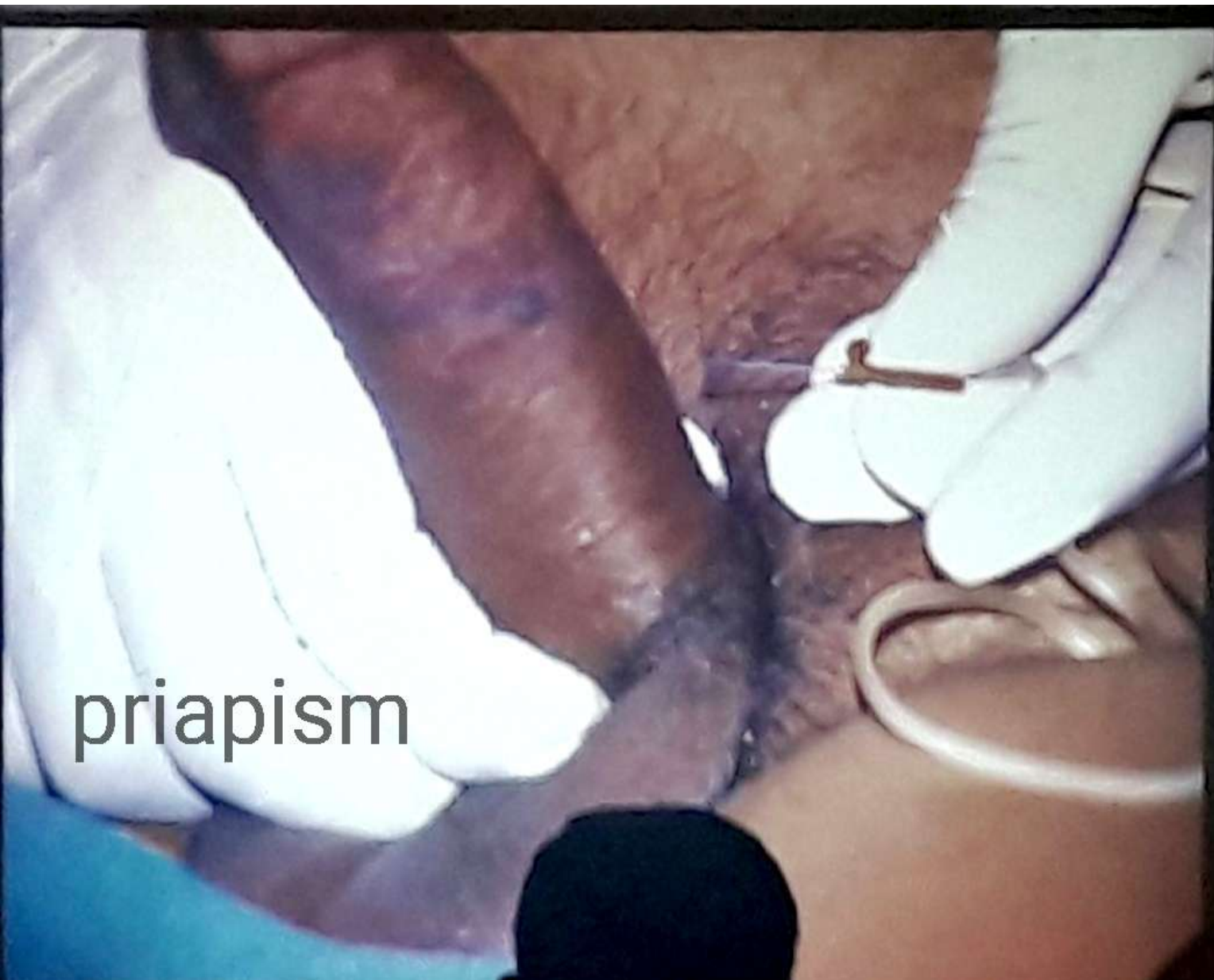

priapism

priapism



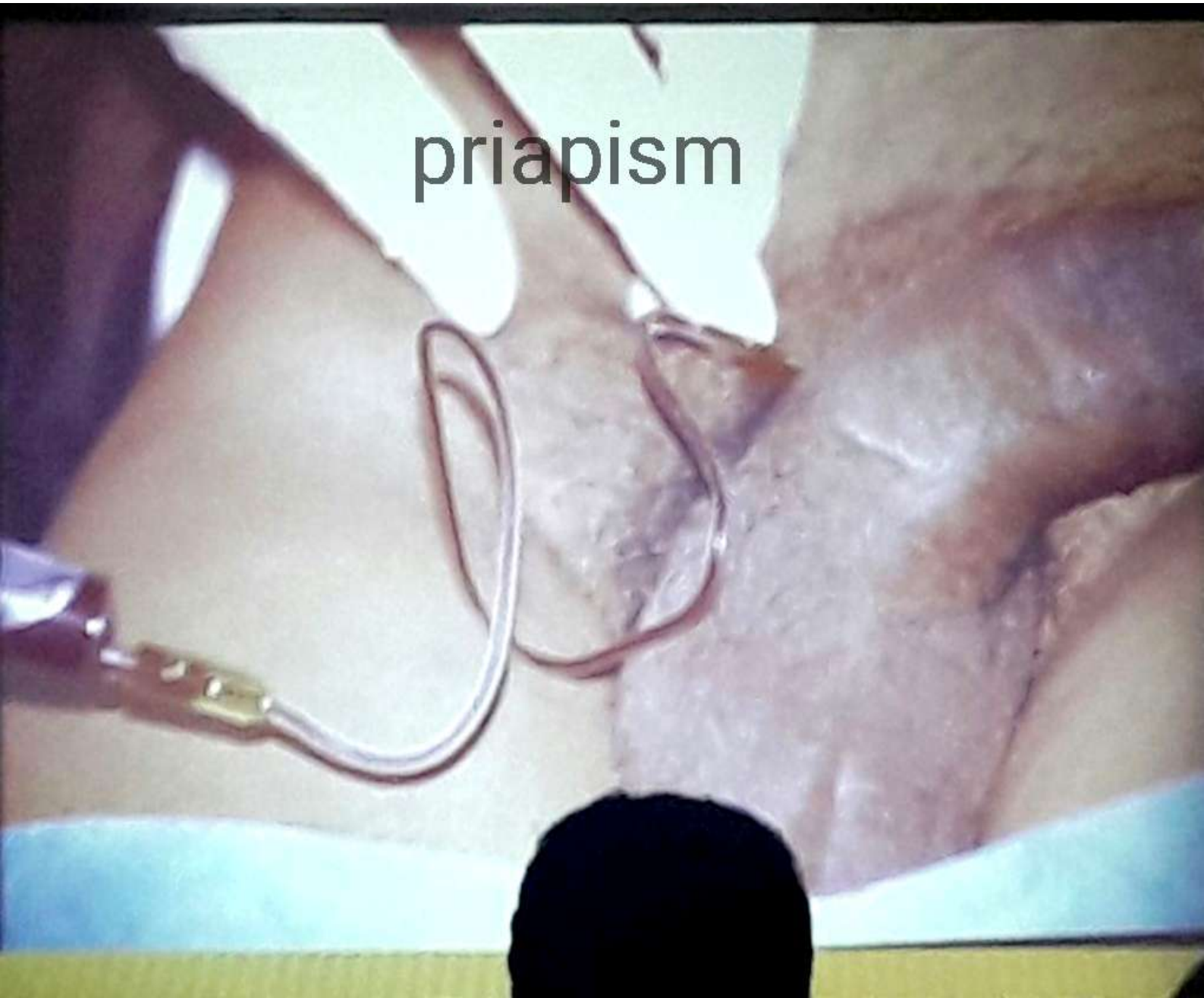

This patient has history of violent intercourse, during which he had severe pain with sudden penile flaccidity and pain. What is your diagnosis?



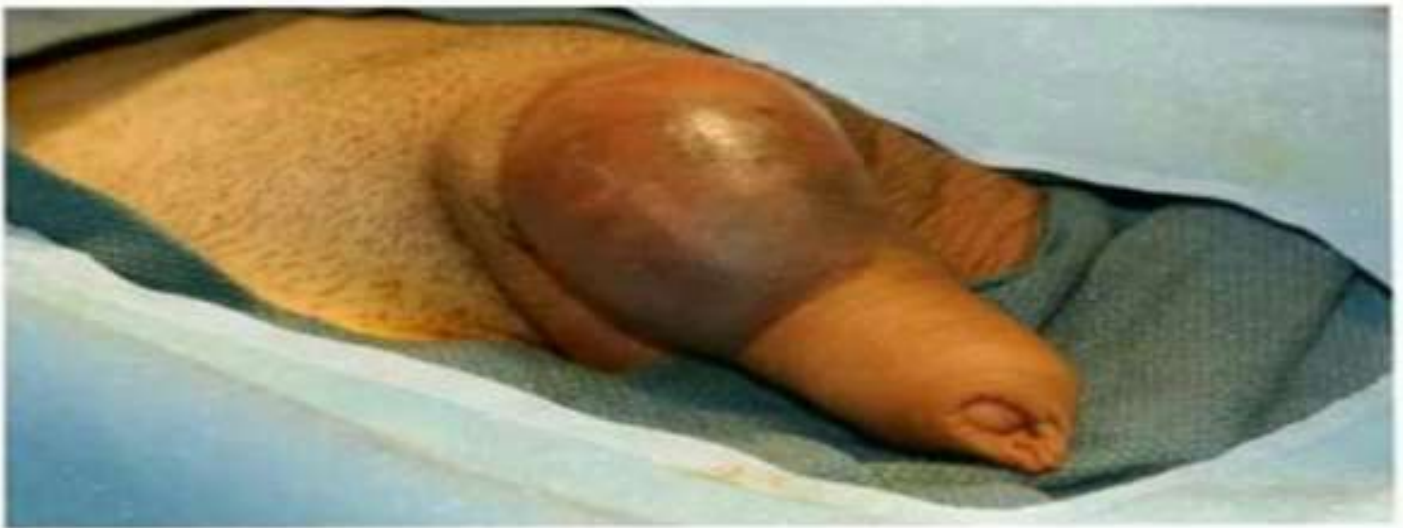

Case 4

fracture
penis





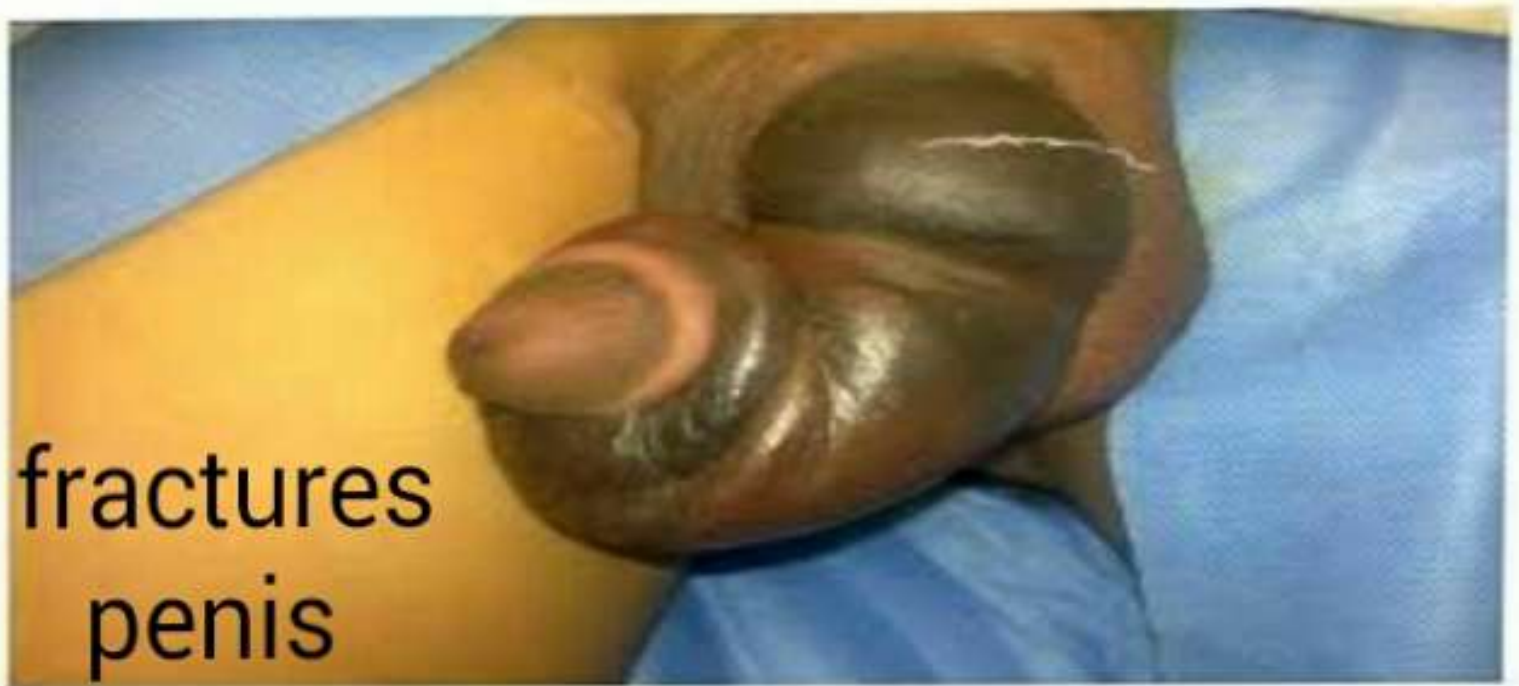

fractures
penis



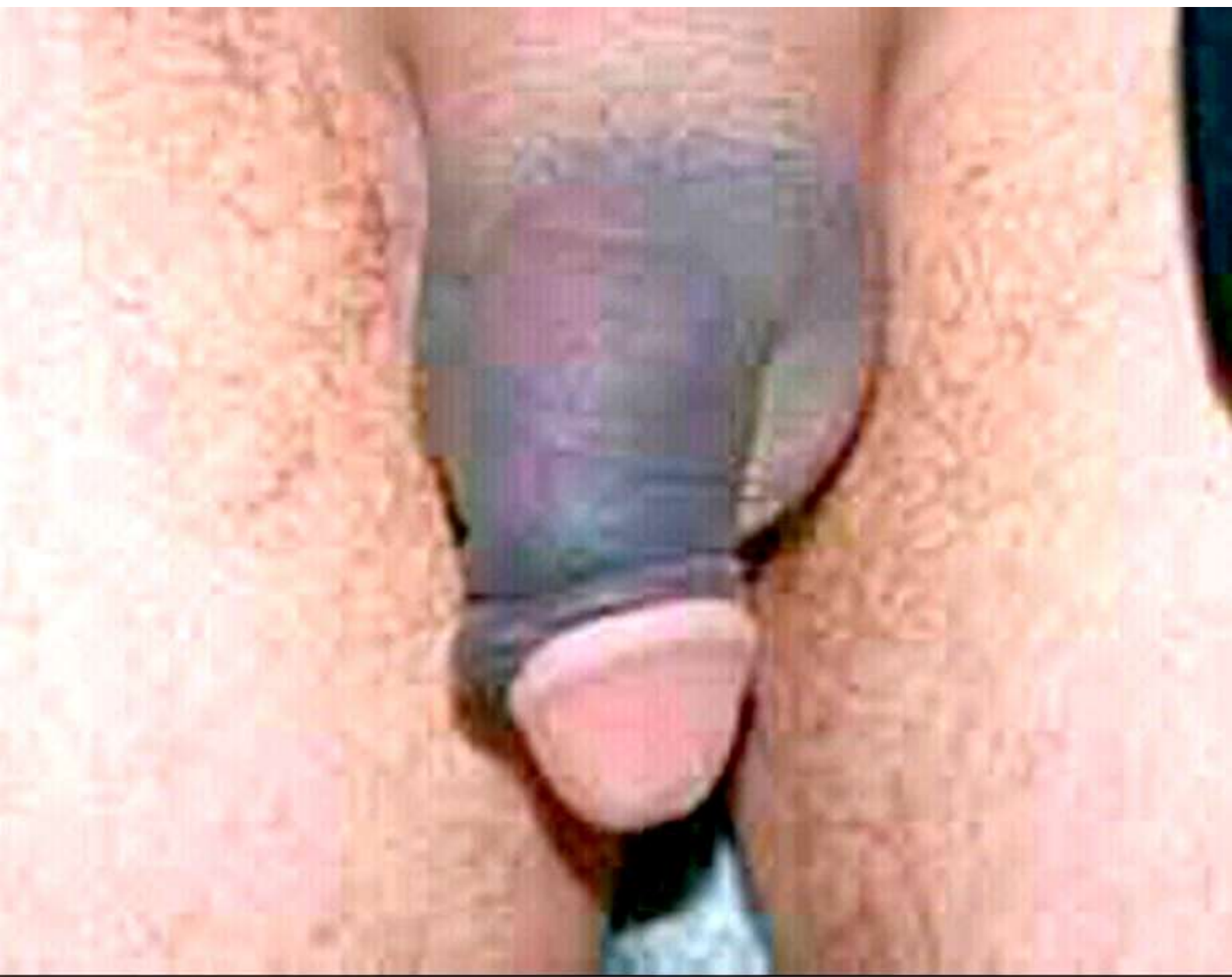

Case 6

This young male had sudden onset of severe testicular pain during sleeping:

A-What is the differential diagnosis?

B-What is the test you recommend for diagnosis?

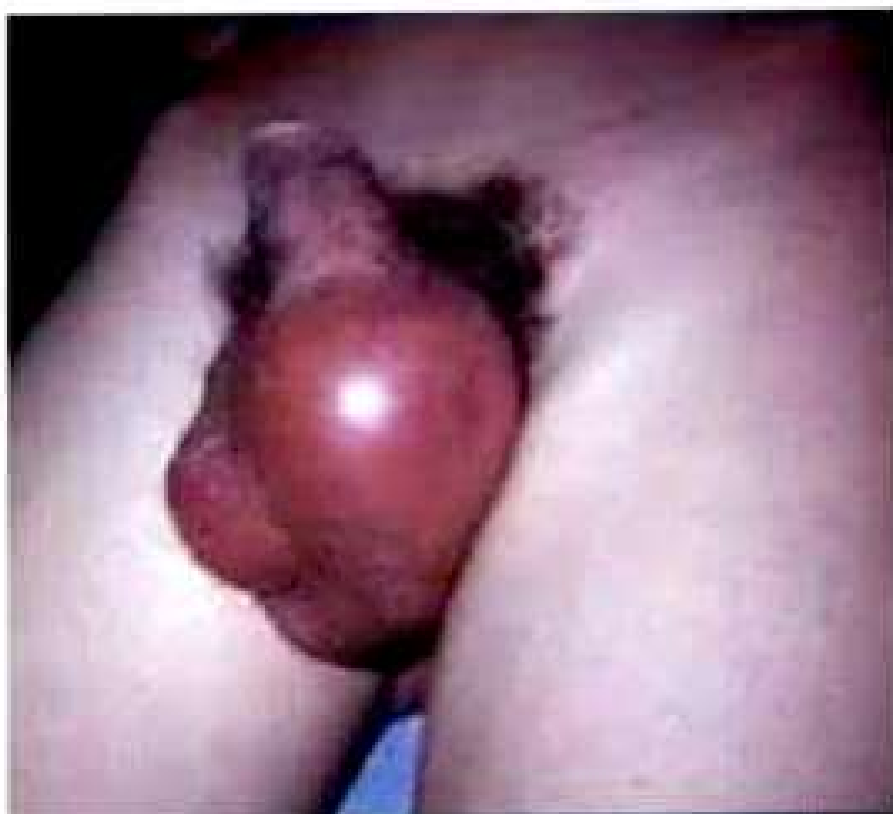

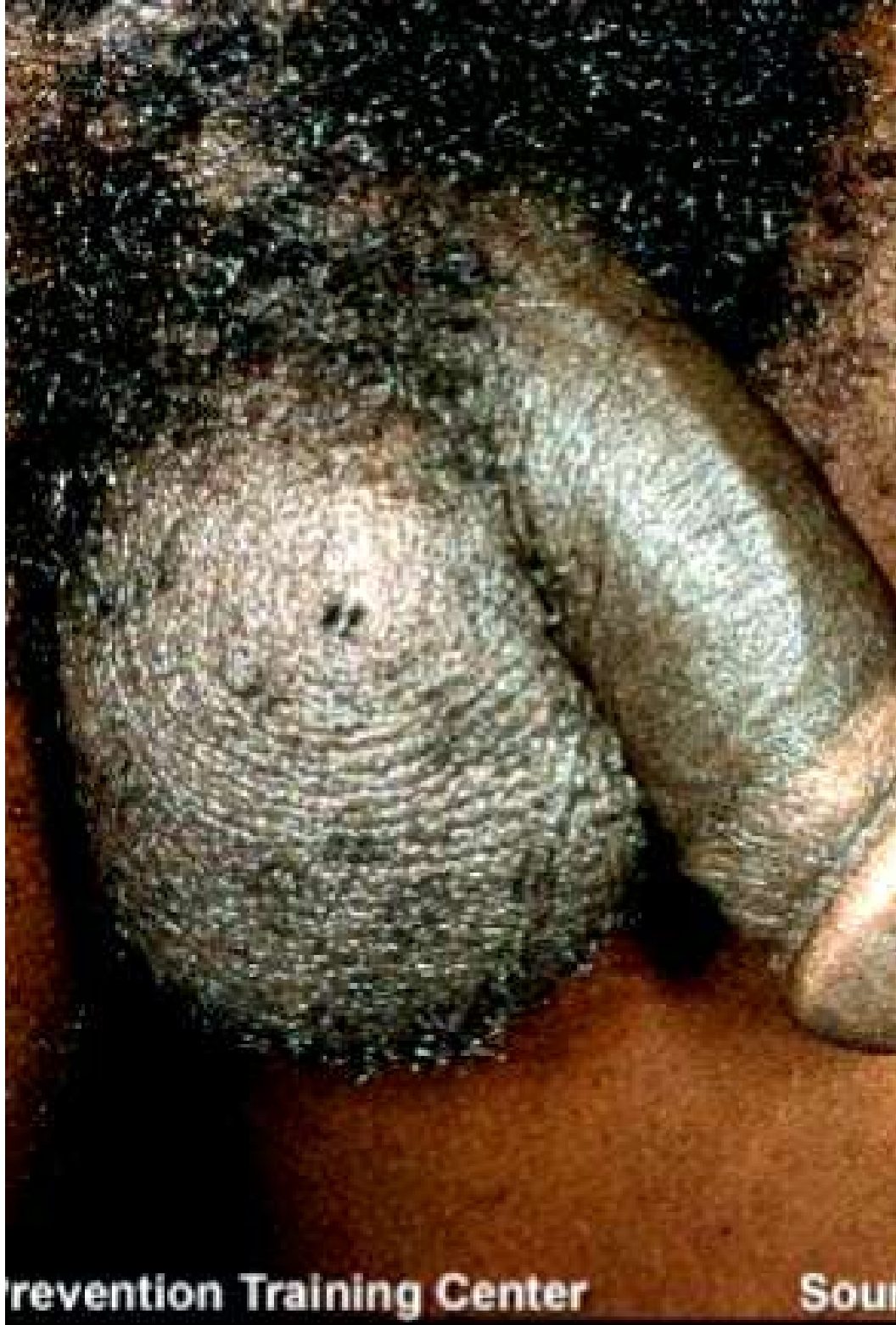

Prevention Training Center

Source

is



Scrotal Swelling Presentations



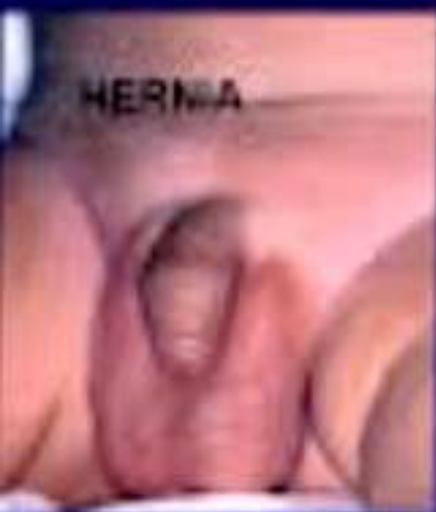

HERNIA



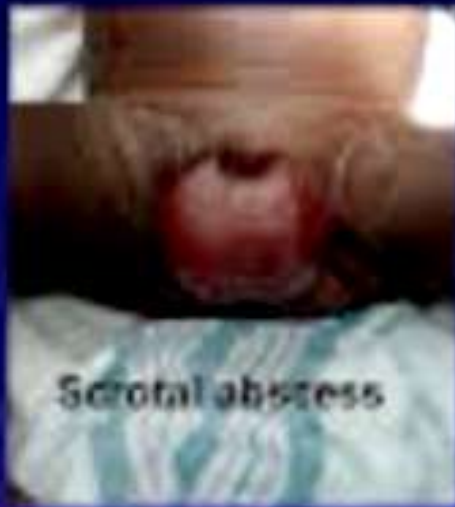

Scrotal abscess



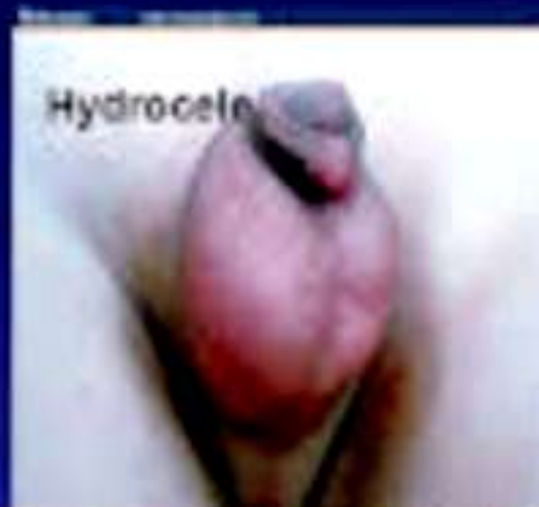

Hydrocele



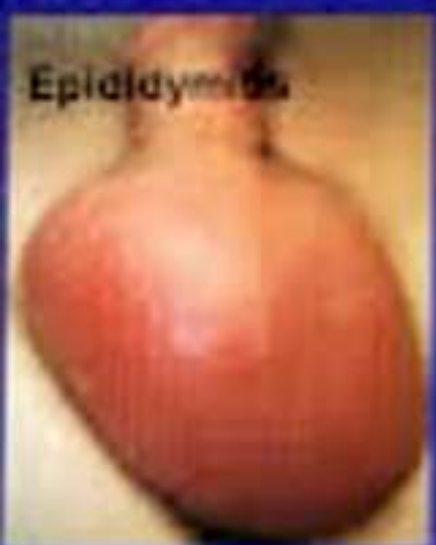

Epididymitis

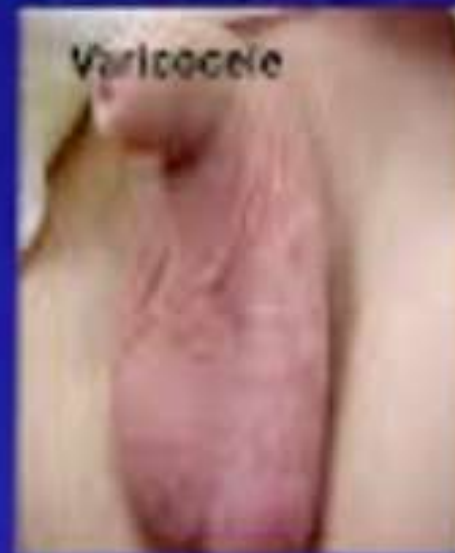

Varicocele



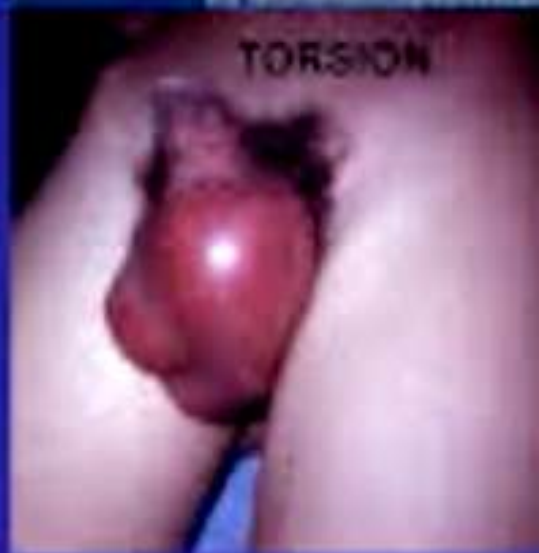

TORSION

Infertility

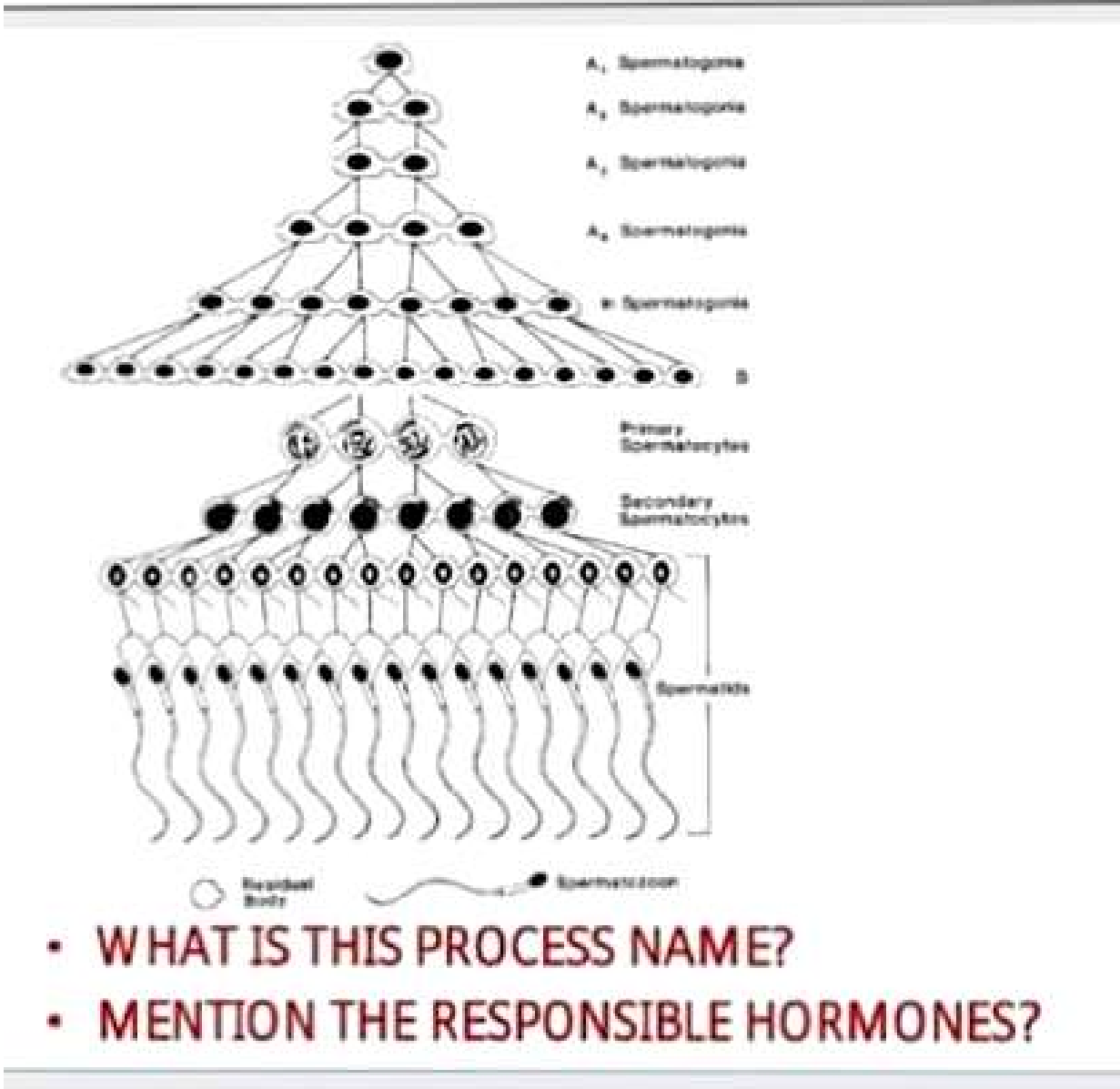

- WHAT IS THIS PROCESS NAME?
- MENTION THE RESPONSIBLE HORMONES?

Case 13



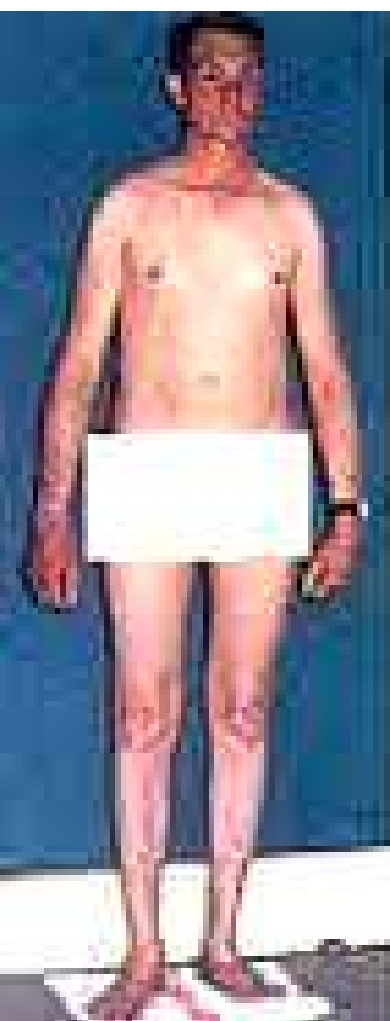

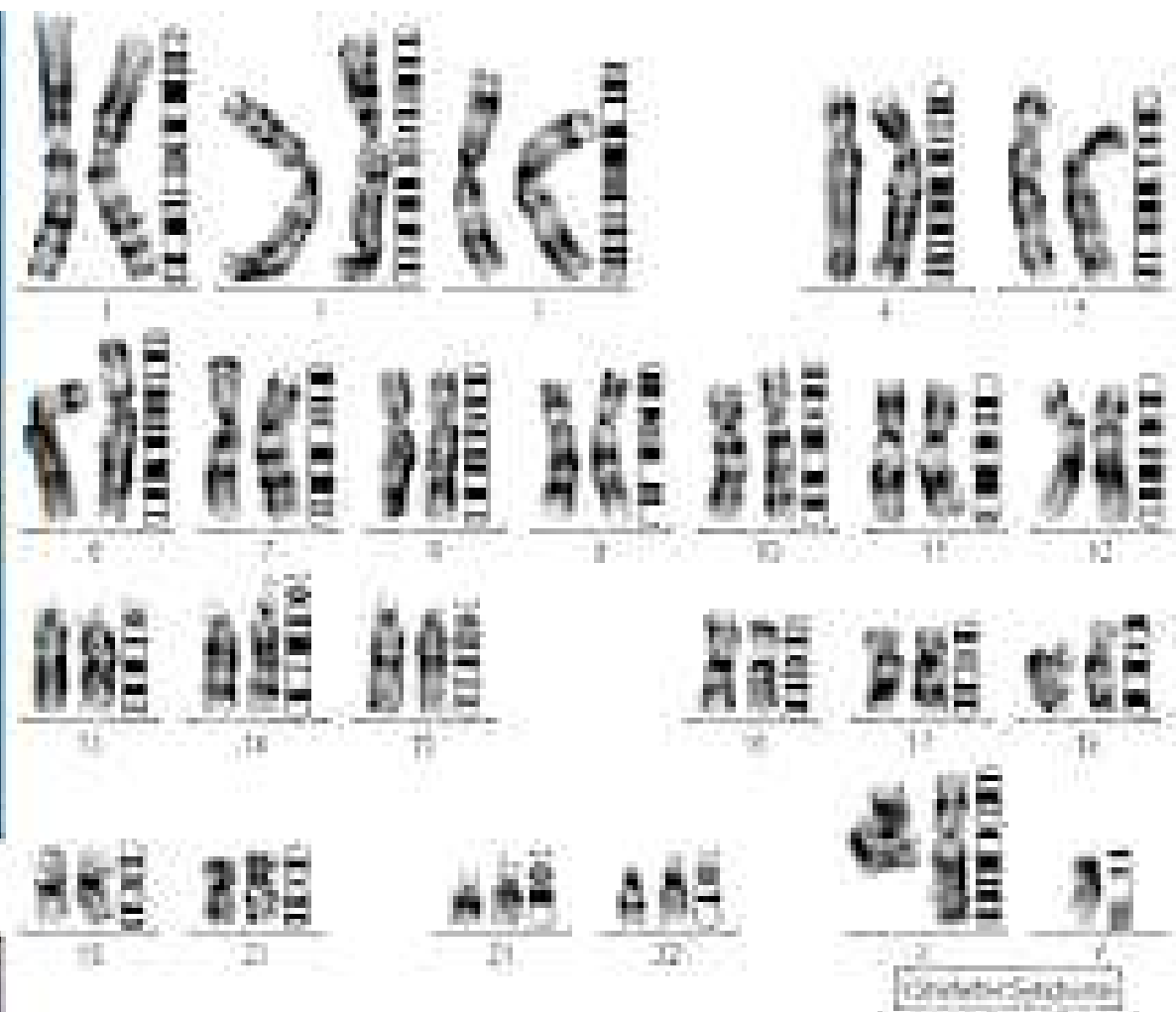

What is the diagnosis?





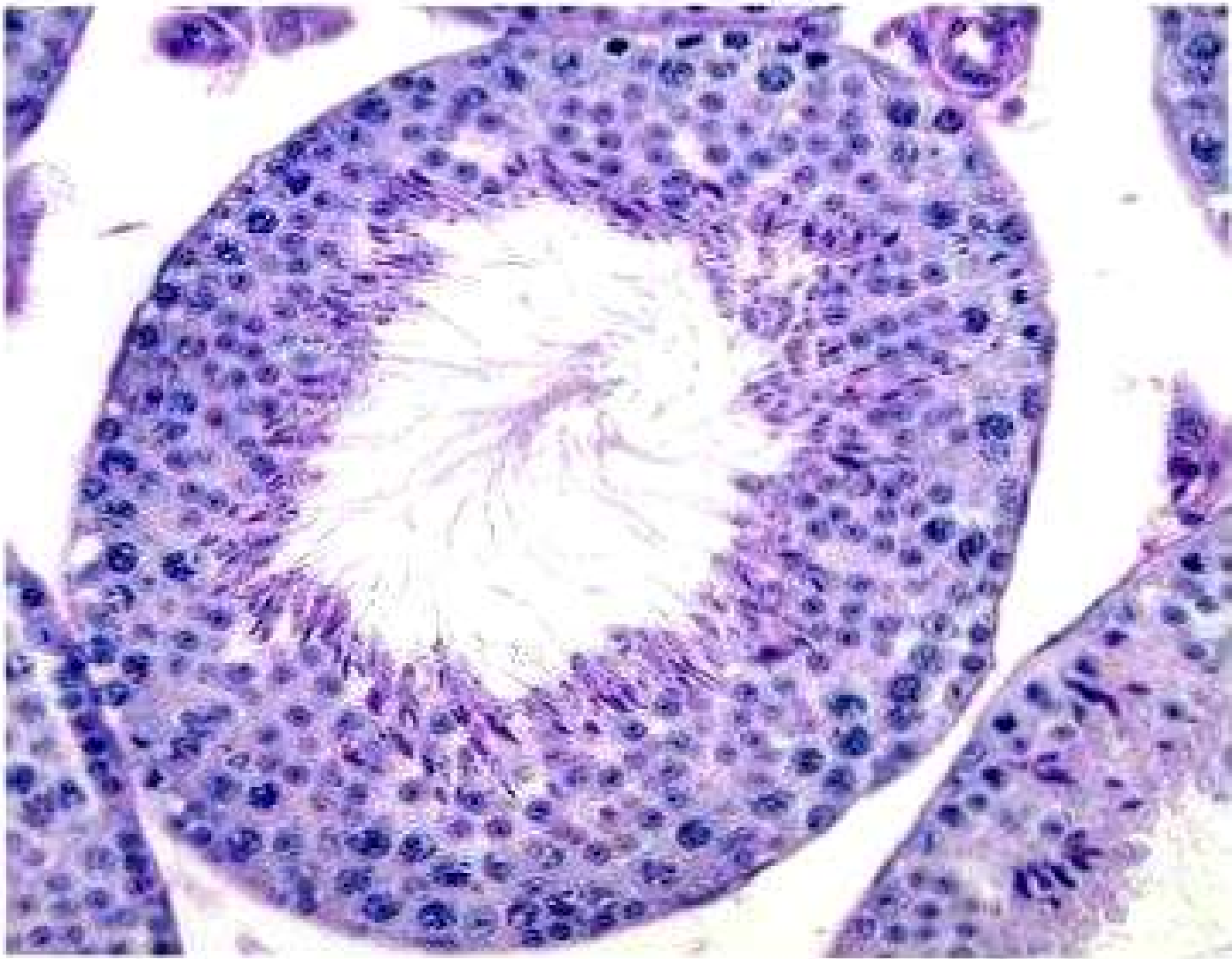

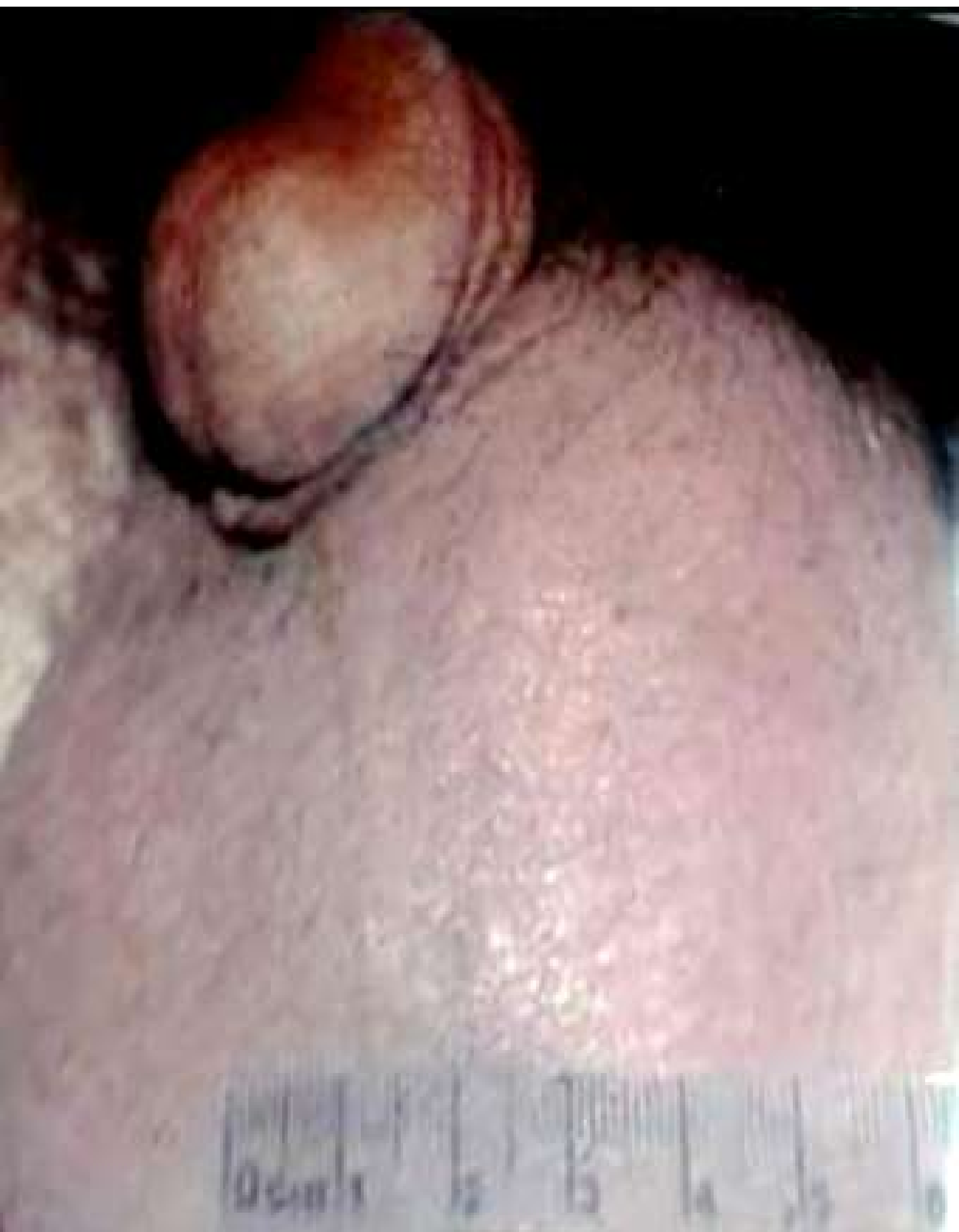

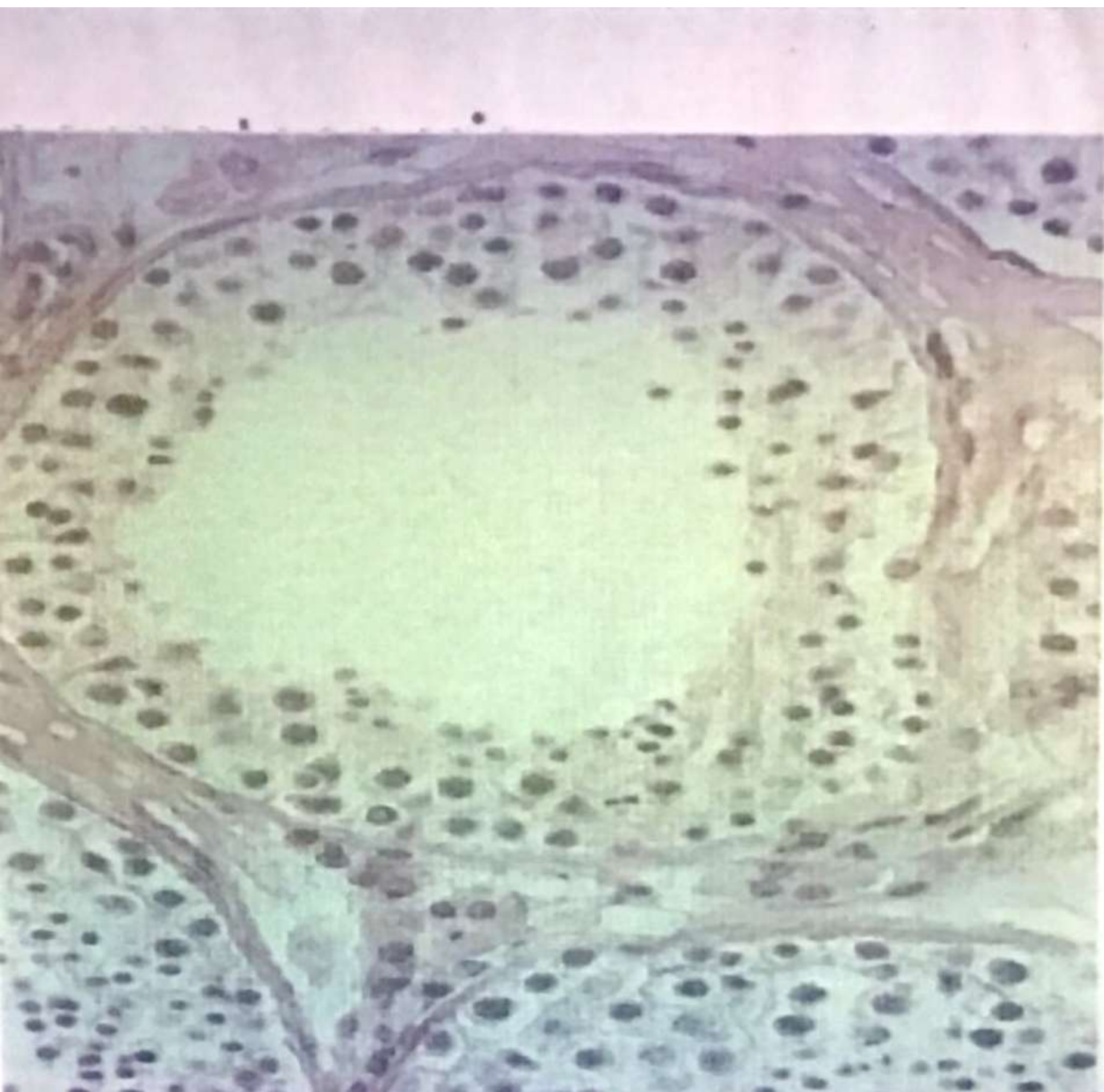

www.google.com.eg/search?q=

20

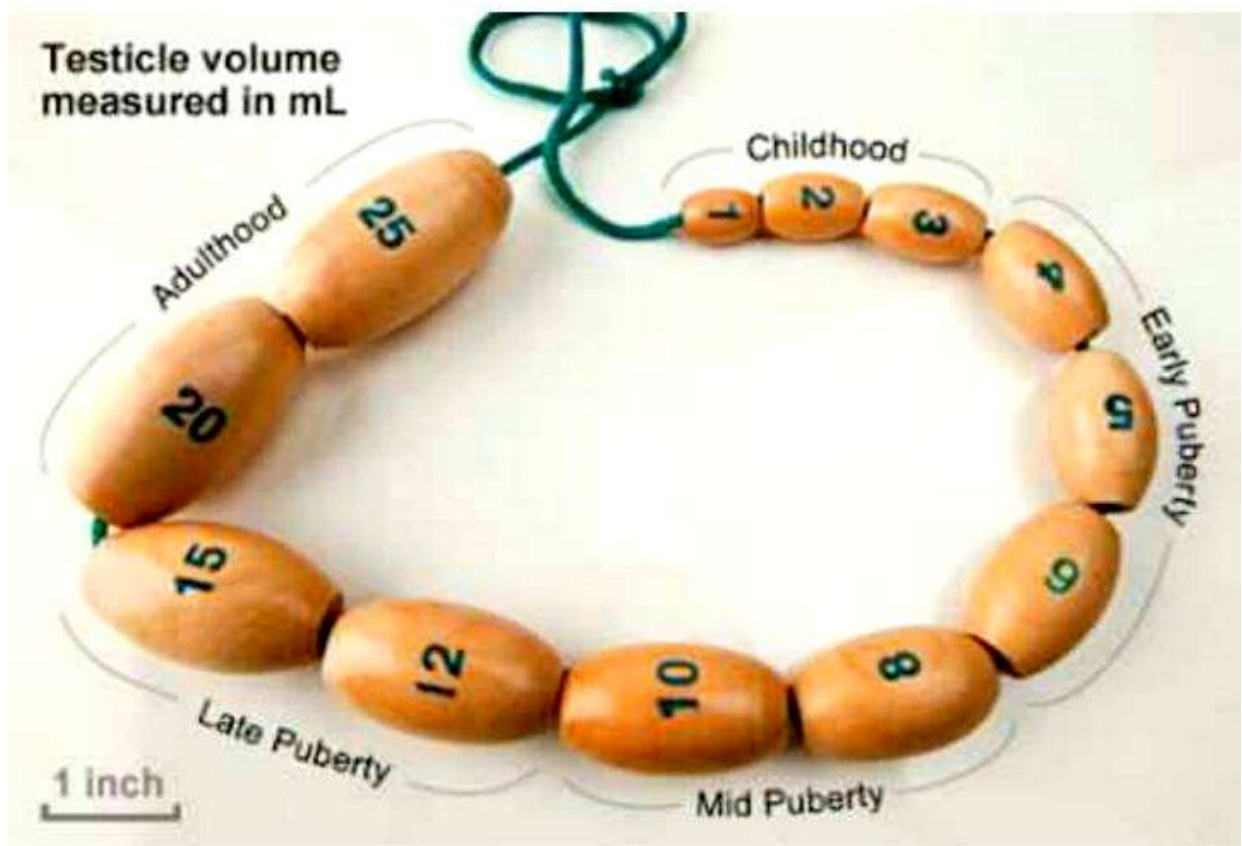

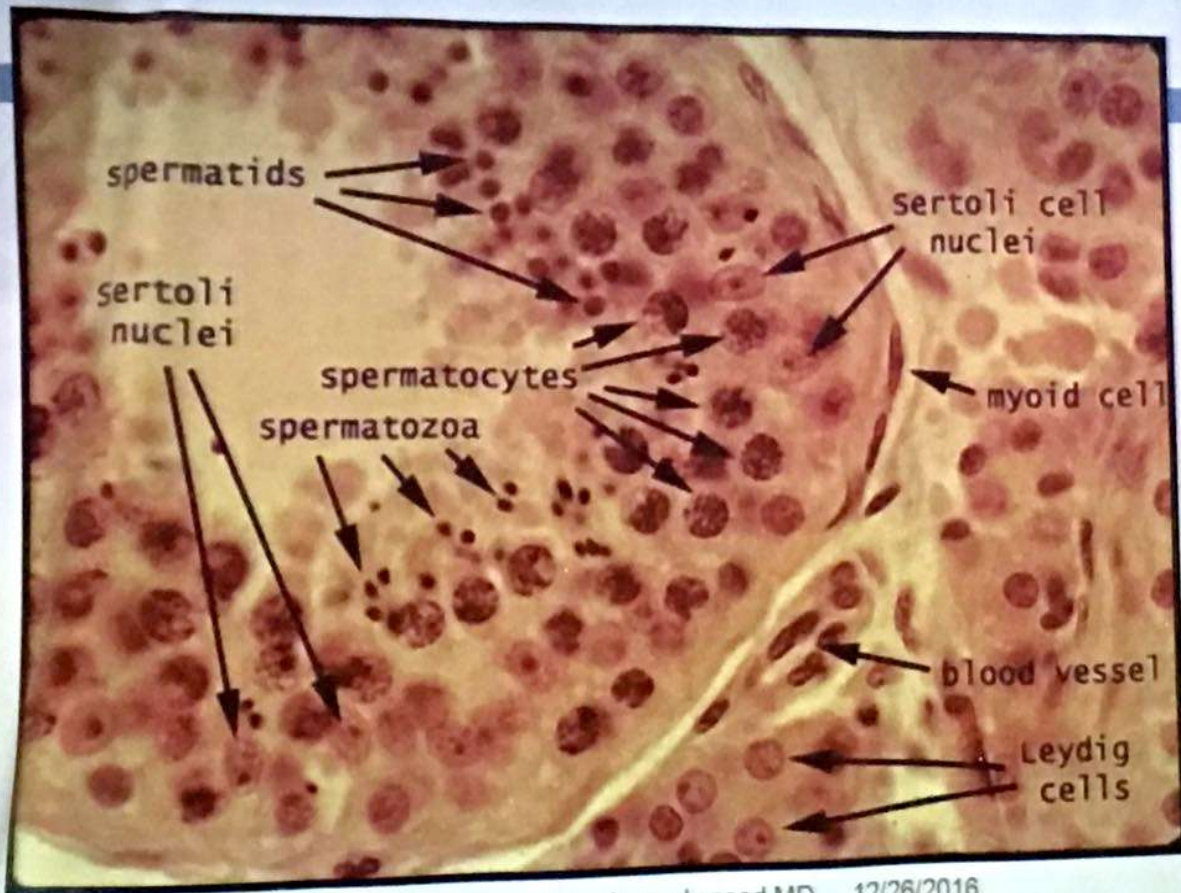

Dr. mohamed saeed MD 12/26/2016



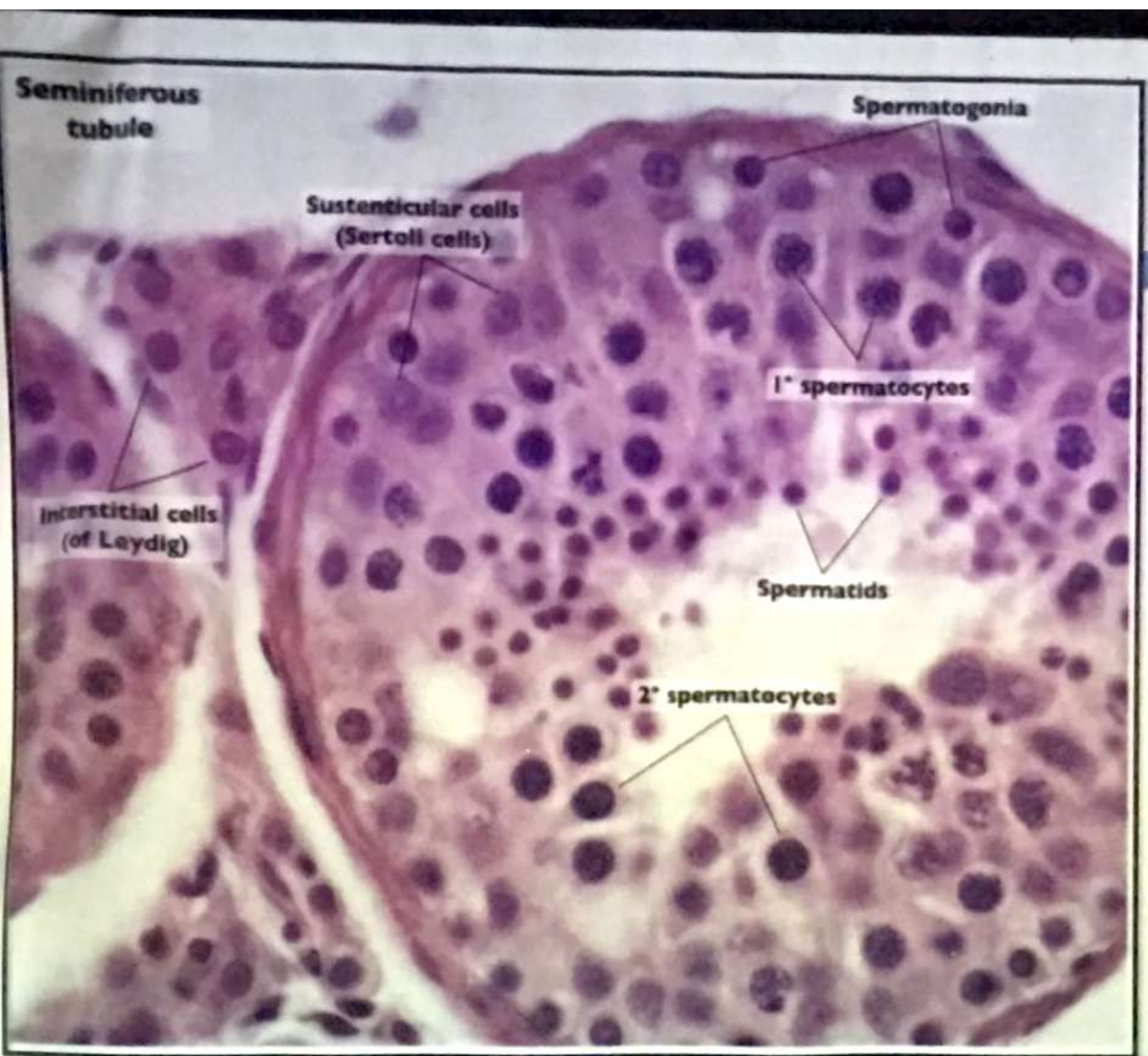

Dr. mohamed saeed MD 12/26/2016

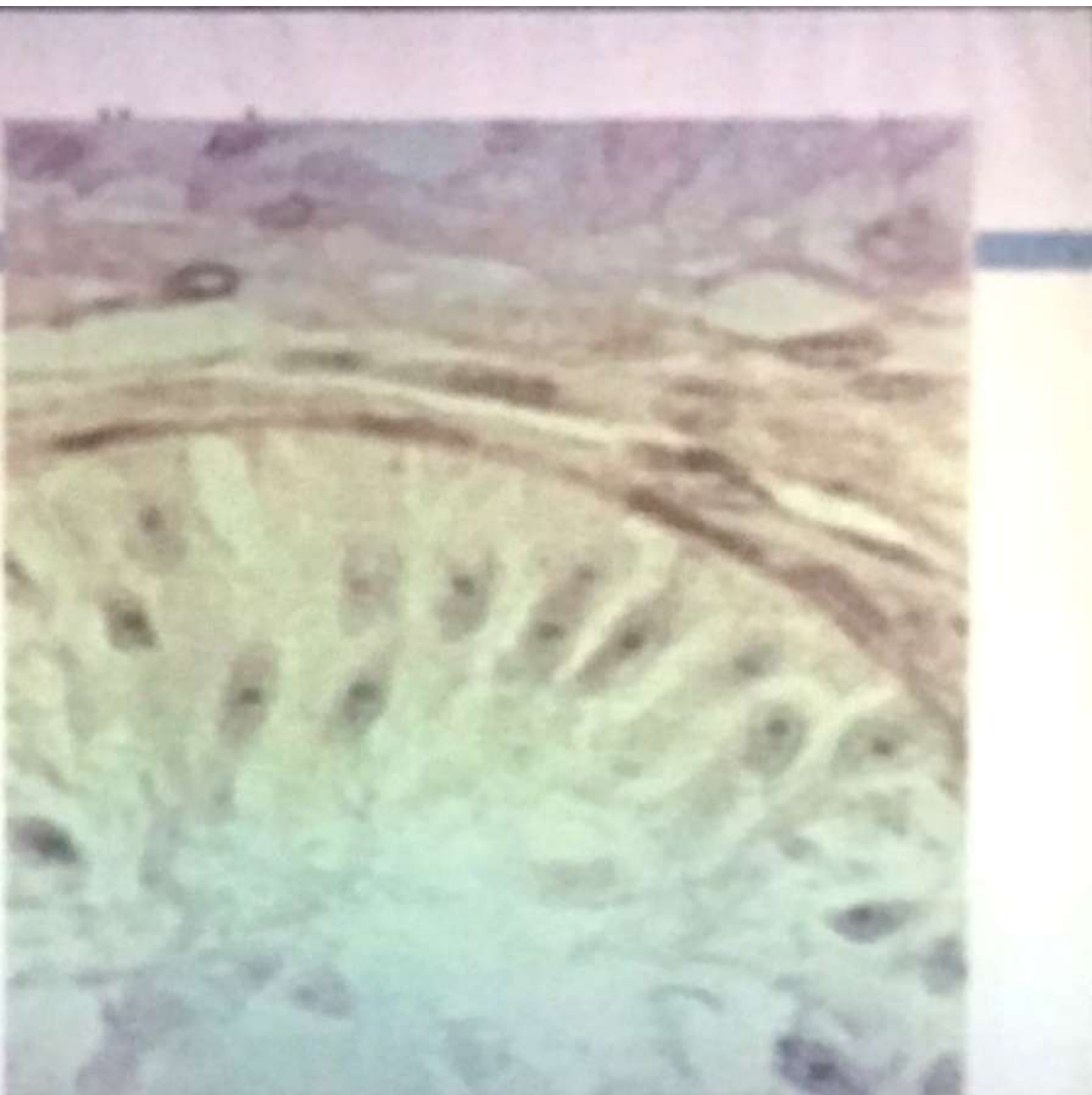

Sertoli cell only

Syndrome

SCO syndrome

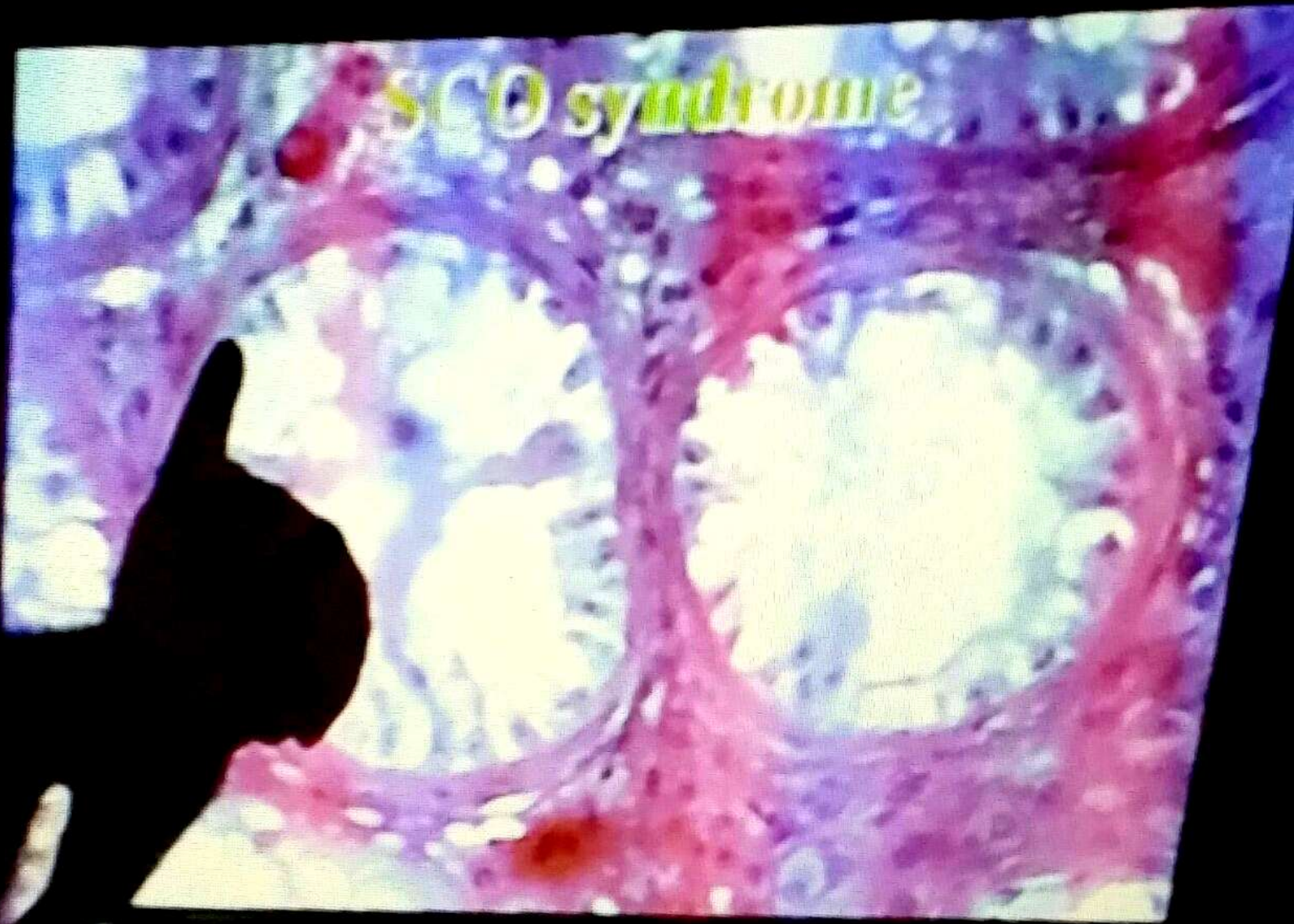

From: P. K. S. 11. 11. 11

Spermatogenic arrest



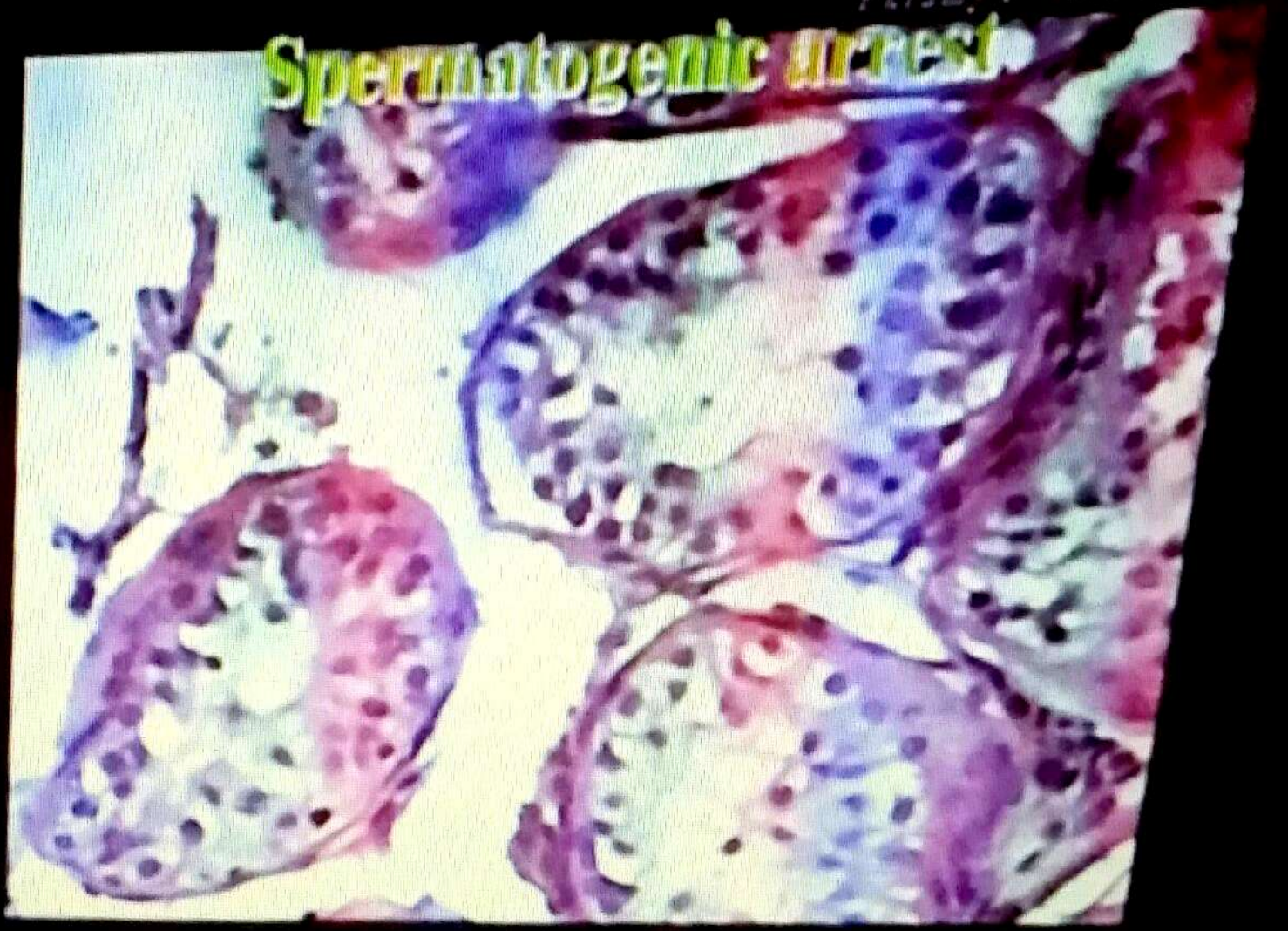

Normal spermatogenesis



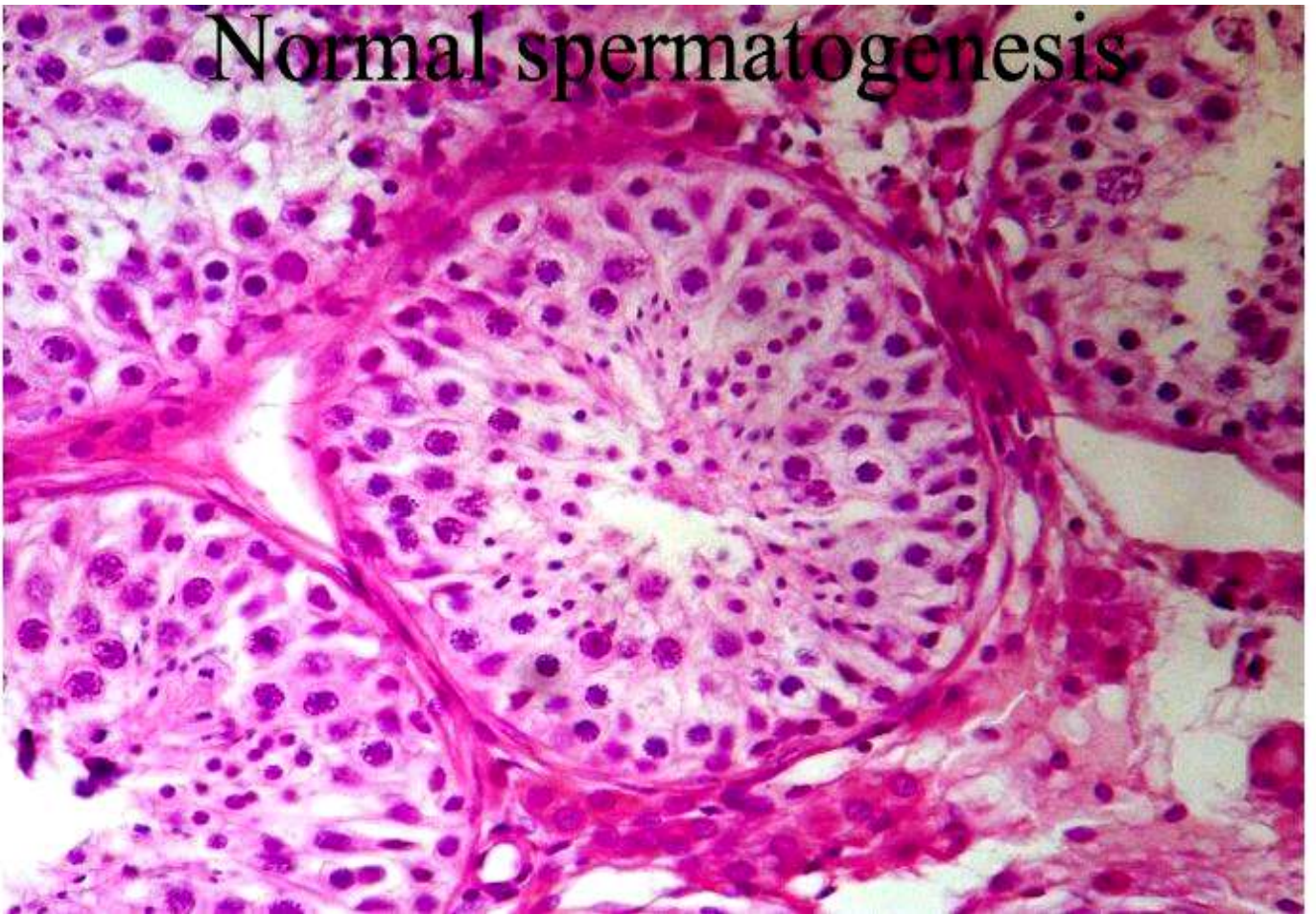

globozoospermia



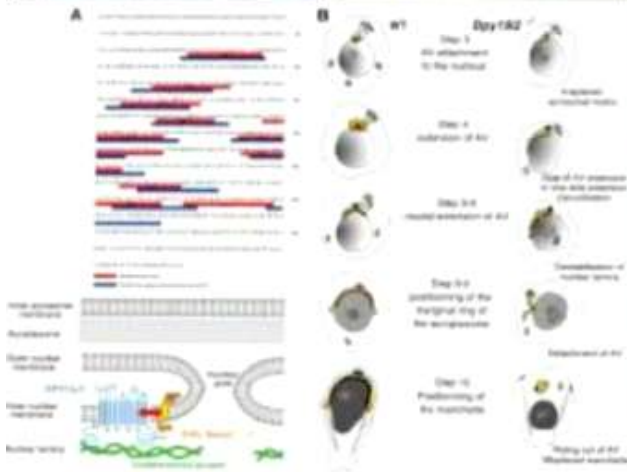

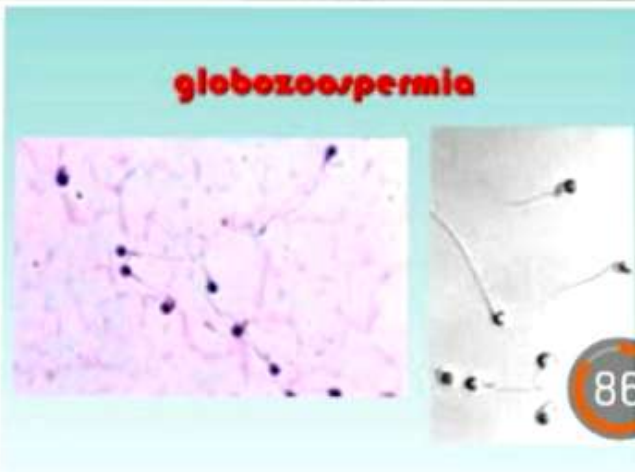

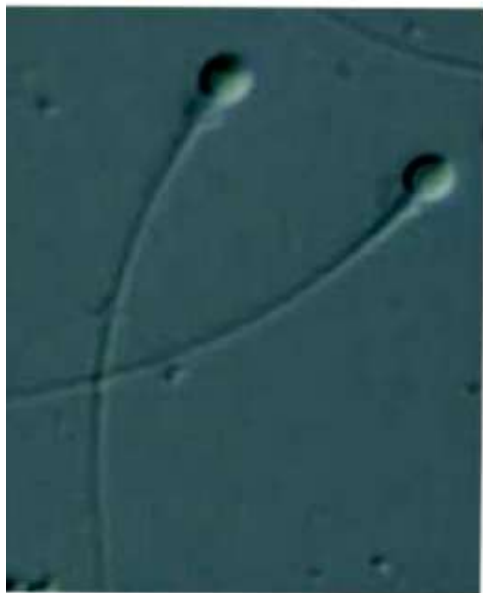

GLOBOZOOSPERMIA



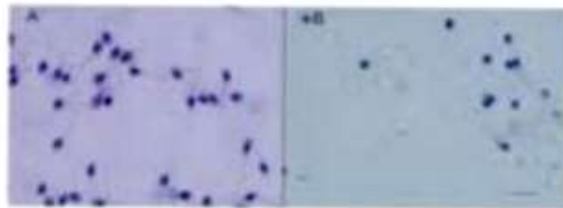

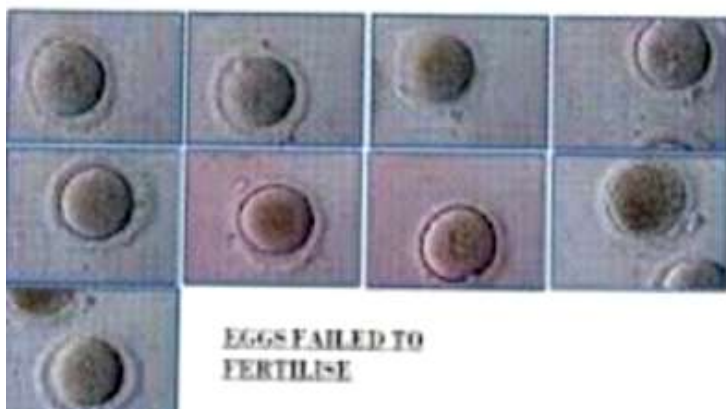

SCO syndrome





Case 9



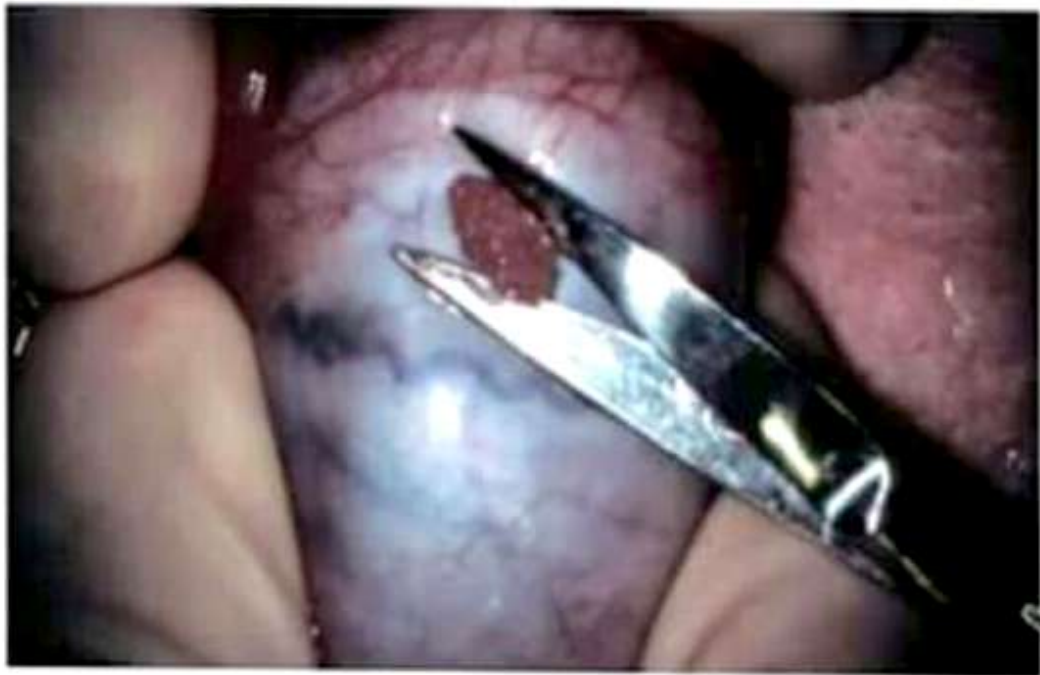

18

21/04/2015

19



glopospermi
a



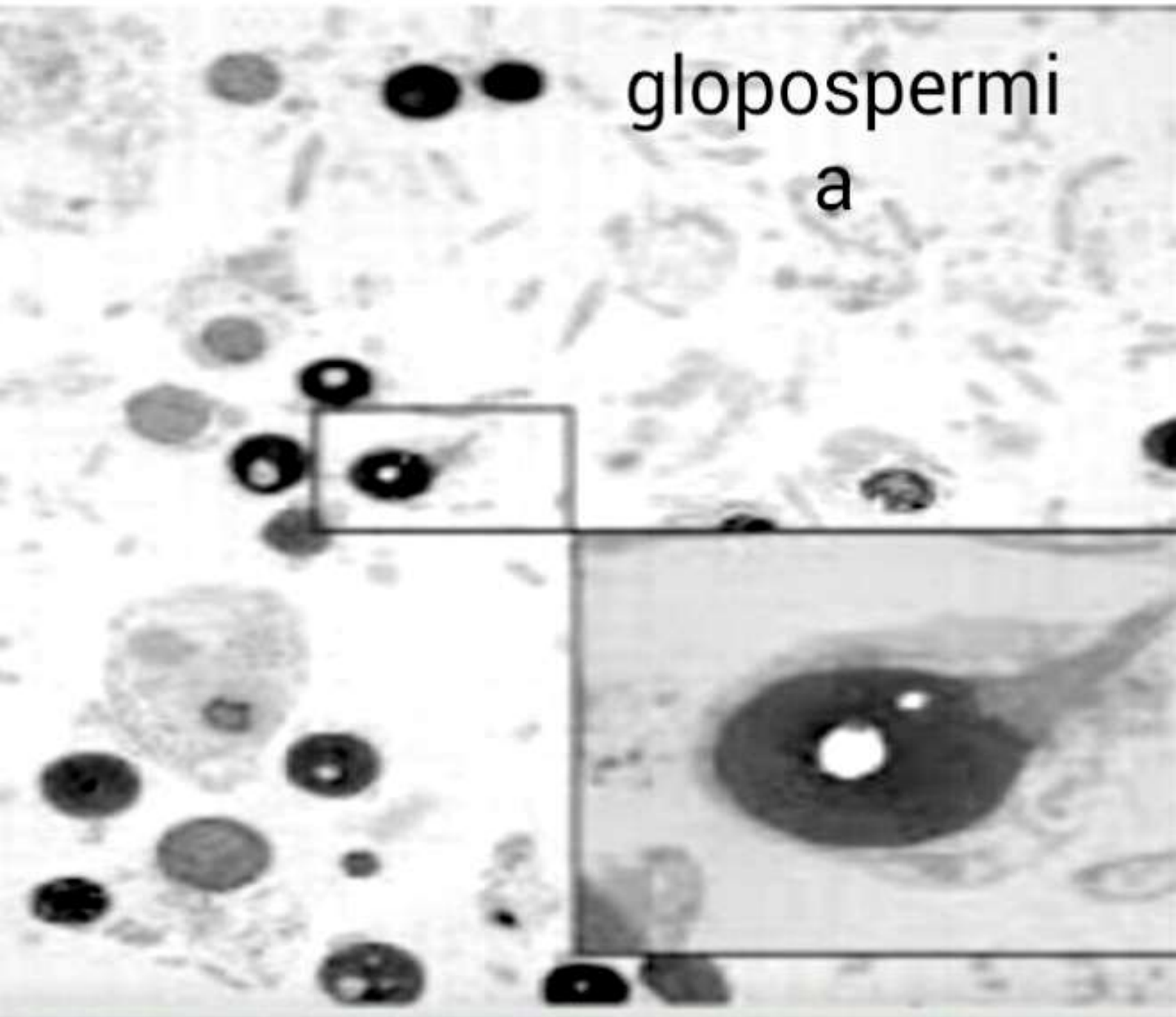

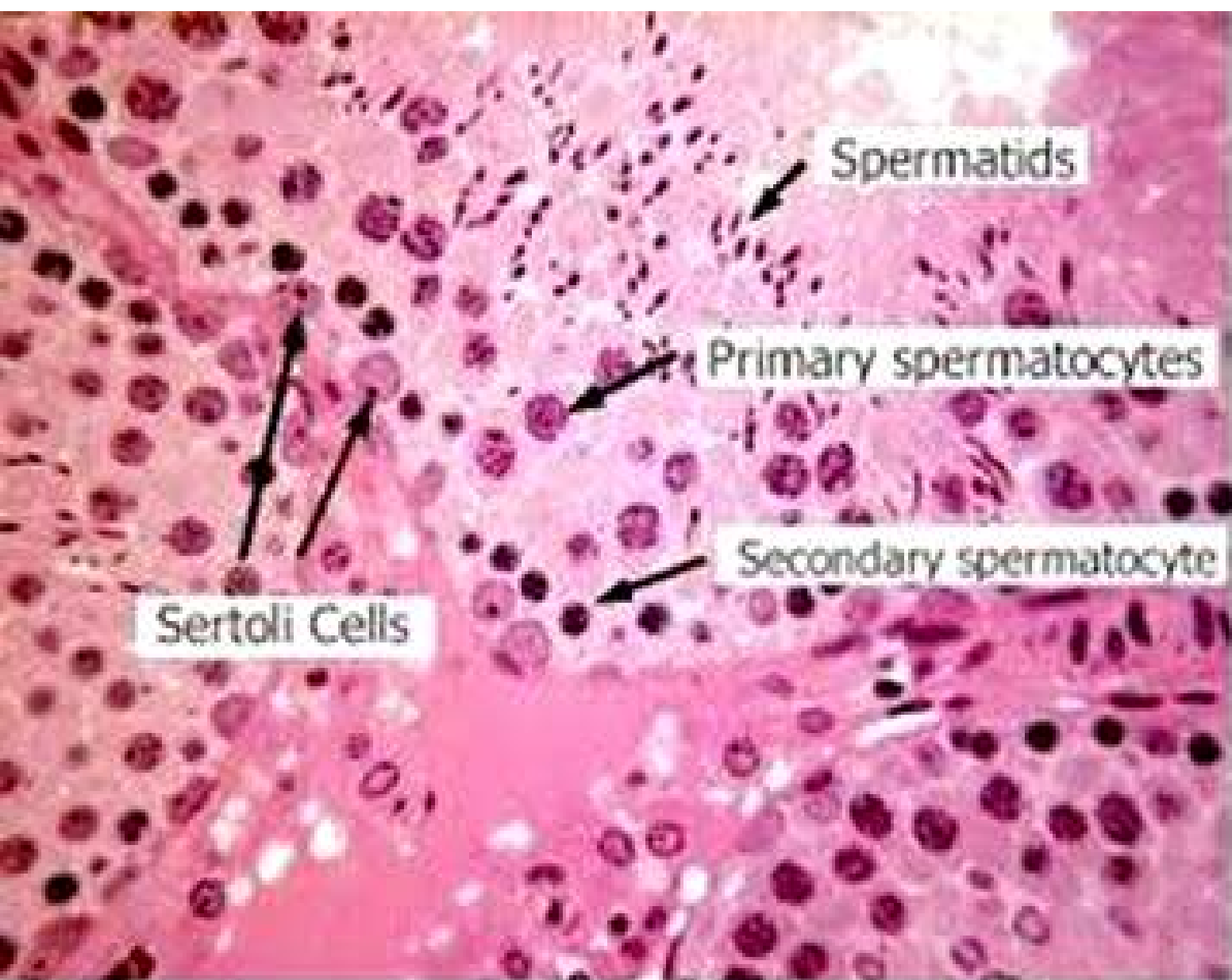

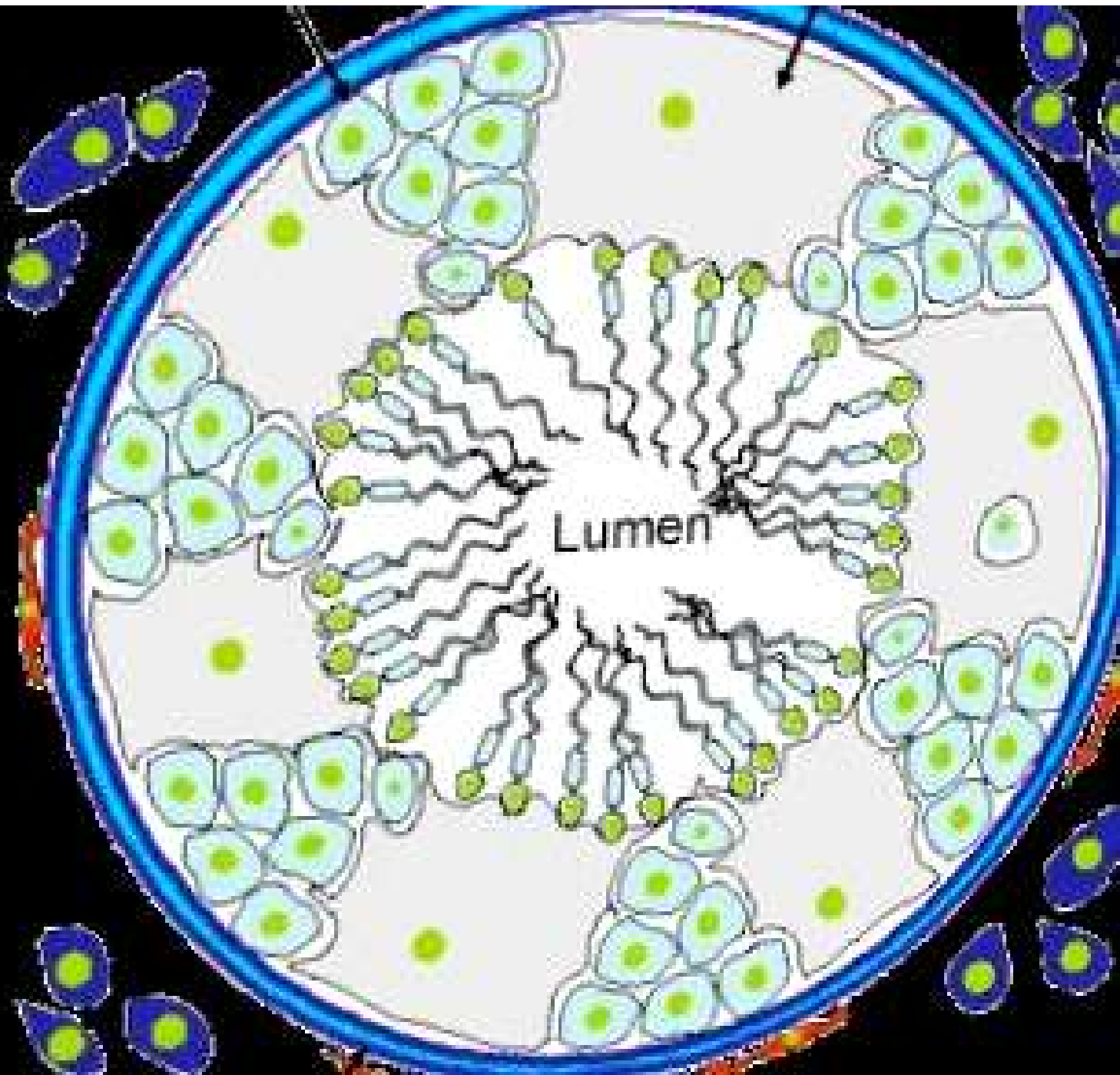

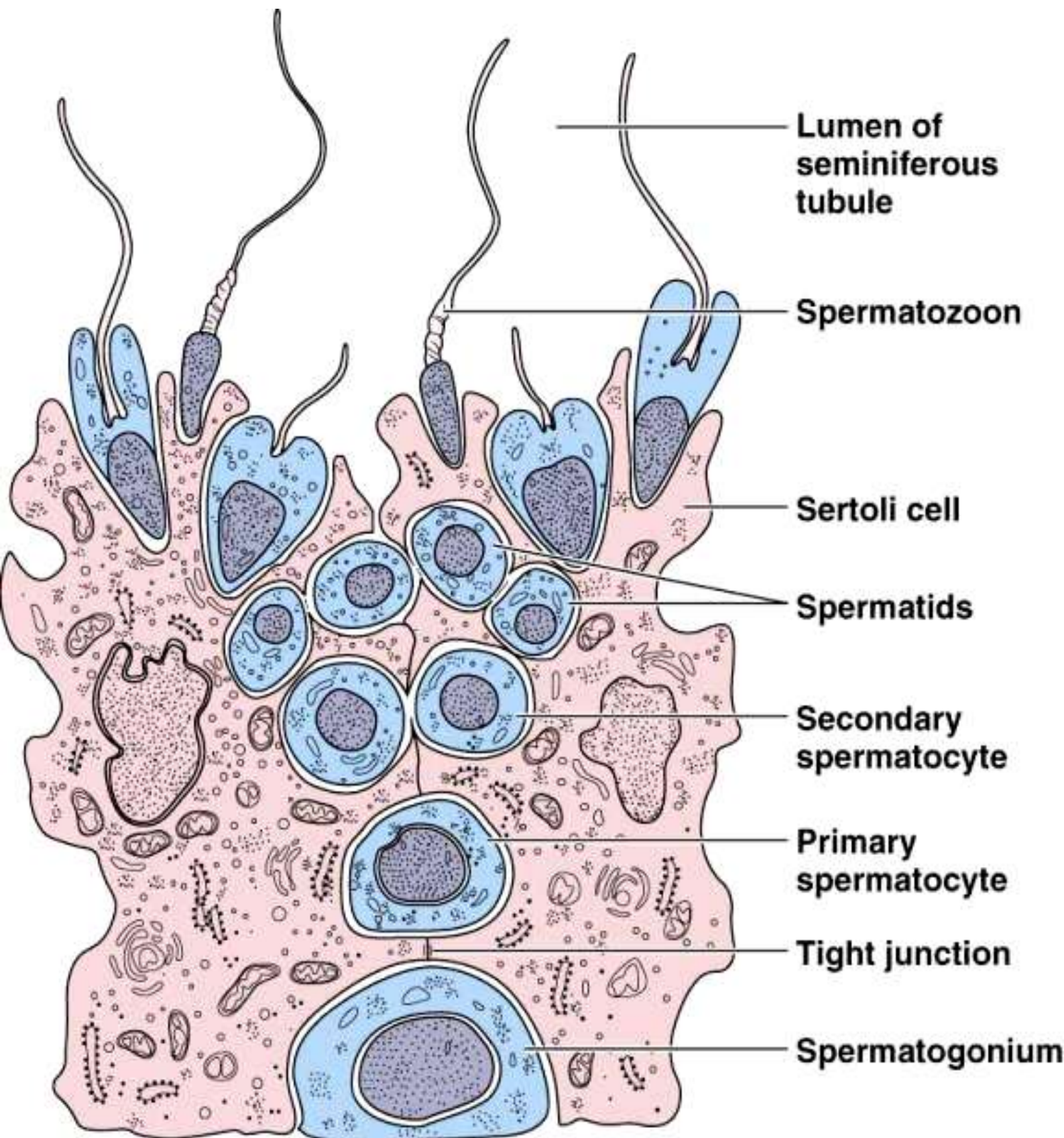

What is the diagnosis?





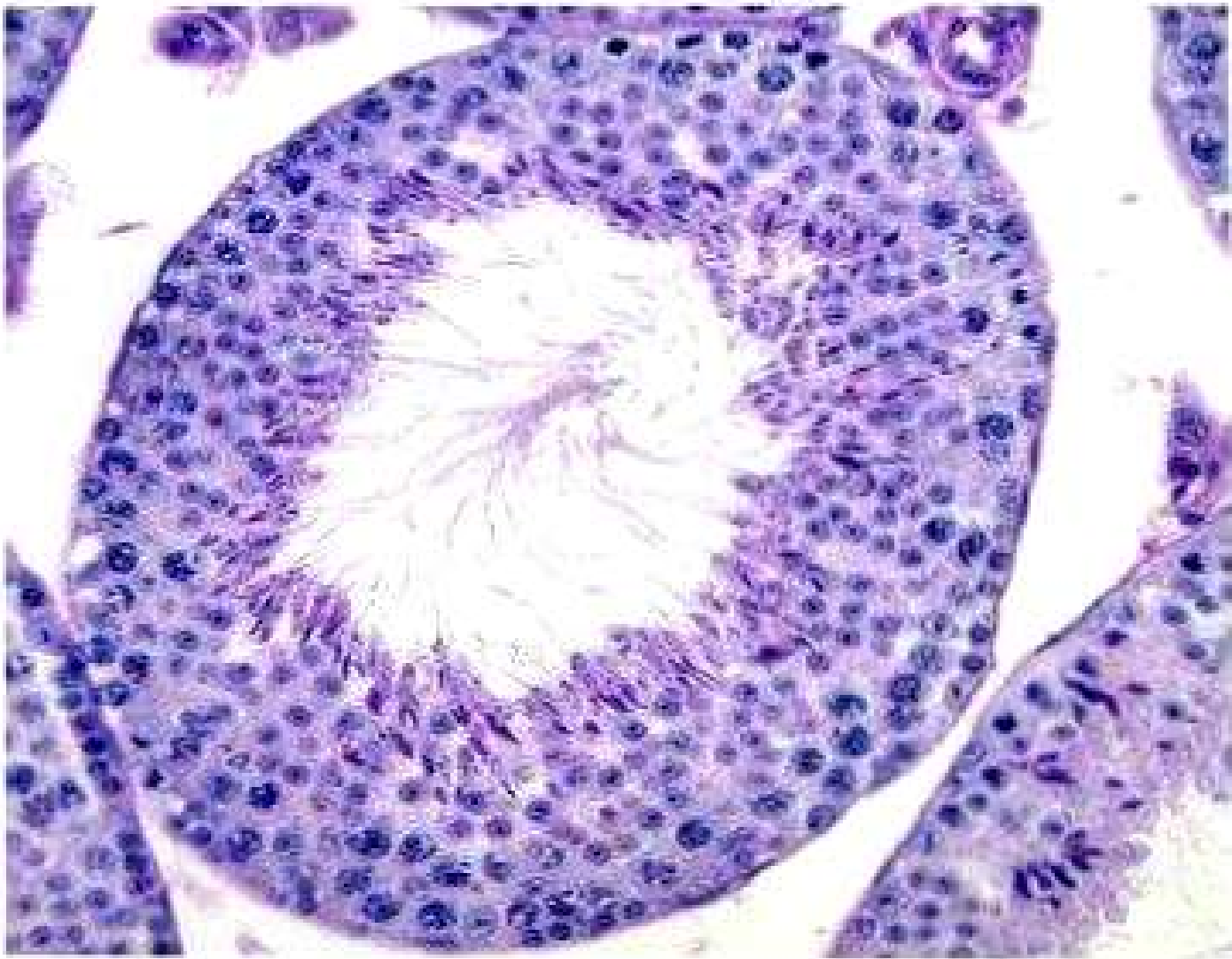

://www.google.com.eg/

3



WebPathology.com



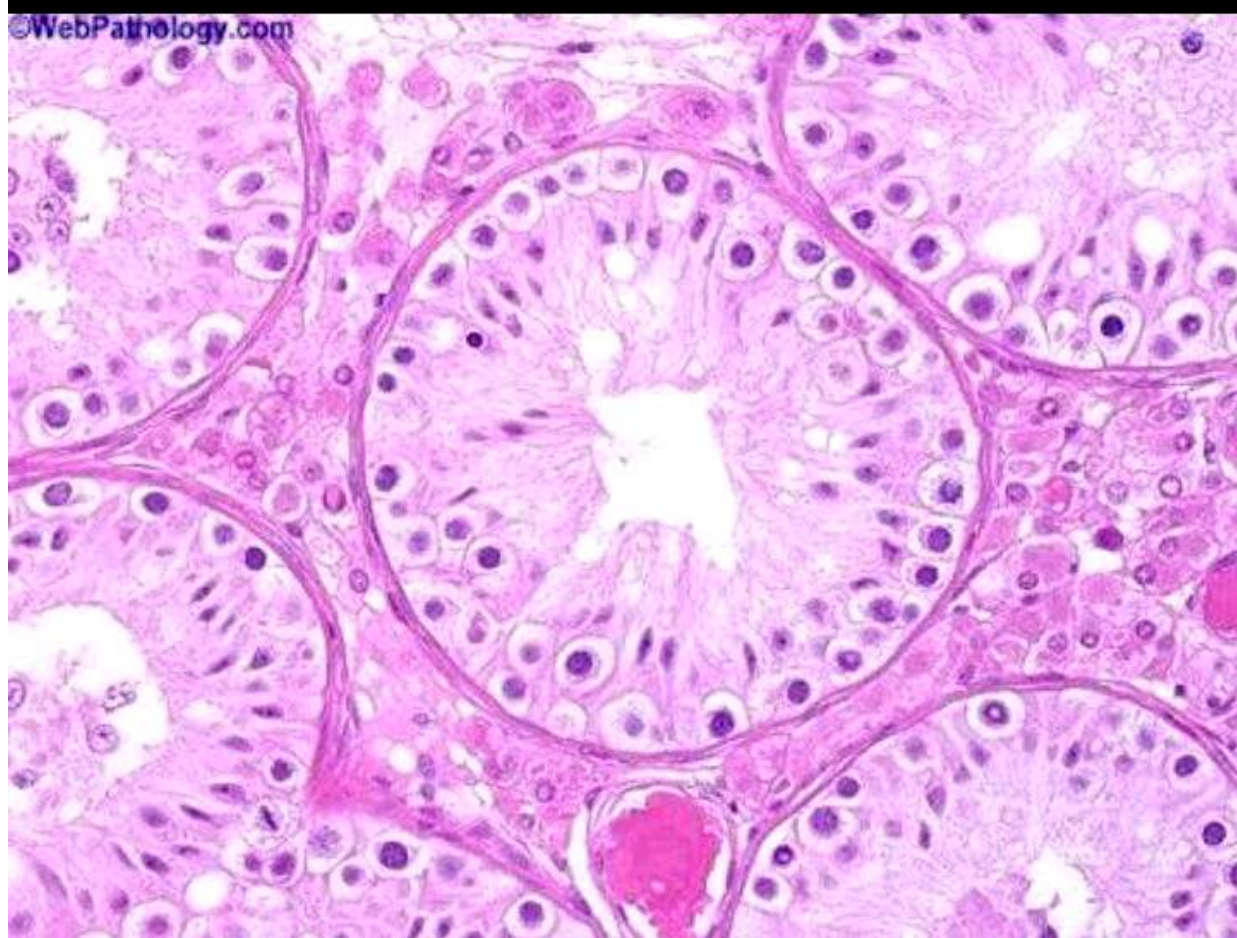

53%



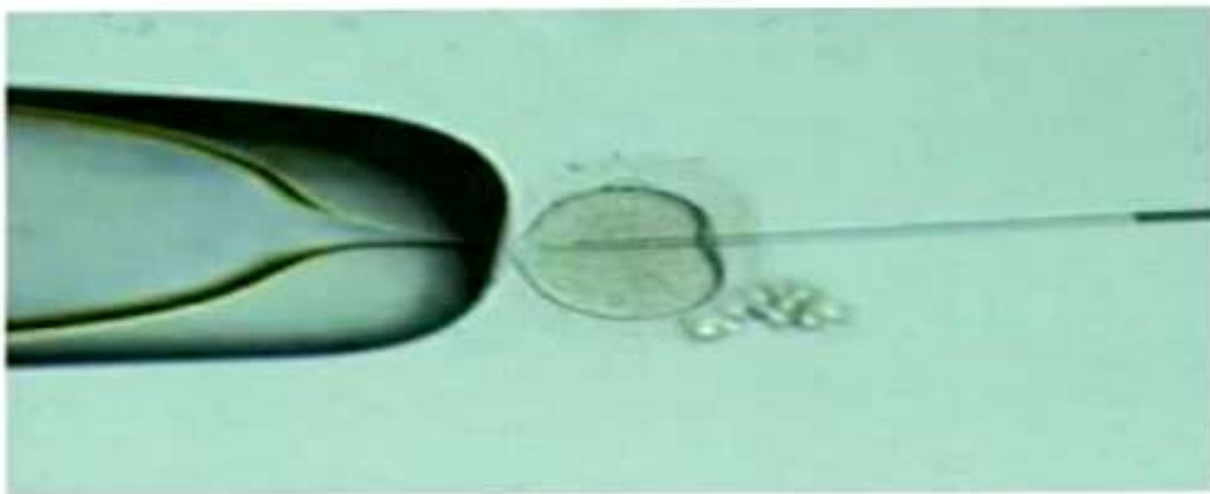

• WHAT IS THIS PROCESS NAME?

ICSI

Case 14

26

27



SCO syndrome




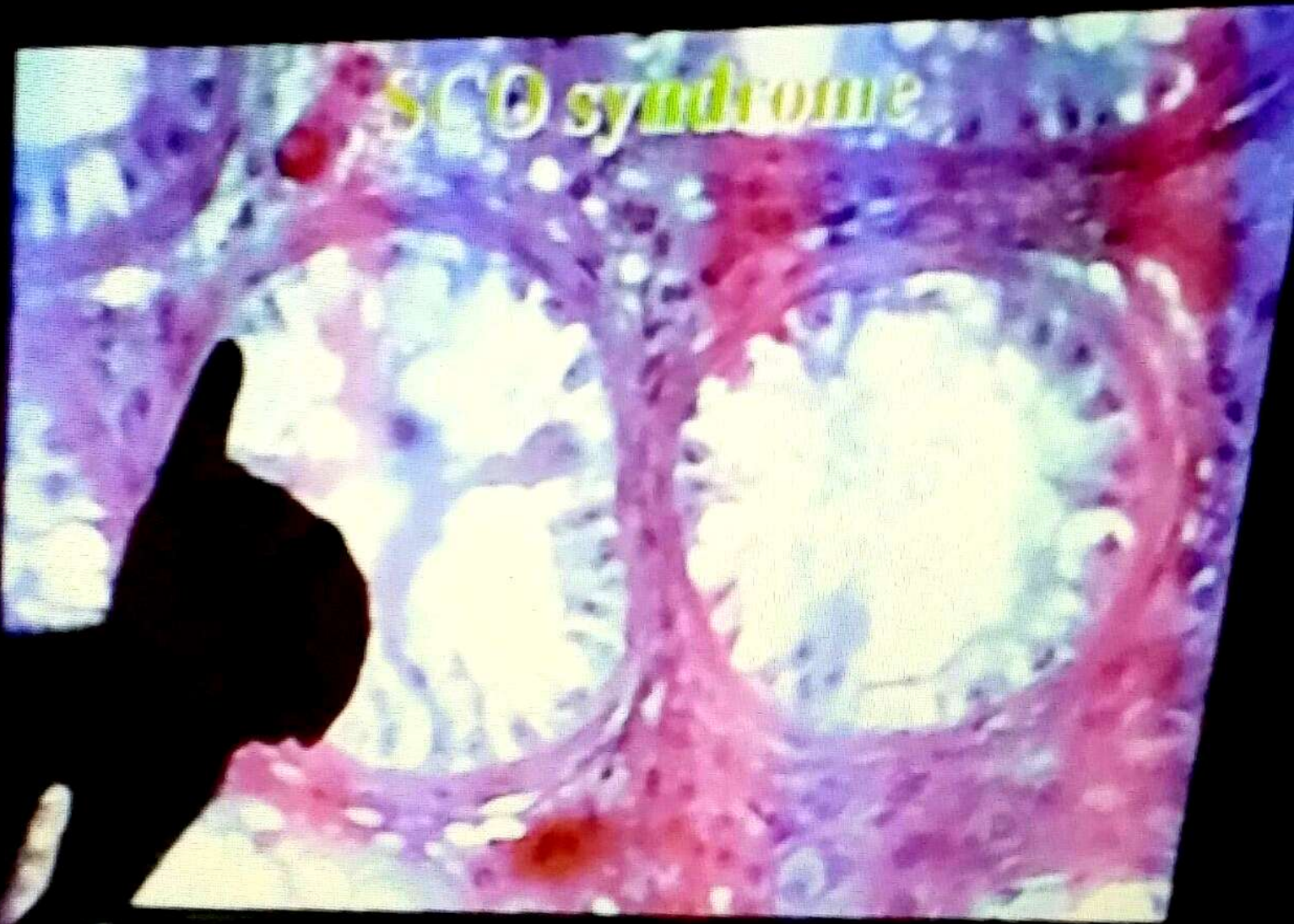

Hyalinosis



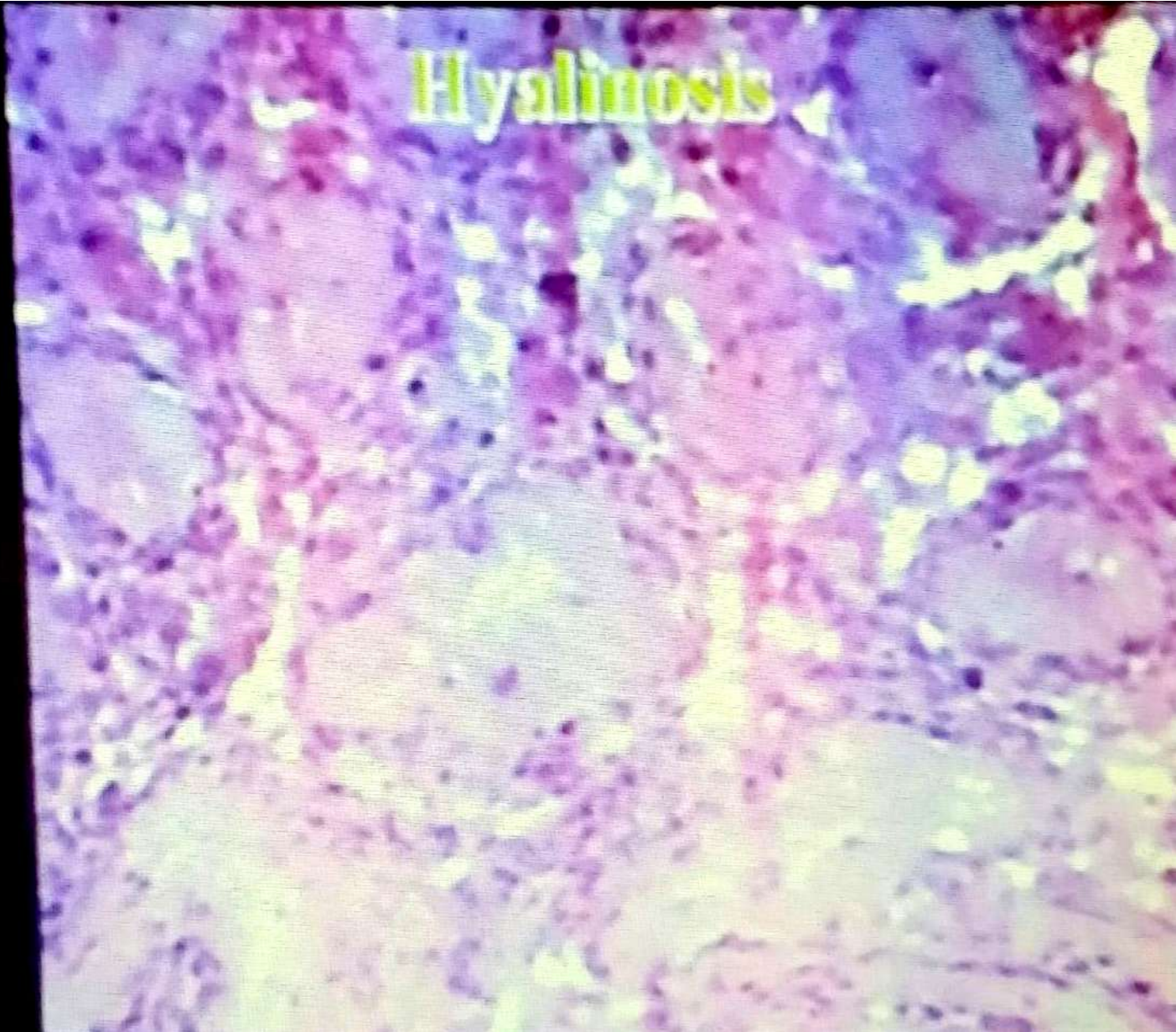

From: P. K. S. 11. 11. 11

Spermatogenic arrest



Sertoli cell only

Syndrome

What is the diagnosis?





Normal spermatogenesis



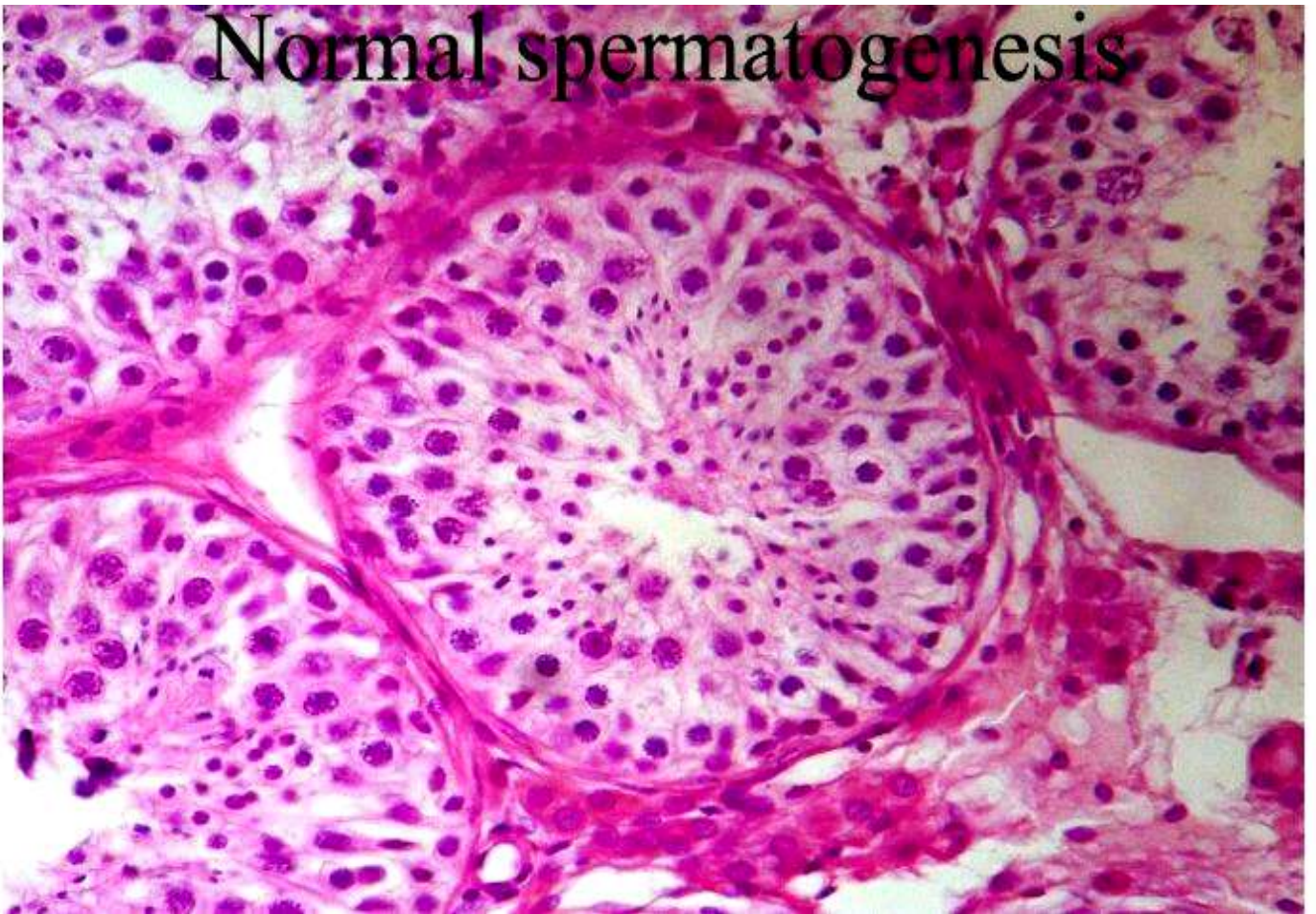

Normal spermatogenesis



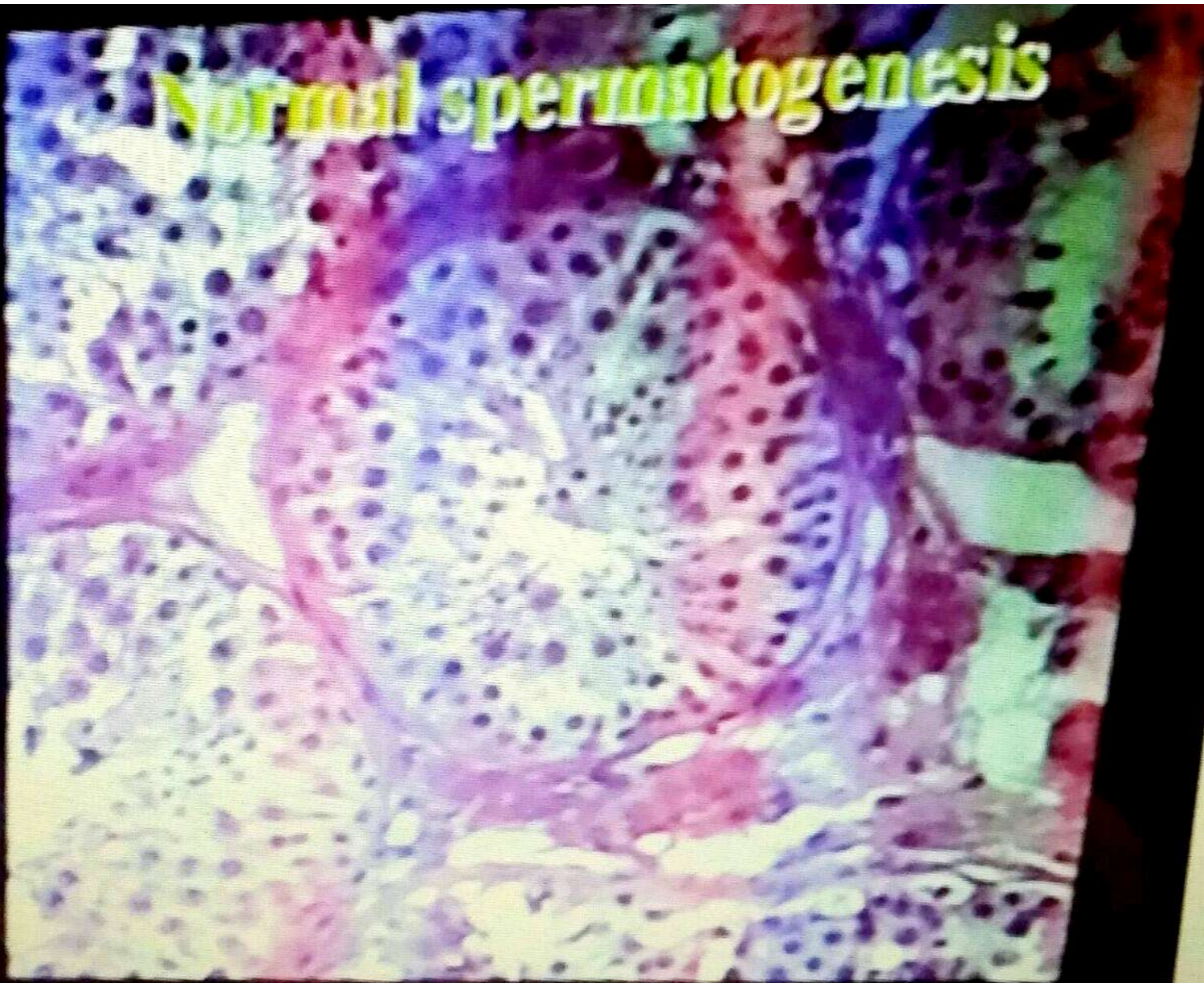

What is your conclusion (diagnosis)?



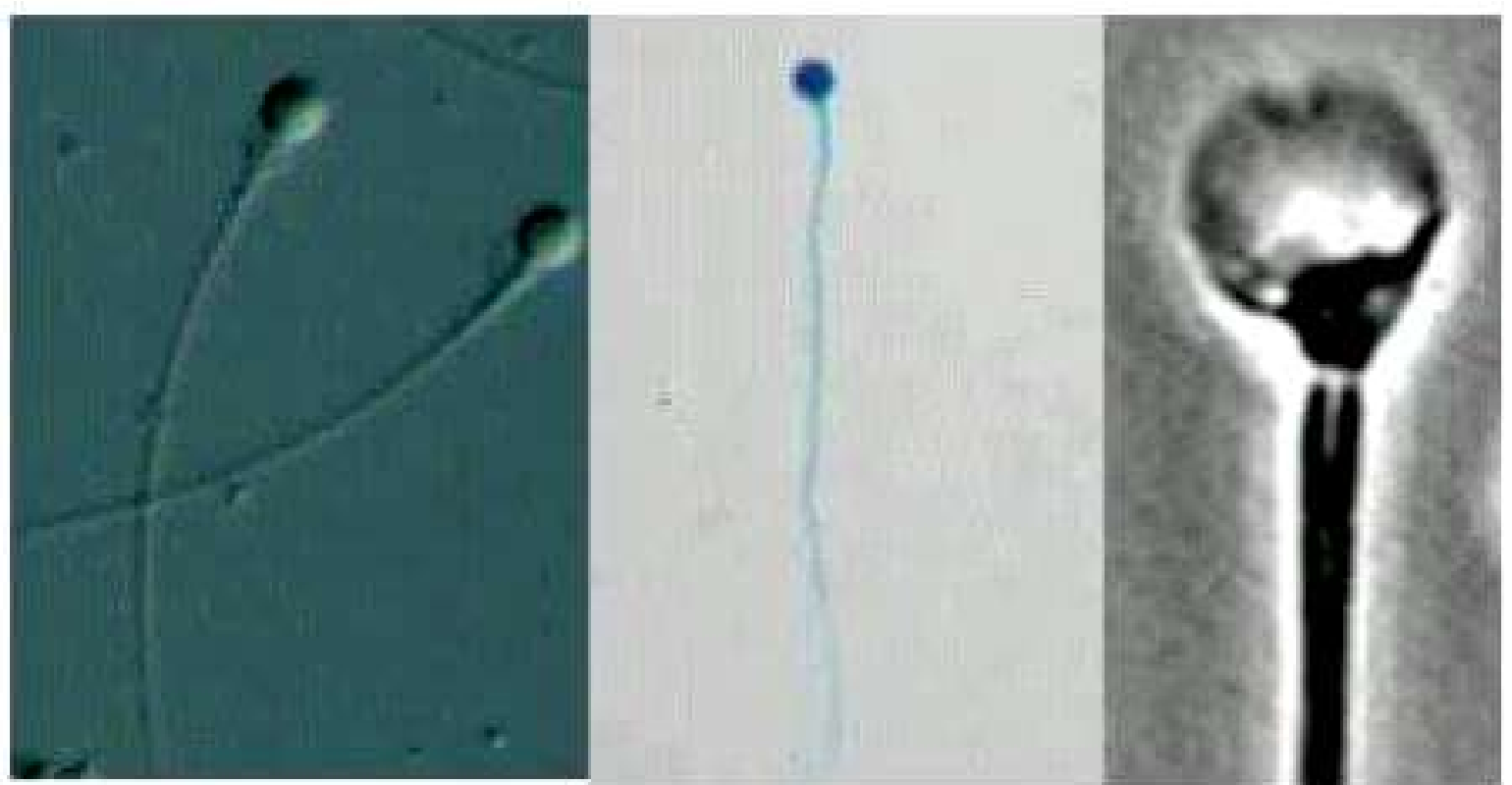

glopospermi
a





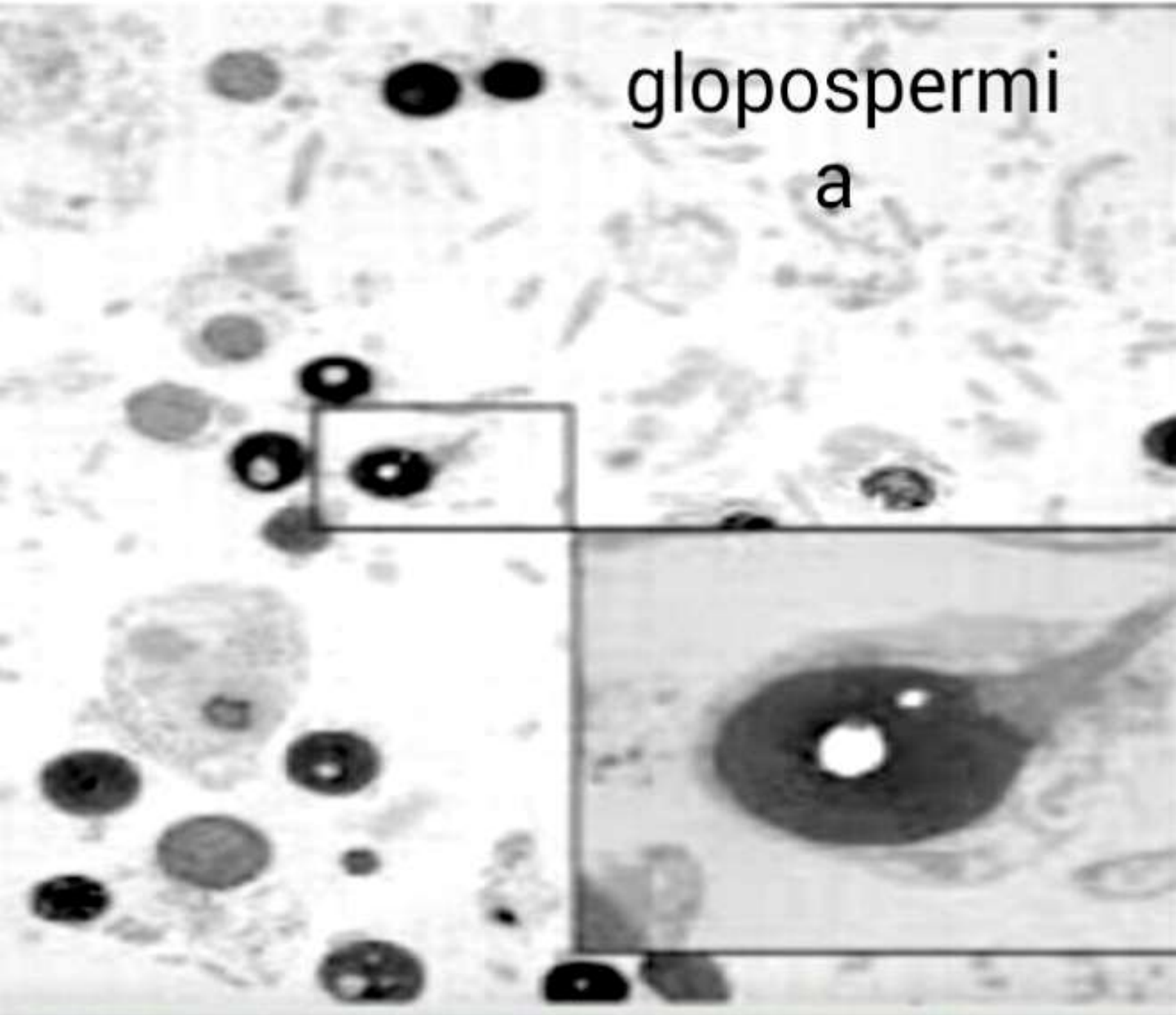

globozoospermia



ALL

IMAGES

VIDEOS

NEWS

MAPS



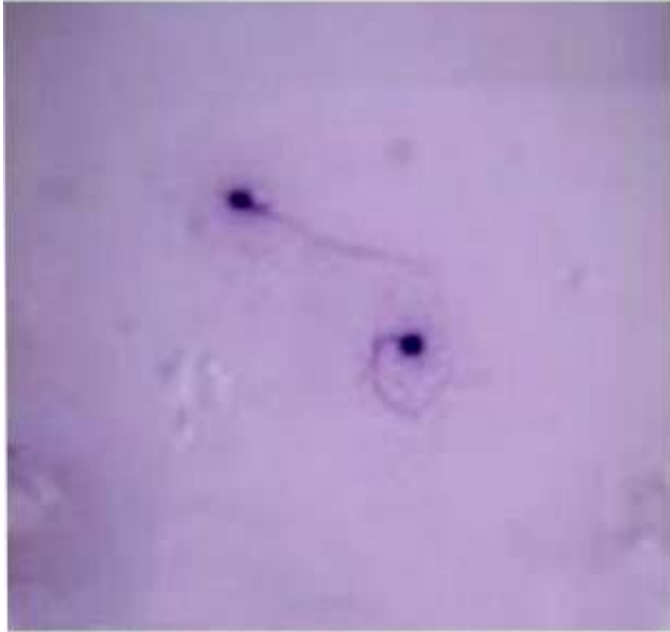

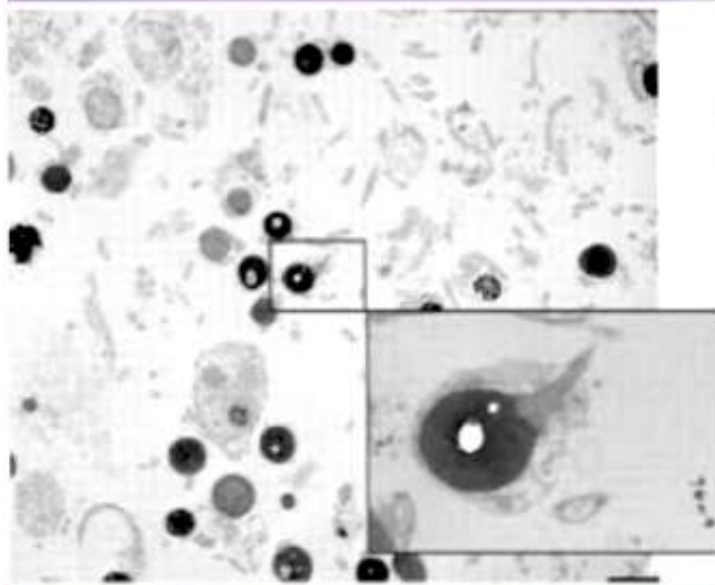

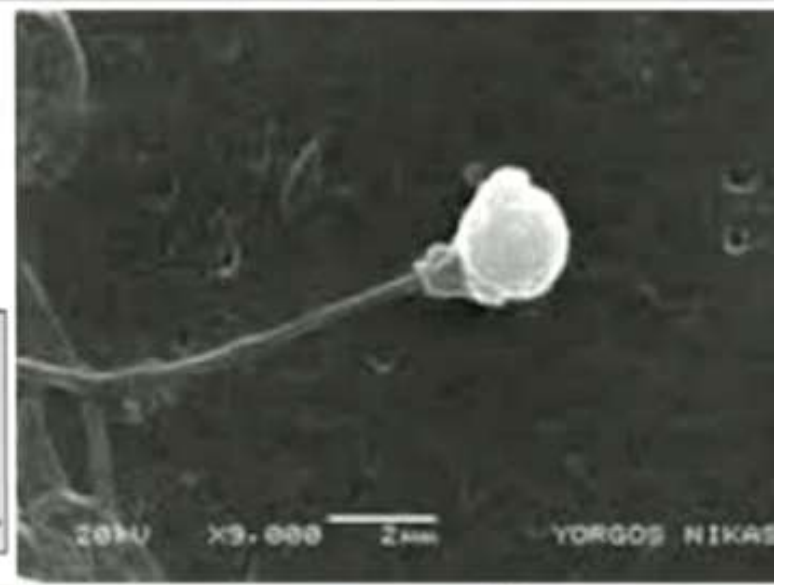

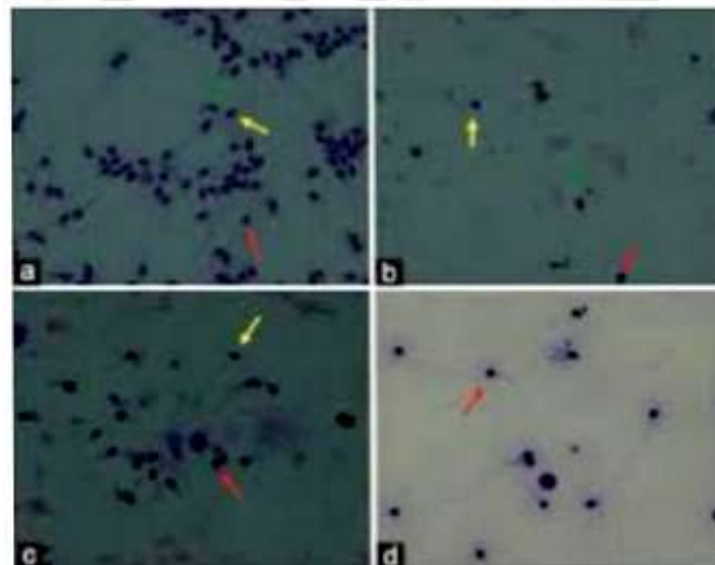

From: P. K. S. 11. 11. 11

Spermatogenic arrest







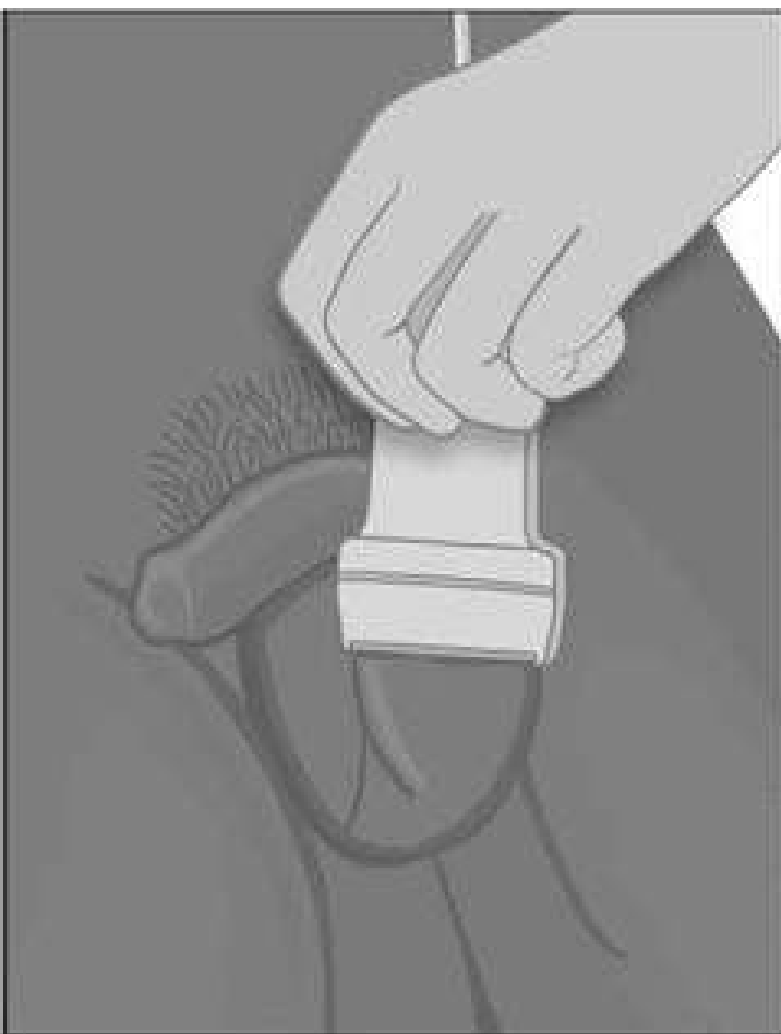

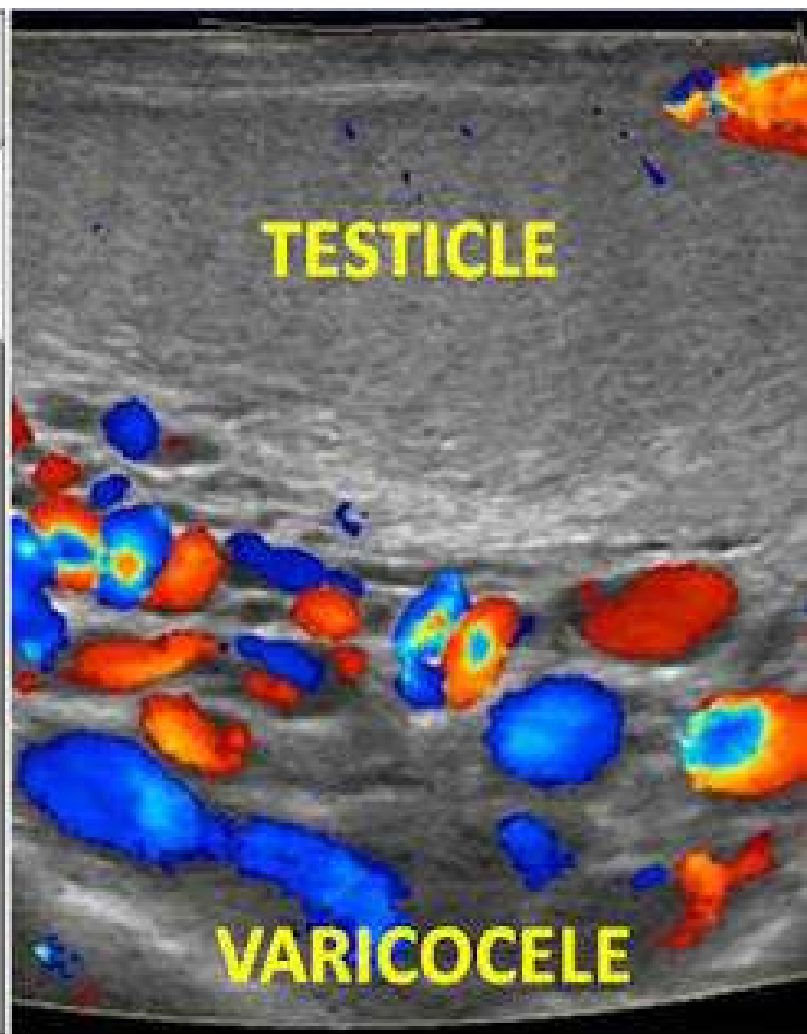

What is your diagnosis?



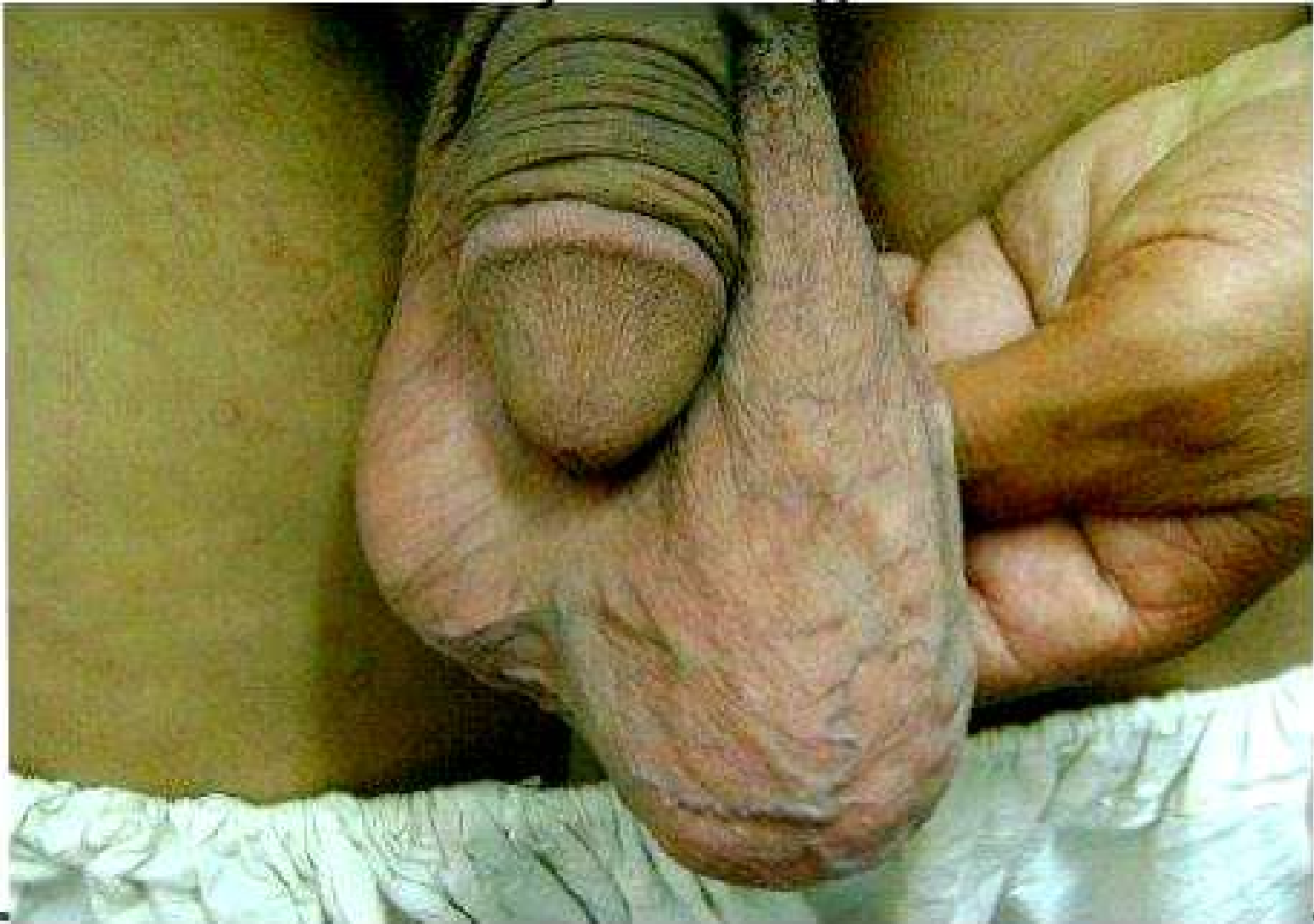

B

ED حضور

للمنظر
تقريرا
PAYER
ER

① Micro Penis

② Rigi Scan شكل ابشيز

③ Curves of Rigi Scan

• normal or psychogenic ED حضور

• abnormal = organic ED 99

④ PPD u بالتمثيل عشيرة سؤال us in andro

⑤ pharma Cavernosometry.
الحفرة البراءة بالتفصيل سيف

⑥ pyronies dis

⑦ MUSE → substance used سؤال الصورة

⑧ VCD → uses - Complicat

⑨ ICI → substance used Side eff skin open دواء سؤال Mention 2 typ of the used types من الدرج

⑩ penile prosthesis → indirect complicat



⑩ penile prosthesis
indicat - Types - Comp.
كل الدرس
ص 171



STDs ص 171

- ① gonococcal urethritis
- ② Trichomonas organism
- ③ scrotal swelling mostly
↓
Epididymorchitis.
- ④ Genital herpes
- ⑤ Treponema pallidum
- ⑥ Dark Field Microscopy.
- ⑦ genital chancre



Skinoren®
azelaic acid 20% cream

⑧ extragenital chancre
لسان - شفة